

**Malunited Forearm Fractures in Children** 

Kasper C. Roth

### Malunited Forearm Fractures in Children

**Kasper Cornelis Roth** 

### Research Funding: none.

### Financial Support for the publication of this thesis was provided by:

- Department of Orthopedics & Sports Medicine, Erasmus MC
- o Stichting Research Orthopedie Delft
- o Stichting FORCE (Foundation for Orthopedic Research Care & Education)
- Nederlandse Orthopaedische Vereniging (NOV)
- Nederlandse Vereniging voor Handchirurgie (NVvH)
- o Annafonds | Nederlands Orthopedisch Research en Educatie Fonds
- o Trauma Platform
- Materialise BV
- Pro-Motion Group
- o Manometric
- o VREST
- Oldelft Benelux
- o MediNI
- o ETB-BISLIFE
- o Tromp Medical BV
- Bauerfeind
- o Oudshoorn Chirurgische Techniek
- o Link en Lima
- o Bergman Media
- o Chipsoft
- ABN AMRO























Copyright: ©Kasper Roth, 2023. All rights reserved

**ISBN:** 978-94-6473-166-8

Printing: Ipskamp Printing, Enschede
Lenticular print: Bergman Media, Gorinchem

**Cover Design:** Rudy Roth, Stijn Hoekstra & Kasper Roth

### Malunited Forearm Fractures in Children

Malunions na onderarm breuken bij kinderen

### Proefschrift

ter verkrijging van de graad van doctor aan de Erasmus Universiteit Rotterdam op gezag van de rector magnificus

Prof. dr. A.L. Bredenoord

en volgens besluit van het College voor Promoties. De openbare verdediging zal plaatsvinden op

donderdag 7 september 2023

om 13:00 uur

door

Kasper Roth geboren te Eindhoven

**Erasmus University Rotterdam** 

Ezafus,

**Promotoren:** prof. dr. D. Eygendaal

prof. dr. F. Stockmans

Overige leden: prof. dr. M.H.J. Verhofstad

prof. dr. E.H.G. Oei

prof. dr. I.B. Schipper

**Copromotor:** dr. J.W. Colaris

### **TABLE OF CONTENTS**

Chapter 1	General introduction and goal of the thesis	7
DART I: Diet	al metaphyseal forearm fractures in children	
Chapter 2	Think twice before re-manipulating distal metaphyseal forearm fractures in children	21
Chapter 3	Do we need to stabilize all reduced metaphyseal both-bone forearm fractures in children with K-wires?	41
PART II: Dia	physeal forearm fractures in children	
Chapter 4	Long-term follow-up shows that early conversion to a below-elbow cast for reduced diaphyseal both-bone forearm fractures in children is safe	61
Chapter 5	Both-bone forearm fractures in children: the outcomes of a prospective cohort of 316 patients with a mean follow-up of 7 years	81
PART III: Ma	llunited forearm fractures in children	
Chapter 6	Factors determining outcome of corrective osteotomy for malunited pediatric forearm fractures: a systematic review and meta-analysis	99
Chapter 7	Outcomes of 3D corrective osteotomies for pediatric malunited diaphyseal both-bone forearm fractures	119
Chapter 8	Accuracy of 3D corrective osteotomy for pediatric malunited both-bone forearm fractures	139
PART IV: Ge	neral discussion and summary	
Chapter 9	General discussion	159
Chapter 10	Summary	179
Chapter 11	Nederlandse Samenvatting / Dutch Summary	189
Chapter 12	PhD portfolio / Curriculum Vitae	199
Chapter 13	Dankwoord / Acknowledgements	205

General introduction and goal of the thesis

### Introduction

Before the age of 16, about one-third of children will sustain a fracture  $^1$ . Fractures of the distal metaphyseal forearm account for 33% of pediatric fractures, whereas diaphyseal both-bone forearm fractures account for 5.4%  $^1$ . A distal metaphyseal fracture is located in the distal fifth of the forearm, whereas the diaphysis is defined as the segment of the bone between 20% and 80% of its entire length  $^2$ . In children aged 10-14 years, every year, 1.3% of boys and 0.9% of girls sustain a distal metaphyseal forearm fracture in the Netherlands  $^3$ . The incidence of diaphyseal forearm fractures in children is increasing, often due to high-energy traumas such as trampoline injuries  $^4$ .

A malunion occurs when a fracture heals in a non-anatomical position. The healing of a fracture in a growing child is very different from the adult skeleton. The growing skeleton of children has a remodeling capacity and will correct angular deformity in time. Therefore, a distal forearm fracture with some degree of displacement or angulation can be safely accepted in the expectance that remodeling will occur.

Two well-known biological laws contribute to the remodeling process in pediatric fractures: The 'Hueter-Volkmann Law" contributes to 75% of remodeling and states that epiphyseal growth is decelerated by increased mechanical compression of the growth plate and is accelerated by reduced loading of the growth plate. Wolff's law contributes to the remaining 25% of remodeling and states that new bone is formed where it is mechanically necessary and reabsorbed where it is unnecessary <sup>5</sup>.

The remodeling capacity depends on various factors:

- The proximity of fracture to the physis; the nearer the fracture to the physis, the greater the potential for spontaneous correction <sup>6</sup>.
- The activeness of the physis: the distal radial physis provides 75% of radial growth, while the proximal radial physis provides 25% of radial growth <sup>7</sup>.
- Age at trauma: The younger the child, the more angulation one can accept 8.
- Sex of the patient: The mean age for closure of the physis differs between boys and girls: 14.5 and 12.9 years, respectively <sup>9</sup>. Hence, boys have greater remaining growth potential than girls of the same age.
- The severity of angular deformity: Greater angulated fractures tend to remodel faster, and the remodeling speed decreases as remodeling progresses. Distal radius fractures in children with angulations ≥15° remodel with a mean remodeling speed of 2.5° per month <sup>10</sup>.
- Plane of angular deformity: dorso-volar angulation remodels better than radio-ulnar angulation because deformity in the sagittal plane occurs in the main plane of movement of the wrist <sup>11</sup>. Rotational deformity does not resolve spontaneously at all.

Due to this remarkable fracture remodeling potential seen in children, the assessment of the long-term follow-up after displaced forearm fractures in children is essential to determine the optimal treatment strategy for pediatric forearm fractures.

Although orthopedic surgeons worldwide encounter pediatric forearm fractures very frequently, we still do not know the best treatment strategy. This thesis aims to provide a backbone when opting for the best treatment strategy when you find yourself in another classic, ever-returning treatment dilemma regarding a child with a displaced or malunited forearm fracture.

### PART I: Distal metaphyseal forearm fractures in children

# Chapter 2: Think twice before re-manipulating distal metaphyseal forearm fractures in children

In 1962 Gandhi et al. stated that "Angular deformity of the distal third of the forearm usually corrects fully with the growth of the bone within five years, provided the physis does not fuse in the meanwhile" <sup>6</sup>. However, despite the remarkable potential for remodeling seen in pediatric distal forearm fractures, surgeons still naturally tend to try to make each fracture radiographically more anatomic <sup>12</sup>. Perhaps this trend has arisen to avoid anxious parents demanding an answer to the question "How long will this persist?" when there is a visible clinical or radiographic deformity.

Rockwood stated: "Modern parents have become very sophisticated and expect a perfect outcome for their child. They inspect the radiographs and expect the alignment to be perfect, pressuring the surgeon toward operative intervention to obtain a perfect alignment." <sup>13</sup>

Thus, closed reduction under anesthesia for moderately displaced or angulated forearm fractures is often performed unnecessarily. This leads to a prolonged time in the emergency department (ED) and cost increases. In contrast, acceptance of the angulation can potentially lead to the same result if sufficient years of growth remain <sup>12</sup>.

Furthermore, closed reduction is not always successful, and re-displacement is seen in 45% of distal metaphyseal forearm fractures in children during the first few weeks after reduction <sup>14</sup>.

Recently, the Dutch "Children's Fractures" Guideline was published, which recommends performing a closed reduction in children aged 0-5 years if angulation exceeds 25°, in children aged 5-10 years if angulation exceeds 15°, and in children older than 10 years if angulation exceeds 10-15° <sup>15</sup>. Also, fracture translation over 50% warrants a closed reduction. Despite these guidelines, the decision as to whether accept, manipulate or operate traumatic pediatric forearm fractures is often based on gut feeling and rarely on objective criteria <sup>16</sup>.

Therefore, we designed a retrospective study to determine whether re-manipulation of redisplaced fractures in children improves long-term outcome or if re-displacements can be accepted, deeming current treatment guidelines too strict.

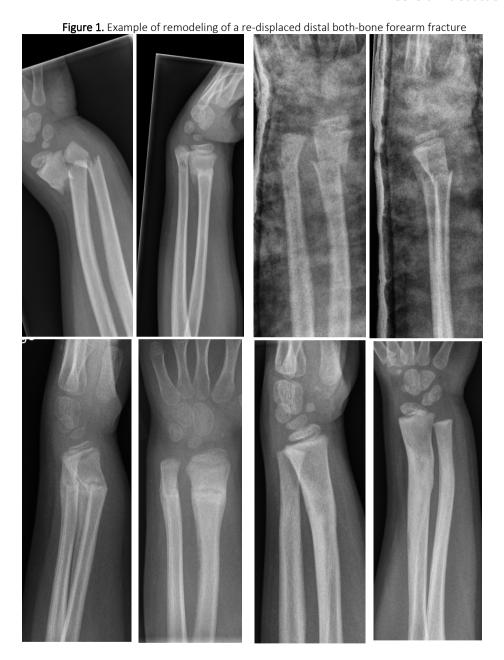

# Chapter 3: Do we need to stabilize all reduced metaphyseal both-bone forearm fractures in children with K-wires?

Fractures of both the radius and the ulna are often considered highly unstable, and therefore re-displacement is a recognized frequent complication. For example, in a series by Zamzam et al., both-bone forearm fractures were 23 times more likely to re-displace than isolated distal radius fractures <sup>17</sup>. Although these fractures are generally reduced and stabilized in a cast, additional K-wire fixation can be considered to prevent re-displacement.

In 2013, a randomized controlled trial (RCT) was published, which randomized children with a displaced metaphyseal, both-bone forearm fracture to closed reduction with or without additional K-wire fixation. Children treated without K-wire fixation had more redisplacements and greater limitation in forearm rotation at short-term follow-up than those treated with K-wire fixation <sup>18</sup>. Thus, K-wire fixation was recommended. Some authors even recommend the standard use of K-wires if a perfect anatomical reduction cannot be achieved <sup>19</sup>. A trend toward more operative management has been observed, despite no long-term outcomes studies showing superior results following operative treatment <sup>20</sup>. This zero-tolerance approach takes away the opportunity for spontaneous angulation correction, seen in pediatric fractures. The long-term follow-up of re-displaced fractures should be evaluated because it could change the treatment strategy. Hence, we analyzed the extended follow-up of an RCT with randomization between closed reduction with or without K-wire fixation to unravel if K-wire fixation is essential to prevent long-term sequelae or if nature is forgiving.

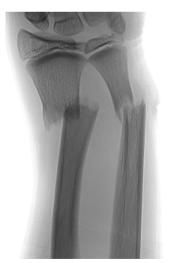

Figure 2. Example of K-wire fixation

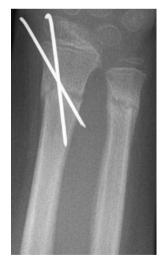

### PART II: Diaphyseal forearm fractures in children

# Chapter 4: Long-term follow-up shows that early conversion to a below-elbow cast for reduced diaphyseal both-bone forearm fractures in children is safe

Some believe that in diaphyseal forearm fractures in children, early conversion to belowelbow casting (BEC) carries an increased risk of fracture re-displacement resulting in malunion. In contrast, others state that prolonged elbow immobilization in an above-elbow cast (AEC) might lead to soft tissue contractures. Regarding distal forearm fractures in children, Monga et al. previously advised changing practice and avoiding the discomfort and morbidity of unnecessarily immobilizing the elbow <sup>21</sup>. In 2013, a randomized controlled trial (RCT) was performed, including 127 children who underwent closed reduction due to a displaced diaphyseal forearm fracture. They were randomized to six weeks of above-elbow casting (AEC) or early conversion to below-elbow casting (BEC) after three weeks <sup>22</sup>. This study revealed no significant differences in re-displacement rates nor forearm rotation at short-term follow-up.

To verify if early conversion to BEC is safe for midshaft both-bone forearm fractures, even at long-term follow-up, we analyzed the extended follow-up of this RCT with a minimum 5-year follow-up.

# Chapter 5: Both-bone forearm fractures in children: the outcomes of a prospective cohort of 316 patients with a mean follow-up of 7 years

Patient, fracture and treatment-related factors can be associated with long-term functional outcomes after both-bone forearm fracture in a child. Treatment can vary from cast immobilization alone to closed reduction with or without internal fixation by K-wiring or intramedullary pinning. During treatment, complications such as re-displacements, refractures, or re-operations can occur, which might deteriorate the clinical outcome. The clinical outcome after a both-bone forearm fracture is mainly influenced by pro-supination (forearm rotation) capability. The loss of pro-supination is correlated with the maximum angulation of the radius seen at the final follow-up <sup>23</sup>.

Because the growing skeleton in children has remodeling capacity, assessing the long-term follow-up after both-bone forearm fractures in children is essential to determine the optimal treatment strategy. Reports on the long-term clinical and radiological outcomes after pediatric forearm fractures are rare. <sup>24</sup>. Therefore, we studied the long-term outcomes after pediatric both-bone forearm fractures to answer the following questions:

- 1) Which factors are associated with a persisting pro-supination limitation after pediatric both-bone forearm fractures?
- 2) Do accepted re-displacements of pediatric both-bone forearm fractures lead to inferior long-term outcomes?

### PART III: Malunited forearm fractures in children

# Chapter 6: Factors determining outcome of corrective osteotomy for malunited pediatric forearm fractures: a systematic review and meta-analysis

Re-displacement occurs in 34% of both-bone forearm fractures treated after closed reduction in a cast without additional fixation <sup>25</sup>. Such a re-displacement might result in a malunion with functional impairment. In 1962 Hughston quoted, "In midshaft forearm fractures, growth will not correct angular deformity as it does in distal fractures" <sup>26</sup>. Malunions in older children have less potential for remodeling, which can lead to disappointing clinical outcomes, especially a restriction in forearm rotation. A corrective osteotomy, a surgical intervention to restore normal bone alignment, may be considered for these patients. However, few articles have been published on the outcome after corrective osteotomy for malunited forearm fractures in children.

Therefore, we performed a meta-analysis of individual participant data (IPD) to provide the best available evidence on factors associated with a superior functional outcome after corrective osteotomy for malunited forearm fractures in children.

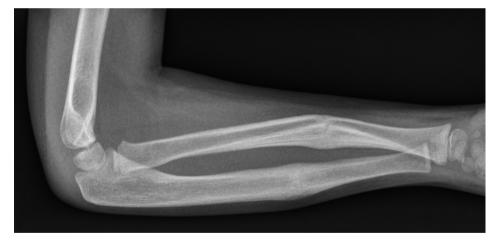

Figure 3. Example of a malunited forearm fracture

# Chapter 7: Outcomes of 3D corrective osteotomies for pediatric malunited diaphyseal both-bone forearm fractures

A corrective osteotomy is often challenging due to angular deformities of the radius and the ulna involving all three dimensions <sup>27</sup>. Three-dimensional (3D) planning of the osteotomy and 3D printing of patient-specific instruments (PSIs) can potentially simplify the surgical procedure <sup>28</sup>. A 3D corrective osteotomy using PSIs is performed according to the following steps: A CT-based 3D model of the malunited forearm bones is superimposed on a mirrored version of the unaffected contralateral forearm bones; the location and degree of deformity are determined, and virtual cutting planes to perform the osteotomy are selected to match the contralateral side best; patient-specific drilling and cutting guides are designed, 3D-printed, sterilized and used during surgery.

Few studies examined the outcomes after 3D corrective osteotomy for pediatric diaphyseal forearm malunion. They were all heterogeneous, including both post-traumatic and congenital deformities or varying indications for surgery, such as distal radio-ulnar joint (DRUJ) instability.

We hypothesized that 3D corrective osteotomy could be essential in a patient who sustained a diaphyseal both-bone forearm fracture during childhood, leading to a symptomatic malunion with functional impairment in pro-supination. Therefore, we designed a prospective study on the outcomes after 3D corrective osteotomy for malunited pediatric diaphyseal both-bone forearm fracture. These inclusion criteria were chosen:

- (1) Malunions after fractures sustained during childhood because of re-displacements during conservative management of forearm fractures in children.
- (2) Diaphyseal forearm malunion because malunions located in the middle third cause more impairment in forearm rotation than the distal third and possess less remodeling capacity <sup>29</sup>.
- (3) Both-bone forearm malunion because complex 3D deformities of both forearm bones are more difficult to correct than radius deformity only.
- (4) Limitation in pro-supination as an indication for surgery to ensure the comparability of the clinical outcomes after 3D corrective osteotomy.

To investigate if this innovative technology will improve clinical results, we determined what gain in forearm rotation can be achieved after 3D corrective osteotomy. Furthermore, we assessed which factors are associated with a superior outcome.

# Chapter 8: Accuracy of 3D corrective osteotomy for pediatric malunited both-bone forearm fractures

In 2014 Jayakumar and Jupiter discussed the essential aspects regarding the reconstruction of malunited diaphyseal forearm fractures <sup>30</sup>. They stated that the entire forearm should be conceptualized as a single bicondylar articulation: the radio-ulnar joint. This means that a malunited fracture of the forearm should be considered intra-articular. Optimal treatment of a malunited (intra-articular) forearm fracture is aligned with the Arbeitsgemeinschaft für Osteosynthesefragen (AO) principles: restoration of bony anatomy, stable fracture fixation and preservation of blood supply with early mobilization. Angular deformities of the radius and ulna lead to bony impingement or tightness of the interosseous membrane. This can cause restriction in rotation of the radio-ulnar joint <sup>30</sup>. Likewise, axial rotational deformities lead to abnormalities in the proximal or distal radio-ulnar articulation, also causing restriction of forearm rotation. Forearm malunion is usually a combination of angular and rotational deformity. Due to the complex multiplanar deformity, a 3D corrective osteotomy can potentially help the surgeon to achieve a more accurate correction, which may result in a greater functional gain.

In 2015 Walenkamp et al. stated that for malunited distal radius fractures, numerous studies have shown that the accuracy of the anatomical reconstruction is essential to achieve an optimal outcome <sup>31</sup>. Several other authors have stated that anatomical correction of diaphyseal forearm malunions is highly desirable to achieve a good outcome <sup>28,30</sup>. However, for pediatric malunited forearm fractures, very few studies have examined the effectiveness of 3D corrective osteotomy using PSIs concerning the accuracy of the correction and its' relation to the gain in forearm rotation. None of these studies focused solely on diaphyseal both-bone forearm malunions after fractures sustained during childhood.

Therefore, we analyzed the radiographic accuracy of the achieved corrections in our series of 3D corrective osteotomies. Our primary outcome measures were the residual maximum deformity angle (MDA) and malrotation of the radius and ulna after 3D corrective osteotomy. A post-operative MDA > 5° or residual malrotation > 15° was defined as a non-anatomic correction. Our secondary outcome measure was the functional gain in prosupination. Our main research questions were:

- 1) How often is an anatomic correction achieved by 3D corrective osteotomy for a pediatric malunited diaphyseal forearm fracture?
- 2) Does an anatomic correction provide a greater gain in pro-supination than a non-anatomic correction?

### REFERENCES

- Rennie L, Court-Brown CM, Mok JY, Beattie TF. The epidemiology of fractures in children. Injury. 2007;38(8):913-922.
- Nagy L, Jankauskas L, Dumont CE. Correction of forearm malunion guided by the preoperative complaint. Clin Orthop Relat Res. 2008, 466: 1419-28.
- 3. de Putter CE, van Beeck EF, Looman CW, Toet H, Hovius SE, Selles RW. Trends in wrist fractures in children and adolescents, 1997-2009. J Hand Surg Am. 2011 Nov;36(11):1810-5 e2.
- 4. Sinikumpu JJ, Lautamo A, Pokka T, Serlo W. The increasing incidence of paediatric diaphyseal both-bone forearm fractures and their internal fixation during the last decade. Injury. 2012;43(3):362-366.
- Gascó J, de Pablos J. Bone remodeling in malunited fractures in children. Is it reliable?. J Pediatr Orthop B. 1997;6(2):126-132.
- Gandhi RK, Wilson P, Brown JJM. Spontaneous correction of deformity following fractures of the forearm in children. Br J Surg. 1962;50:5-10.
- Flynn JM, Skaggs DL, Waters PM. Rockwood and Wilkins' fractures in children: Lippincott Williams & Wilkins;
   2014.
- Daruwalla JS. A study of radioulnar movements following fractures of the forearm in children. Clin Orthop Relat Res. 1979;(139):114-120.
- 9. Ogden JA. Skeletal injury in the child,. 3rd ed. New York: Springer; 2000.
- Jeroense KTV, America T, Witbreuk MMEH, Van DS. Malunion of distal radius fractures in children: Remodeling speed in 33 children with angular malunions of â%¥ 15 degrees. Acta Orthop. 2015;86:233-7.
- 11. Blount WP. Fractures of the forearm in children. Pediatr Clin North Am. 1955;1097-1119.
- 12. Do TT, Strub WM, Foad SL, Mehlman CT, Crawford AH. Reduction versus remodeling in pediatric distal forearm fractures: A preliminary cost analysis. J Pediatr Orthop Part B. 2003;12:109-15.
- 13. Beaty JH, Rockwood CA, Kasser JR. Rockwood and Wilkins' Fractures in Children: Wolters Kluwer/Lippincott, Williams & Wilkins; 2010.
- 14. Sengab A, Krijnen P, Schipper IB. Displaced distal radius fractures in children, cast alone vs additional K-wire fixation: a meta-analysis. Eur J Trauma Emerg Surg. 2019;45(6):1003-1011.
- 15. FMS Richtlijn "Fracturen bij kinderen". 2019.
- 16. Ploegmakers JJW, Verheyen CCPM. Acceptance of angulation in the non-operative treatment of paediatric forearm fractures. J Pediatr Orthop Part B. 2006;15:428-32.
- 17. Zamzam MM, Khoshhal KI. Displaced fracture of the distal radius in children: factors responsible for redisplacement after closed reduction. J Bone Joint Surg Br. 2005;87(6):841-843.
- 18. Colaris JW, Allema JH, Biter LU, de Vries MR, van dV, Bloem RM, et al. Re-displacement of stable distal both-bone forearm fractures in children: a randomised controlled multicentre trial. Injury. 2013;44:498-503.
- 19. Jordan RW, Westacott DJ. Displaced paediatric distal radius fractures When should we use percutaneous wires? Injury. 2012;43:908-11.
- 20. Eismann EA, Little KJ, Kunkel ST, Cornwall R. Clinical research fails to support more aggressive management of pediatric upper extremity fractures. J Bone Joint Surg Am. 2013;95(15):1345-1350.

- 21. Monga P, Raghupathy A, Courtman NH. Factors affecting remanipulation in paediatric forearm fractures. J Pediatr Orthop B. 2010 Mar;19(2):181-7.
- 22. Colaris JW, Allema JH, Biter LU, Reijman M, Ven CPVD, Vries MRD, et al. Conversion to below-elbow cast after 3 weeks is safe for diaphyseal both-bone forearm fractures in children. Acta Orthop. 2013;84:489-94.
- 23. Zionts LE, Zalavras CG, Gerhardt MB. Closed treatment of displaced diaphyseal both-bone forearm fractures in older children and adolescents. J Pediatr Orthop. 2005;25:507-12.
- 24. Zimmermann R, Gschwentner M, Kralinger F, Arora R, Gabl M, Pechlaner S. Long-term results following pediatric distal forearm fractures. Arch Orthop Trauma Surg. 2004;124:179-86.
- 25. Colaris JW, Allema JH, Biter LU, et al. Conversion to below-elbow cast after 3 weeks is safe for diaphyseal both-bone forearm fractures in children. Acta Orthop. 2013;84(5):489-494.
- 26. Hughston, J.C. (1962). Fractures of the Forearm in Children. Journal of Bone and Joint Surgery, American Volume, 44, 1678-1693.
- Bauer AS, Storelli DAR, Sibbel SE, McCarroll HR, Lattanza LL. Preoperative computer simulation and patientspecific guides are safe and effective to correct forearm deformity in children. J Pediatr Orthop. 2017;37:504-10.
- 28. Bauer DE, Zimmermann S, Aichmair A, et al. Conventional Versus Computer-Assisted Corrective Osteotomy of the Forearm: a Retrospective Analysis of 56 Consecutive Cases. J Hand Surg Am. 2017;42(6):447-455.
- 29. Tarr RR, Garfinkel AI, Sarmiento A. The effects of angular and rotational deformities of both bones of the forearm. An in vitro study. J Bone Joint Surg Am. 1984;66(1):65-70.
- 30. Jayakumar P, Jupiter JB. Reconstruction of malunited diaphyseal fractures of the forearm. Hand (N Y). 2014;9(3):265-273.
- 31. Walenkamp MM, de Muinck Keizer RJ, Dobbe JG, et al. Computer-assisted 3D planned corrective osteotomies in eight malunited radius fractures. Strategies Trauma Limb Reconstr. 2015;10(2):109-116.

General introduction

### PART I:

Distal metaphyseal forearm fractures in children

# Think twice before re-manipulating distal metaphyseal forearm fractures in children

Arch Orthop Trauma Surg. 2014 Dec;134(12):1699-707

Kasper Roth, Katharina Denk, Joost Colaris, Ruurd Jaarsma

### **ABSTRACT**

### Background:

Treatment of displaced pediatric distal forearm fractures is not always successful. Reoccurrence of angular deformity is a frequent complication. No consensus exists when to perform secondary manipulations. The purpose of this study was to analyze the long-term outcome of re-angulated pediatric forearm fractures to determine if re-manipulations can be avoided.

### Methods:

Children who underwent closed reduction for distal forearm fractures and presented with re-angulation at follow-up were included in this retrospective cohort study. We compared those that were re-manipulated to those managed conservatively. Re-angulation was defined as ≥15° of angulation on either the AP or lateral view. Children were reviewed after 1-8 years post injury. Outcome measures were residual angulation on radiographs, active range of motion, grip strength, Visual Analogue Scales (satisfaction, cosmetics, pain), and the ABILHANDS-kids questionnaire.

#### Results:

Sixty-six children (mean age of 9.6 years) were included. Twenty-four fractures were remanipulated and forty-two fractures had been left to heal in angulated position. At time of re-angulation, children <12 years in the conservative group had similar angulations to those re-manipulated. Children ≥12 years in the re-manipulation group had significantly greater angulations than children in the conservative group. At final follow-up, after a mean of 4.0 years, near anatomical alignment was seen on radiographs in all patients. Functional outcome was predominantly excellent. There was no significant difference in functional, subjective or radiological outcomes between treatment groups.

### Conclusion:

Re-manipulation of distal forearm fractures in children <12 years did not improve outcomes, deeming re-manipulations unnecessary. Children  $\geq$ 12 years in the conservative group achieved satisfactory outcomes despite re-angulations exceeding current guidelines. Based on observed remodeling, we now accept up to 30° angulation in children <9 years; 25° angulation in children aged 9 -<12; and 20° angulation in children  $\geq$ 12 years, when reangulation occurs. We conclude that clinicians should be more reluctant to perform remanipulations.

### INTRODUCTION

Distal forearm fractures are the most common injuries seen in pediatric traumatology, accounting for 40% of all fractures in children  $^1$ . Severely angulated forearm fractures are generally reduced under general anesthesia or sedation and stabilized in a cast. Reduction is not always successful and re-displacement during the first few weeks after reduction is a frequent complication  $^2$ . Rates of re-displacement have been reported to be between 7 and 91%  $^3$ . A previous study revealed a re-displacement rate of 21.3% at our institute  $^4$ . In case of re-displacement, especially re-angulation, the clinician is often confronted with a treatment dilemma: whether to perform a re-manipulation or to accept re-displacement and trust on correction by growth  $^{31}$ . This study focuses on the angular deformity of re-displacements and excludes the cases with solely a transitional or rotational aspect.

Earlier, Wilkins and O'Brien had suggested that dorsal angular deformities up to 30-35° will remodel adequately in children still having at least 5 growing years left  $^5$ . More recently, it has been suggested that in children below 9 years, up to 20° of dorsal angulation or 15° of radial angulation will yield a good result. With increasing age, the degree of tolerable angulation decreases, recommending to accept up to 10-15° in children aged 9-13 years° and up to 5-10° in children aged 13-15 $^6$ . Controversy exists about the degree of angulation tolerable  $^7$ .

A recent trend toward increasingly more operative management has been observed, despite the fact that, to our knowledge, there have been no long term outcomes studies showing superior results following operative treatment <sup>8-11</sup>. Some authors even recommend the routine use of K-wires in cases where anatomical reduction cannot be achieved <sup>12-15</sup>. This zero-tolerance approach does not give the well-known spontaneous correction of angulation seen after fractures of long bones in children an opportunity <sup>16; 17</sup>.

The long-term outcome of a re-displaced fracture has not yet been clarified <sup>18</sup>. Little attention has been paid to the outcome after re-manipulations <sup>19</sup>. Reports on clinical and radiological long-term results are altogether rare <sup>20</sup>. Due to the lack of consensus about and data on acceptable degrees of angulation, we developed a study with long-term follow-up. The purpose was to find whether re-manipulation of re-angulated fractures in children leads to an improved long-term outcome. We hypothesized that re-manipulations are often unnecessary.

### MATERIALS AND METHODS

This retrospective cohort study was performed at a level 1 trauma institute. Ethics approval was obtained from the local medical ethics committee. A medical records search was performed to identify all children admitted with a distal forearm fracture between January 2005 and June 2012. Included in the study were: children who were ≤15 years old at the time of injury, who sustained a fracture of the distal third of the radius (with or without associated ulna fracture) which required closed reduction and subsequently presented with re-angulation at the initial follow-up. Re-angulation was defined as the progression of fracture angulation to greater than 15° on the lateral or posterior-anterior (PA) radiograph. Excluded were: non-displaced fractures; fractures that maintained satisfactory alignment after primary closed reduction; fractures initially treated by internal fixation; intra-articular fractures (Salter Harris); fractures treated by open reduction and open fractures. All included children were managed with an above elbow cast according to the institute's clinical management protocol.

Eligible patients were invited to revisit the orthopedic outpatients' clinic for long-term functional and radiographic assessment. Patients unable to attend were interviewed via telephone for subjective outcome. Informed consent was obtained from children's parents/guardians. All children voluntarily agreed to take part.

Patients were divided into two groups. The re-manipulation group consisted of patients, who underwent secondary closed reduction after re-angulation had occurred. The conservative group consisted of patients where re-angulations were accepted with the expectation that spontaneous correction by remodeling would occur. These patients were managed by casting alone and did not undergo a secondary closed reduction.

We classified our participants' angulated fractures into three categories of fracture types: A. Incomplete fractures, B. Complete fractures with bone contact and C. Complete fractures with 100% displacement. Presence of an associated ulna fracture was noted. We also investigated when re-angulation occurred, when re-manipulation was performed and what the total duration of treatment was in both treatment groups. Total duration of treatment was defined as time of injury until removal of cast.

One observer (first author) analyzed radiographs by measuring the degree and direction of angulation at the site of the fracture, using standard techniques <sup>21</sup>. Fracture angulation was analyzed at the time of trauma, re-angulation, post re-manipulation and final follow-up. The decision whether or not to re-manipulate was made at the time re-angulation was noticed. A method described by Ries et al. was used to determine the true angular deformity, which combines the findings of the PA and lateral radiograph <sup>22; 23</sup>. The maximum degree of angulation may occur in a plane other than the PA or lateral and the degree of true angulation can therefore be underestimated. True angulation was calculated with the formula given by Bär et al. <sup>23</sup>. Therefore, instead of presenting re-angulation as two findings (angular deformities on PA and lateral), radiographic results are presented as only one calculated finding. True angulation is demonstrated in Figure 1.

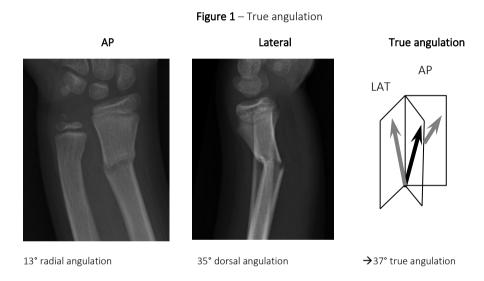

As remodeling potential decreases with increasing age  $^{24;25}$ , radiographic results on angular deformity are subdivided into the following age categories: children <9 years old, children aged 9- <12 years and children aged  $\geq$ 12 years.

To assess functional outcome, range of motion was measured using a goniometer and grip strength was measured using a JAMAR hydraulic hand dynamometer (Lafayette Instrument Company, Lafayette, IN, USA). To assess the subjective outcome, patient satisfaction regarding wrist function, cosmetic appearance and pain was documented using Visual Analogue Scales (VAS). The ABILHANDS-kids questionnaire was used to assess hand function in daily activities  $^{26;\ 27}$ . Overall outcome was graded according to the criteria of Price et al.  $^{8;\ 28}$ . A result was considered excellent if there were no complaints with strenuous physical activity and/or a loss of  $\le 10^\circ$  of forearm rotation. A result was considered good if there were only mild complaints with strenuous physical activity and/or a loss of 11-30° forearm rotation. Fair results consisted of mild subjective complaints during daily activities and/or a 31-90° loss of forearm rotation. All other results were considered poor.

Statistical methods: Results are presented as means (± standard deviation). Chi-square test was used for analysis of patient demographics. Student's t-tests for independent samples, with equal variances not assumed, were performed to analyze differences in outcomes between groups. Fishers' exact test was used to compare overall outcome. One way analysis of variance (ANOVA) was performed to study the effect of age, after subdividing patients into age categories: <9 years, 9 - <12 years and ≥12 years. Remodeling capacity (re-angulation minus final residual angulation) was compared between age categories. Also, the effect of an associated ulna fracture was investigated.

Fracture angulation was re-measured in twenty cases by an independent trauma surgeon to confirm reproducibility of radiological assessment of fracture angulations (intra-class correlation). Statistical analyses were performed with Statistical Package for Social Sciences (SPSS) version 20.0 (SPSS Inc., Chicago, IL, USA). P-values < 0.05 were considered statistically significant.

### **RESULTS**

Our search identified 917 children with a forearm fracture who underwent closed reduction. Re-angulation (≥15°) occurred in 126 patients (=14%), hereby meeting the inclusion criteria for enrolment (Figure 2).

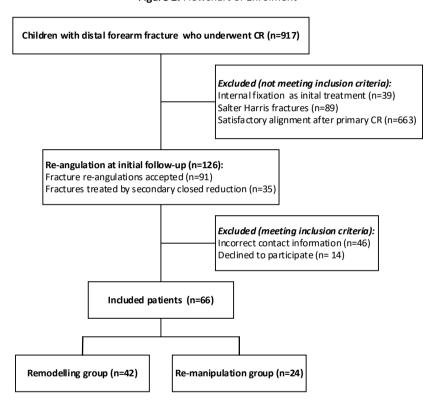

Figure 2: Flowchart of Enrolment

Re-manipulation was performed in 35 children (=28% of 126), of whom 12 received additional internal fixation with K-wires. We included 66 children with a mean age of 9.6 years (±2.9) at the time of fracture. Table 1 shows the patient demographics, treatment chronology and fracture characteristics of the study population.

**Table 1:** Patient demographics/fracture characteristics of the study population

Total	Re-manipulation	Conservative
66	24	42
39	16	23
27	8	19
56%	54%	57%
) 9.6 (±2.9)	9.8 (± 2.7)	9.3 (± 3.1)
15 (±9)	11 (±4)*	17 (±11)*
46 (±15)	57 (±19)*	40 (±7)*
4.0 (± 1.7)	4.8 (±1.6) *	3.6 (±1.7)*
9.1	0	14.3
56.1	62.5	52.4
34.8	37.5	33.3
53	38	62
48	44	50
	66 39 27 56% ) 9.6 (±2.9) 15 (±9) 46 (±15) 4.0 (± 1.7) 9.1 56.1 34.8	66 24 39 16 27 8 56% 54% ) 9.6 (±2.9) 9.8 (± 2.7) 15 (±9) 11 (±4)* 46 (±15) 57 (±19)* 4.0 (± 1.7) 4.8 (±1.6) *  9.1 0 56.1 62.5 34.8 37.5 53 38

We reviewed the functional, radiological and subjective outcome of 39 patients clinically and the subjective outcome of an additional 27 patients via telephone. There was a mean follow-up of 4.0 years; 4.8 years in the re-manipulation group, 3.6 years in the conservative group. There was no significant difference between the groups in terms of age, gender and side or dominance of the injured extremity. Re-angulation occurred after a mean of 15 ( $\pm$ 9) days post injury. Re-manipulation was performed after a mean of 11 ( $\pm$ 4) days post injury. A significant difference in total duration of treatment was found in favor of the conservative group with a mean of 17 days shorter total treatment duration.

Comparison of radiological results between the two treatment groups are presented in Table 2. At time of injury fracture angulations were similar between the two groups. When re-angulation occurred ( $\pm 15$  days post injury), in the age category of <12 years there was no significant difference in angulation between fractures of the two treatment groups. In the age category of children  $\geq 12$  years, the re-manipulation group had significantly greater re-angulations than the conservative group. Re-manipulation was initially successful in all cases, but fractures healed with a mean residual angulation of  $12^{\circ}$  due to secondary reangulation. This was significantly less than seen in children <12 years in the conservative group. No significant difference in angulation was seen between groups in children  $\geq 12$  years post re-manipulation. At final follow-up, near anatomical alignment was achieved in all patients and no significant difference was found in degree of angulation.

**Table 2:** Patient demographics/fracture characteristics of the study population

True angulation (±SD):	n (=66)	Trauma	At time of re-	Post re-	Final follow-up
			angulation	manipulation	(n=39)
Children <9 years					
Re-manipulation	8	26°± 13°	31°± 9°	12°± 7°	3°± 2° (n =7)
Conservative	21	31°± 11°	25°± 6°	Χ	1°± 2° (n=13)
P-value	-	0.36	0.12	0.00*	0.51
Children 9-12 years					
Re-manipulation	10	28°± 9°	26°± 7°	12°± 6°	1°± 2° (n=7)
Conservative	12	33°± 15°	21°± 5°	Χ	3°± 3° (n=5)
P-value	-	0.24	0.12	0.00*	0.37
Children ≥12 years					
Re-manipulation	5	28°± 20°	25°± 6°	15°± 9°	2°±2° (n=2)
Conservative	9	26°± 10°	19°± 3°	Χ	6°± 4° (n=5)
Significance	-	0.85	0.04	0.45*	0.14
Total					
Re-manipulation	24	27° ±13°	27° ±8°	12° ±7°	2° ±2°
Conservative	42	31° ±12°	23° ±6°	Χ	3°±3°
Significance	-	0.27	0.01	0.00*	0.21

<sup>\*</sup> compared to angulation of conservative group at time of re-angulation.

In terms of functional outcome, there were no significant differences between the two groups at final follow-up, likewise when subdivided by age. Limitations in functional outcome were minimal and are presented in Table 3. Following the criteria of Price <sup>28</sup>, there were 18 excellent, 4 good and 1 fair outcomes in the conservative group and 12 excellent, 3 good and 1 poor outcomes in the re-manipulation group. The patient with a poor outcome in the re-manipulation group had a progressive loss of strength of >50%, which caused moderate to severe complaints during daily activities. The fracture of this child was re-manipulated and fixated with K-wires. The patient with a fair outcome in the conservative group had ulnar-sided wrist pain due to positive ulnar variance requiring ulna shortening osteotomy at skeletal maturity. Both children with inferior outcomes were above 12 years of age. All others had a near full to full range of motion and grip strength and all had returned to normal activities without restrictions. Overall outcome was not significantly different between treatment groups (p=0.81).

Patients' subjective assessment of pain, function and cosmetics (VAS) are presented in Table 3 and demonstrated no significant difference between groups. The ABILHANDS-kids questionnaire (n=66) revealed a score of 40.8 ( $\pm$ 3.0) in the re-manipulation group and a score of 41.0 ( $\pm$ 1.9) in the conservative group (maximal score: 42). Patients subjectively reviewed had no significant differences in patient demographics or fracture angulations when compared to those clinically reviewed. Associated ulna fractures did not influence outcomes significantly.

The inter-reproducibility of the radiological assessment of the degree of true angulation showed an intra-class correlation range of 0.88 - 0.98.

**Table 3:** Data on limitation of range of motion, grip strength\* and VAS scores

	Re-manipulation group	Conservative group
	(n=16)	(n=23)
Loss of Pro-supination	4° (±5°)	6° (±6°)
Loss of Radial – ulnar deviation	5° (±7°)	5° (±7°)
loss of Wrist flexion/extension	2° (±4°)	2° (±6°)
Grip strength (in kg)	3 (±6)	1 (±3)
VAS Satisfaction**	8.8 (±2.0)	9.2 (±1.3)
VAS Cosmetic appearance**	9.4 (±1.1)	9.0 (±1.6)
VAS Pain**	0.8 (±1.4)	1.2 (±1.4)

<sup>\*</sup> Limitation is in comparison to the contralateral arm.

<sup>\*\*</sup> VAS scores (in cm) ranging from 0-10 cm (with 0 being the best and 10 the worst) There are no statistically significant differences between the groups

### **DISCUSSION**

The purpose of this study was to analyze the effect of manipulating re-angulations of initially reduced pediatric distal forearm fractures on the long-term outcome. We hypothesized that re-manipulations are often unnecessary. At final follow-up, near anatomical alignment was achieved in all patients and no significant difference was found in residual angulation between the treatment groups, despite the fact that the conservative group had greater residual angulation than the re-manipulation group. At final follow-up both groups performed just as well in terms of functional and subjective outcomes. Figure 3 demonstrates the power of remodeling over time.

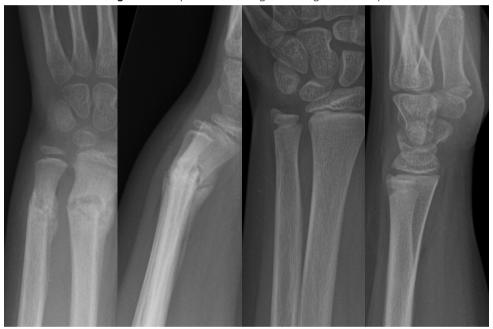

Figure 3: Example of remodeling in radiological follow-up

Degree of remodeling (8 weeks)

Degree of remodeling (2.5 years)

One of the factors affecting the decision whether or not to re-manipulate is evidently the degree of angulation. Our study revealed that children <12 years old did not differ significantly in degree of fracture re-angulation initially, when the decision whether or not to re-manipulate was made. However, they still received different types of treatment (one being more invasive). This clearly indicates that when opting for re-manipulation, not only the severity of angulation, but also surgeons' preferences and parents' opinions are taken into account in the decision-making process whether to manipulate or not.

At final follow-up, our study did not demonstrate superior radiological, functional or subjective outcomes in the re-manipulation group. Therefore, re-manipulations in children <12 years would seem unnecessary, as fracture re-angulations did not vary significantly within this age category. In children ≥12 years, re-angulations were more severe in the remanipulation group. This reveals that especially in the older children, severity of angulation plays an important part in the decision whether or not to perform secondary manipulation. As expected and in accordance with the literature, the capacity for remodeling at the fracture site was greater in the younger children than in the older children <sup>29</sup>. However, the degree of secondary angulation seen in the conservative group did exceed the amount considered tolerable and nevertheless, satisfactory results were still achieved. This deems guidelines too strict.

Only a few randomized controlled trials have compared functional outcomes following closed reduction and cast immobilization versus percutaneous pin fixation of angulated distal radius or both bone forearm fracture in children thus far <sup>3; 30; 31</sup>. Two RCTs found no significant difference in functional outcome after a mean period of approximately 3 months 30; 31 and one randomized controlled trial showed a significantly lower rate of loss of pronation/supination after percutaneous pin fixation of forearm fractures at 6 months follow-up<sup>3</sup>, whereas our study shows predominantly excellent functional outcomes after a mean period of 4.0 years. This highlights that remodeling takes place over a long period of time and functional outcome can be restored in due time. Thereby, Zimmerman et al. also found that in children < 10 years large dislocations at the time of fracture healing do not influence the 10-year functional outcome and that repeated reduction of fractures produced significantly poorer results in the long term <sup>20</sup>. Furthermore, Price et al. studied the outcome of angulated pediatric forearm fractures after a mean follow-up of 5.8 years and found 32 excellent, 4 good, 3 fair and 0 poor outcomes 28. Using the same grading system, we found similar results in overall outcome of fractures left to correct by remodeling.

Our findings suggest that the criteria of published guidelines recommending when to manipulate pediatric forearms fractures are too strict. This is supported by other studies: despite protocols suggesting to re-manipulate all fractures that fail to maintain these reduction parameters, only 51% of these children received secondary manipulation, found in two impartial studies <sup>3; 18</sup> and a recent study by Asadollahi et al. concludes that only a small number of fractures that lose reduction require a second intervention <sup>32</sup>. Reasons for clinicians to avoid (re-)manipulations of children's fractures are mainly based on risks associated with anesthesia <sup>33-37</sup>. Moreover, the treating surgeon may expect correction of the malunion by growth, may be reluctant to burden the child again and prolong the period of casting, or may find it difficult to accept failure of the initial treatment. In our study a delay of 17 days in total duration of treatment was seen in the re-manipulation group, causing extra discomfort and interference with daily activities without accomplishing superior outcomes.

#### Limitations

Our study had some limitations. In our study, all included children were managed with an above elbow cast according to our institute's former clinical management protocol. Recent literature <sup>38-44</sup> provides insights that below-elbow casting (BEC) is not inferior to above-elbow casting (AEC) and should be considered first-choice for conservative treatment. A recent meta-analysis by Hendrickx et al., updated by Bekerom et al. in 2012 including 5 randomized controlled trials comparing AEC versus BEC for the treatment of distal third forearm fractures in children had the following results: BEC had significantly fewer loss of reduction (OR 0.44 (0.24-0.82)); there was no significant difference in the number of performed re-manipulations (OR 0.64 (0.34-1.20)); there was no significant difference in plaster-related complications (OR 0.60 (0.42-1.12)) and children treated with BEC missed less school days and encountered less difficulties in daily living. In the interim, our protocol has been updated and we have implemented the use of below-elbow casting to treat metaphyseal distal radius or both-bone forearm fractures.

Due to the retrospective nature of this research, recruitment rates were modest. Geographic dispersion of the study population meant that 27 out of 66 children were unable to revisit clinics. Patients who could not revisit clinics did not significantly differ from those who were clinically reviewed in terms demographics, baseline fracture angulations and long-term subjective outcomes. Patients clinically reviewed thus represent a good sample of the homogenous total group of participants. Franklin et al. suggested that the ideal study to aid in evidence-based decision-making for pediatric distal forearm fractures would be a randomized controlled trial comparing cast immobilization and closed reduction versus operative management, in children aged older than 8 years with distal metaphyseal forearm fractures with angulation ≥20°, subdivided for fracture classification, with a minimum of 5 years of follow-up, studying the final functional outcome, defined as pronation and supination at final presentation <sup>10</sup>. In our opinion, the treatment option of below-elbow cast immobilization without closed reduction in children up to 12 years of age should be included in this ideal RCT.

The mean age for ossification of the physis differs between boys and girls (14.5 and 12.9 years, respectively) <sup>45</sup> which suggests a divergence in remodeling capacity especially in the oldest group. We did not detect a gender difference in remodeling capacity within this group, though statistical power might not have been strong enough. Numbers of males and females were however homogenous within all 3 groups, which balanced potential differences.

A difference in length of follow-up between the two groups was seen. Mean follow-up was 4.8 years in the re-manipulation group compared to 3.6 years in the conservative group. Yet, this reinforces our hypothesis, because the shorter follow-up period disadvantaged the conservative group in its remodeling potential.

Lastly, the clinical applicability of "true angulation" requires further investigation.

#### CONCLUSIONS

As a result of our findings, when re-angulation occurs at our institute, we now accept up to 30° true angulation in children <9 years; up to 25° true angulation in children aged 9 - <12; and 20° true angulation in children ≥12 years. We based these recommendations on our observed range of angulations within 1 SD from the mean of each age category which lead to predominantly excellent outcomes. If these recommendations would have been implemented beforehand, only three patients in the conservative group and nine patients in the re-manipulation group would have been re-manipulated. This would decrease the amount of re-manipulations performed by 50% without, to our beliefs, compromising outcomes. Our results provide yet another piece of evidence to justify this non-invasive management approach preferred by many clinicians.

We conclude that re-manipulation of re-angulated pediatric distal forearm fractures in children <12 years does not provide an improved 4-year outcome as compared to conservative management. Children ≥12 years also demonstrated to exceed the expected remodeling capacity and achieved satisfactory outcomes. Therefore, we recommend to accept up to 30° true angulation in children <9 years; up to 25° true angulation in children aged 9 -<12; and 20° true angulation in children ≥12 years. We believe that the clinician's reluctance to perform re-manipulations can be justified and suggest thinking twice before re-manipulating children's forearm fractures in clinical practice.

#### REFERENCES

- 1 Walters PM MA (2006) Fractures of the distal radius and ulnarBeaty JH, Kasser JR (eds) Rockwood and Wilkins' Fractures in Children.5th edn. Lippincott Williams & Wilkins, Philadelphia, PA, USA, pp pp 337-400
- 2 Alemdaroglu KB, Iltar S, Cimen O, Uysal M, Alagoz E, Atlihan D (2008) Risk factors in redisplacement of distal radial fractures in children. J Bone Joint Surg Am, 90(6):1224-1230
- 3 Colaris JW, Allema JH, Biter LU, et al. (2013) Re-displacement of stable distal both-bone forearm fractures in children: a randomised controlled multicentre trial. Injury, 44(4):498-503
- 4 McQuinn AG, Jaarsma RL (2012) Risk factors for redisplacement of pediatric distal forearm and distal radius fractures. J Pediatr Orthop, 32(7):687-692
- 5 Wilkins KE OBE (1996) Fractures of the distal radius and ulnaFractures in children, 4 edn. Lippincott-Raven, Philadelphia, pp 451-515
- 6 Hove LM, Brudvik C (2008) Displaced pediatric fractures of the distal radius. Arch Orthop Trauma Surg, 128(1):55-60
- 7 Ploegmakers JJ, Verheyen CC (2006) Acceptance of angulation in the non-operative treatment of pediatric forearm fractures. J Pediatr Orthop B, 15(6):428-432
- 8 Flynn JM, Jones KJ, Garner MR, Goebel J (2010) Eleven years experience in the operative management of pediatric forearm fractures. J Pediatr Orthop, 30(4):313-319
- 9 Zionts LE, Zalavras CG, Gerhardt MB (2005) Closed treatment of displaced diaphyseal both-bone forearm fractures in older children and adolescents. J Pediatr Orthop, 25(4):507-512
- 10 Franklin CC, Robinson J, Noonan K, Flynn JM (2012) Evidence-based medicine: management of pediatric forearm fractures. J Pediatr Orthop, 32 Suppl 2:S131-134
- 11 Eismann EA, Little KJ, Kunkel ST, Cornwall R (2013) Clinical research fails to support more aggressive management of pediatric upper extremity fractures. J Bone Joint Surg Am, 95(15):1345-1350
- 12 Proctor MT, Moore DJ, Paterson JM (1993) Redisplacement after manipulation of distal radial fractures in children. J Bone Joint Surg Br, 75(3):453-454
- 13 Jordan RW, Westacott DJ (2012) Displaced pediatric distal radius fractures--when should we use percutaneous wires? Injury, 43(6):908-911
- 14 van Egmond PW, Schipper IB, van Luijt PA (2012) Displaced distal forearm fractures in children with an indication for reduction under general anesthesia should be percutaneously fixated. Eur J Orthop Surg Traumatol, 22(3):201-207
- 15 Monga P, Raghupathy A, Courtman NH (2010) Factors affecting remanipulation in pediatric forearm fractures. J Pediatr Orthop B, 19(2):181-187
- 16 Haddad FS, Williams RL (1995) Forearm fractures in children: avoiding redisplacement. Injury, 26(10):691-692
- 17 Johari AN, Sinha M (1999) Remodeling of forearm fractures in children. J Pediatr Orthop B, 8(2):84-87
- 18 Pretell Mazzini J, Beck N, Brewer J, Baldwin K, Sankar W, Flynn J (2012) Distal metaphyseal radius fractures in children following closed reduction and casting: can loss of reduction be predicted? Int Orthop, 36(7):1435-1440

- 19 Voto SJ, Weiner DS, Leighley B (1990) Redisplacement after closed reduction of forearm fractures in children. J Pediatr Orthop, 10(1):79-84
- 20 Zimmermann R, Gschwentner M, Kralinger F, Arora R, Gabl M, Pechlaner S (2004) Long-term results following pediatric distal forearm fractures. Arch Orthop Trauma Surg, 124(3):179-186
- 21 Greenspan A (2011) Orthopedic Radiology, a practical approach. Wolters Kluwer Health/Lippincott, Williams & Wilkins, Philadelphia
- 22 Ries M, O'Neill D (1987) A method to determine the true angulation of long bone deformity. Clin Orthop Relat Res(218):191-194
- 23 Bar HF, Breitfuss H (1989) Analysis of angular deformities on radiographs. J Bone Joint Surg Br, 71(4):710-711
- 24 Larsen E, Vittas D, Torp-Pedersen S (1988) Remodeling of angulated distal forearm fractures in children. Clin Orthop Relat Res(237):190-195
- 25 Vittas D, Larsen E, Torp-Pedersen S (1991) Angular remodeling of midshaft forearm fractures in children. Clin Orthop Relat Res(265):261-264
- 26 Arnould C, Penta M, Renders A, Thonnard JL (2004) ABILHAND-Kids: a measure of manual ability in children with cerebral palsy. Neurology, 63(6):1045-1052
- 27 Buffart LM, Roebroeck ME, Janssen WG, Hoekstra A, Hovius SE, Stam HJ (2007) Comparison of instruments to assess hand function in children with radius deficiencies. J Hand Surg Am, 32(4):531-540
- 28 Price CT, Scott DS, Kurzner ME, Flynn JC (1990) Malunited forearm fractures in children. J Pediatr Orthop, 10(6):705-712
- 29 Colaris JW, Allema JH, Reijman M, et al. (2013) Risk factors for the displacement of fractures of both bones of the forearm in children. Bone Joint J, 95-B(5):689-693
- 30 Miller BS, Taylor B, Widmann RF, Bae DS, Snyder BD, Waters PM (2005) Cast immobilization versus percutaneous pin fixation of displaced distal radius fractures in children: a prospective, randomized study. J Pediatr Orthop, 25(4):490-494
- 31 McLauchlan GJ, Cowan B, Annan IH, Robb JE (2002) Management of completely displaced metaphyseal fractures of the distal radius in children. A prospective, randomised controlled trial. J Bone Joint Surg Br, 84(3):413-417
- 32 Asadollahi S, Ooi KS, Hau RC. Distal radial fractures in children: risk factors for redisplacement following closed reduction. J Pediatr Orthop. 2015;35(3):224-228
- 33 Do TT, Strub WM, Foad SL, Mehlman CT, Crawford AH (2003) Reduction versus remodeling in pediatric distal forearm fractures: a preliminary cost analysis. J Pediatr Orthop B, 12(2):109-115
- 34 Crawford SN, Lee LS, Izuka BH (2012) Closed treatment of overriding distal radial fractures without reduction in children. J Bone Joint Surg Am, 94(3):246-252
- Jones K, Weiner DS (1999) The management of forearm fractures in children: a plea for conservatism. J Pediatr Orthop, 19(6):811-815
- Warela CD, Lorfing KC, Schmidt TL (1995) Intravenous sedation for the closed reduction of fractures in children. J Bone Joint Surg Am, 77(3):340-345
- 37 Al-Ansari K, Howard A, Seeto B, Yoo S, Zaki S, Boutis K (2007) Minimally angulated pediatric wrist fractures: is immobilization without manipulation enough? Can J Emerg Med, 9(1):9-15

- 38 Hendrickx RP, Campo MM, van Lieshout AP, Struijs PA, van den Bekerom MP (2011) Above- or below-elbow casts for distal third forearm fractures in children? A meta-analysis of the literature. Arch Orthop Trauma Surg, 131(12):1663-1671
- 39 van den Bekerom MP, Hendrickx RH, Struijs PA (2012) Above- or below-elbow casts for distal third forearm fractures in children? An updated meta-analysis of the literature. Arch Orthop Trauma Surg, 132(12):1819-1820
- 40 Bohm ER, Bubbar V, Yong Hing K, Dzus A (2006) Above and below-the-elbow plaster casts for distal forearm fractures in children. A randomized controlled trial. J Bone Joint Surg Am, 88(1):1-8
- 41 Webb GR, Galpin RD, Armstrong DG (2006) Comparison of short and long arm plaster casts for displaced fractures in the distal third of the forearm in children. J Bone Joint Surg Am, 88(1):9-17
- 42 Paneru SR, Rijal R, Shrestha BP, et al. (2010) Randomized controlled trial comparing above- and below-elbow plaster casts for distal forearm fractures in children. J Child Orthop, 4(3):233-237
- 43 Colaris JW, Biter LU, Allema JH, et al. (2012) Below-elbow cast for metaphyseal both-bone fractures of the distal forearm in children: a randomised multicentre study. Injury, 43(7):1107-1111
- 44 Rahman N AW (2011) Comparison of below the elbow cast with above the elbow cast in treating distal third forearm fractures in children. J Surg Pak (Int), 16(4):140-144
- 45 Ogden JA (2000) Skeletal injury in the child, 3rd edn. Springer, New York

Think twice before re-manipulation

# Do we need to stabilize all reduced metaphyseal both-bone forearm fractures in children with K-wires?

Clin Orthop Relat Res. 2022 Feb 1;480(2):395-404.

Kasper Roth, Leon Diederix, Pim Edomskis, Linde Musters, Jan Allema, Gerald Kraan, Max Reijman, Joost Colaris

The first two authors contributed equally to this manuscript.

#### **ABSTRACT**

#### Background:

Short-term follow-up studies have shown that reduced metaphyseal both-bone forearm fractures in children should be treated with K-wires to prevent re-displacement and inferior functional results. Minimum 5-year follow-up studies are limited. Range of motion, patient-reported outcome measures and radiographic parameters at minimum 5-year follow-up should be evaluated because they could change insights into how to treat pediatric metaphyseal forearm fractures.

#### Questions/purposes:

- 1) Does K-wire stabilization of reduced metaphyseal both-bone forearm fractures in children provide better forearm rotation at minimum 5-year follow-up?
- 2) Do malunions (untreated re-displaced fractures) of reduced metaphyseal both-bone forearm fractures in children induce worse functional results?
- 3) Which factors lead to limited forearm rotation at minimum 5-year follow-up?

#### Methods:

We analyzed the extended minimum 5-year follow-up of a randomized controlled trial in which children with a reduced metaphyseal both-bone forearm fracture were randomized to either an above-elbow cast (Casting group) or fixation with K-wires and an above-elbow cast (K-wire group). Between January 2006 and December 2010, 128 patients were included in the original randomized control trial: 67 in the Casting group and 61 in the Kwire group. For the current study, based on an a priori calculation it was determined that, with an anticipated mean limitation in pro-supination (forearm rotation) of 7° ± 7° in the Casting group and 3° in the K-wire group, a power of 80% and a significance of 0.05, the two groups should consist of 50 patients each. Between January 2014 and May 2016, 82% (105 of 128) patients were included with a mean follow-up of 6.8 ± 1.4 years: 54 in the Casting group and 51 patients in the K-wire group. At trauma, patients had a mean age of 9 ± 3 years and had mean angulations of the radius and ulna of 25° ± 14° and 23° ± 18°, respectively. The primary result was limitation in forearm rotation. Secondary outcome measures were radiologic assessment, patient-reported outcome measures (QuickDASH and ABILHAND-kids), handgrip strength and VAS score for cosmetic appearance. Assessments were performed by the first author (unblinded). Multivariable logistic regression analysis was performed to analyze which factors led to a clinically relevant limitation in forearm rotation.

#### Results:

There was a mean limitation in forearm rotation of  $5^{\circ} \pm 11^{\circ}$  in the Casting group and  $5^{\circ} \pm 8^{\circ}$  in the K-wire group with a mean difference of 0.3° (95% CI -3° to 4°; p = 0.86). Malunions occurred more often in the Casting group than in the K-wire group: 19% (13 of 67) versus 7% (4 of 61) with an OR of 0.22 for K-wiring (95% CI 0.06 to 0.80; p = 0.02). In patients in whom a malunion occurred (Malunion group), there was a mean limitation in forearm rotation of  $6^{\circ} \pm 16^{\circ}$  versus  $5^{\circ} \pm 9^{\circ}$  in patients who did not have a malunion (Acceptable alignment group), with a mean difference 0.8° (95% CI -5° to 7°; p = 0.87). Factors associated with a limited forearm rotation  $\geq$  20° were a malunion after above-elbow casting (OR 5.2 [95% CI 1.0 to 27]; p = 0.045) and a refracture (OR 7.1 [95% CI 1.4 to 37]; p = 0.02).

#### Conclusions:

At a minimum of 5 years after injury, in children with a reduced metaphyseal both-bone forearm fracture, there were no differences in forearm rotation, patient-reported outcome measures nor radiographic parameters between patients treated with only an above-elbow cast compared with those treated with additional K-wire fixation. Re-displacements occur more often if treated by an above-elbow cast alone. If fracture re-displacement is not treated promptly, this leads to a malunion, which is a risk factor for a clinically relevant ( $\geq$  20°) limitation in forearm rotation at minimum 5-year follow-up. Children with metaphyseal both-bone forearm fractures can be treated with closed reduction and casting without additional K-wire fixation. Nevertheless, a clinician should inform parents and patient about the high risk of fracture re-displacement, (and therefore malunion) with risk for limitation of forearm rotation if left untreated. Weekly radiographic monitoring is essential. If re-displacement occurs, re-manipulation and fixation with K-wires should be considered based on gender, age and direction of angulation. Future research is required to establish the influence of (skeletal) age, gender, and the direction of malunion angulation on clinical outcome.

#### Level of Evidence:

Level I, therapeutic study.

#### INTRODUCTION

#### Background

Reduced metaphyseal both-bone forearm fractures have been shown to re-displace in a cast in up to 46% <sup>9, 26</sup> and have a 3.6 to 23 times higher risk for re-displacement than isolated distal radius fractures <sup>16, 31</sup>. In 2013, we published <sup>9</sup> a randomized controlled trial (RCT) that included 128 children with a reduced stable metaphyseal both-bone forearm fracture who were randomized to an above-elbow cast with or without percutaneous K-wire fixation. Children treated with an above-elbow cast alone had a higher risk of re-displacement and a higher risk of limiting pro-supination (forearm rotation) than children who had additional K-wire fixation, after a mean follow-up of 7 months. Thus, pinning of apparently stable both-bone distal forearm fractures in children was recommended to prevent re-displacement <sup>9</sup>.

#### Rationale

There has been a recent increase in operative management to treat fractures in children, despite the fact that there have been no long-term outcome studies showing superior results following operative treatment <sup>12, 14</sup>. As mentioned, the goal of operative treatment is to prevent re-displacement. If re-displacement of a metaphyseal forearm fracture occurs after conservative treatment, a clinician has two options: to reduce the fracture again (with or without K-wire fixation) or to accept malunion and hope that the remodeling that occurs during growth will result in acceptable cosmetics and function (Fig. 1) <sup>25</sup>. Tremendous remodeling is especially apparent in young children (younger than 10 years) with a distal fracture near the most active growth plate <sup>19, 27, 30</sup>. Treatment discussion is ongoing about what degree of malunion results in an acceptable long-term clinical result <sup>23, 32, 33</sup>. Minimum 5-year follow-up should be evaluated because it could change insights into the treatment of pediatric metaphyseal forearm fractures.

Therefore, we asked:

- 1) Does K-wire stabilization of reduced metaphyseal both-bone forearm fractures in children provide better forearm rotation at minimum 5-year follow-up?
- 2) Do malunions (untreated re-displaced fractures) of reduced metaphyseal both-bone forearm fractures in children induce worse functional results?
- 3) Which factors lead to limited forearm rotation at minimum 5-year follow-up?

Figures 1A-F

G

B

C

D

E

F

These sagittal radiographs are from a patient with a displaced metaphyseal both-bone forearm fracture, including:

- (Fig. 1-A) an initial radiograph of the fracture,
- (Fig. 1-B) after reduction,
- (Fig. 1-C) re-displacement after 10 days,
- (Fig. 1-D) 25 days after trauma,
- (Fig. 1-E) 5 months after trauma, and
- (Fig. 1-F) 7.5 years after trauma.

#### PATIENTS AND METHODS

#### Study Design and Setting

We report the extended follow-up of a published RCT with a minimum follow-up of 5 years. Children with a displaced metaphyseal both-bone forearm fracture were included in one of four participating Dutch hospitals: Erasmus Medical Center (Rotterdam), Haga Hospital (The Hague), Reinier de Graaf Hospital (Delft) and Franciscus Hospital (Rotterdam). Our initial institutional review board protocol did not specify another follow-up moment 5 years later. However, after finishing data collection of the original RCT, we thought this would be informative and initiated the current extended follow-up study. In the published RCT, between January 2006 and December 2010, 128 patients were included (67 in the Casting group and 61 patients in the K-wire group). For the current study, we invited all 128 patients to revisit the outpatient department. Between January 2014 and May 2016, 82% (105 of 128) patients were included: 54 of the Casting group and 51 of the K-wire group (CONSORT flowchart of enrollment is supplied in Fig. 2).

Enrollment Children with displaced metaphyseal both-bone forearm fractures Randomized (n = 128) Allocation Allocated to AEC group Allocated to K-wire group (n = 61) (n = 67)Follow-up Lost to follow-up (no reaction to invitation Lost to follow-up (no reaction to invitation for for secondary analysis) (n = 13) secondary analysis) (n = 10) **Analysis** Analyzed (n = 51) Analyzed (n = 54)

**Figure 2:** This CONSORT study flow diagram demonstrates the selection and flow of patients:

#### **Participants**

In the original RCT, we included children younger than 16 years who had a displaced metaphyseal fracture of the distal radius and ulna. We included only children with a displaced forearm fracture that was stable after closed reduction in the operating room. The criteria for fracture reduction were defined a priori: a fracture was reduced if radius and/or ulna showed displacement on a posteroanterior and/or lateral radiograph. Fracture displacement was based on angulation (> 15° for children aged younger than 10 years and > 10° for children between 10 to 16 years) and/or translation (more than half bone diameter) and/or any rotation. Fracture re-displacement was defined by the loss of reduction (angulation and/or translation) according to these primary reduction criteria <sup>9</sup>. Based on the occurrence of re-displacement, we divided all included patients into two additional groups (Malunion and Acceptable alignment group). Malunion was defined as the occurrence of fracture re-displacement, meeting the above-mentioned criteria for reduction, but was left untreated (contrary to RCT protocol) and thus consolidated in a malunited position.

#### **Description of Treatment**

All included patients underwent closed reduction. Thereafter, the fracture was tested for stability. The fracture was defined as unstable if full pronation and supination of the forearm caused re-displacement <sup>9</sup>. Unstable fractures were excluded and were treated with K-wire fixation. The remaining fractures were defined as stable and were randomized between above-elbow casting alone (Casting group) or K-wire pinning with an above-elbow cast (K-wire group), both for 4 weeks.

#### Randomization

In the published RCT, participants were randomly assigned and treated in the Casting or K-wire group. An independent clinician randomized the children by sealed envelopes with varied block sizes. The children, parents and clinicians were not blinded for randomization. For the current RCT, we obtained informed consent from all parents and all children aged at least 12 years. Patients unable to attend were, if possible, interviewed via telephone to complete patient-reported outcome measure questionnaires.

#### Variables, Outcome Measures, Data Sources, and Bias

Our primary outcome measure was limitation in pro-supination (forearm rotation) compared with the contralateral side. Secondary outcome measures were radiologic assessment; patient-reported outcome measures, including the Dutch version of the QuickDASH questionnaire and ABILHAND-kids questionnaire <sup>2, 3, 6</sup> handgrip strength percentage of the contralateral side; and the VAS score for cosmetic appearance.

One unblinded orthopedic surgeon (JWC) examined all patients during short-term follow-up (mean of 7.1 months) after the initial trauma for the original RCT <sup>9</sup>. A second independent orthopedic surgeon (LWD) examined all patients at minimum 5-year follow-up (unblinded). Forearm rotation was evaluated using a standardized procedure: visual estimation and a two-increment goniometer <sup>8</sup>. Handgrip strength was measured using a JAMAR dynamometer (Lafayette Instrument Company, Lafayette, IN, USA). Cosmetic appearance (forearm morphology and possible scars) was assessed by the first author (LWD) and either by the patient or by the parent, if the patient was younger than 17 years. This VAS was scored in the traditional way on a 10-cm line <sup>13</sup>. A score of 10 was defined as cosmetically best. Radiographic examination was performed. One of the authors (PE) measured the radiologic intramedullary angulation of the radius and ulna on posteroanterior and lateral radiographs taken at the time of cast removal (consolidation) and at final follow-up <sup>17</sup>. Radiographic angulation was remeasured in 25 patients by the primary author (LWD) to assess reproducibility.

#### **Ethical Approval**

Our institutional review board approved this post-trial follow-up study, which was registered under protocol number NL41839.098.12. The original RCT  $^9$  was registered in ClinicalTrials.gov with registry identifier NCT 00397852.

#### Statistical Analysis, Study Size

In the previous RCT, after a mean follow-up of 7 months, a limitation of forearm rotation of  $14^{\circ} \pm 14^{\circ}$  was seen in the Casting group and  $7^{\circ} \pm 9^{\circ}$  in the K-wire group <sup>9</sup>. We expected that over time, limitation of pro-supination would decrease with approximately 50% at minimum 5-year follow-up. With an a priori calculation, we determined that with an anticipated mean limitation in pro-supination of  $7^{\circ} \pm 7^{\circ}$  in the Casting group and an anticipated mean limitation in pro-supination of  $3^{\circ} \pm 5^{\circ}$  in the K-wire group, a power of 80% and a significance of 0.05, the two groups should consist of 50 patients each.

It was established whether the variables had a normal distribution using the normality Shapiro–Wilk test. Based on these analyses, the results are presented as means  $\pm$  SD, mean difference (95% confidence interval and p values. Patient demographics included for minimum 5-year follow-up were compared between the study groups (Casting group versus K-wire group) using the independent samples t-test (Table 1).

Radiographic and functional results were analyzed using independent samples t-test comparing the Casting group versus K-wire group (Table 2) and comparing patients in whom a malunion occurred (Malunion group) with patients who did not have a malunion (Acceptable alignment group) (Table 3). To assess the interrater reproducibility of the radiographic assessment, we calculated the intraclass correlation coefficient (Type C).

Multivariable logistic regression analysis was performed to analyze which factors led to a clinically relevant limitation in forearm rotation at minimum 5-year follow-up, defined as a limitation of forearm rotation ≥ 20° (as dependent variable), a cutoff point which has been used previously <sup>10</sup>. The following factors were included in our exploratory analysis (univariate logistic regression): intervention (Casting group versus K-wire group); occurrence of a malunion (Malunion versus Acceptable alignment group) and occurrence of a refracture (group versus non refracture group), age at trauma (age younger than 10 years versus age 10 years or older) and sex (male versus female). A p value < 0.05 during univariate logistic regression was used as a threshold to determine which factors progressed to the more definitive multivariable logistic regression analysis. Statistical analyses were performed using IBM SPSS Statistics, version 23 (SPSS Inc., Chicago, IL, USA).

#### **Patient Demographics**

Of the patients who were included in the original RCT  $^9$ , 82% (105 of 128) participated in the current study. Fifty-four of the original 67 participants who were allocated to the Casting group and 51 of the original 61 participants who were allocated to K-wire fixation participated. Eighteen percent (23 of 128) of patients were lost to follow-up. The mean length of follow-up was  $6.8 \pm 1.4$  years. Baseline characteristics were similar between the groups (Table 1). At trauma, patients had mean angulations of the radius and ulna of  $25^{\circ} \pm 14^{\circ}$  and  $23^{\circ} \pm 18^{\circ}$ , respectively. The interrater reliability of the radiologic measurement had an intraclass correlation of 0.83 (95% CI 0.57 to 0.94).

In the original RCT, in the Casting group, re-displacement occurred in 30 patients in the first weeks after trauma, 17 of whom underwent re-manipulation (six received additional K-wire fixation) and 13 of whom accepted re-displacement (the Malunion group). Eighty-three percent (25 of 30) of patients with re-displacements were available for minimum 5-year follow-up. In this group of 25 patients, 14 patients underwent re-manipulation, and 11 patients accepted the re-displacement (the Malunion group). Refractures occurred in 11 of 128 patients, nine of whom were reevaluated at final follow-up.

**Table 1.** Patient demographics

Characteristic	Casting group	K-wire group	Mean difference	p-value
	(n = 54)	(n = 51)	(95% CI)	
Age at trauma	9 ± 3	9 ± 3	-0.4 (-1.6 to 0.8)	0.49
Sex (% male)	61 (33)	69 (35)	7.5% (-11 to 26)	0.43
Dominant arm	52 (28)	45 (23)	6.8% (-13 to 26)	0.49
Fracture type radius				
Complete	76 (41)	84 (43)	19.1% (1 to 37)	0.04
Greenstick	24 (13)	16 (8)	-19.1% (-37 to -1)	0.04
Fracture type ulna				
Complete	44 (24)	47 (24)	1.3 (-1.8 to 2.1)	0.89
Greenstick	50 (27)	45 (23)	-4.9 (-24 to 15)	0.62
Torus	6 (3)	8 (4)	3.6 (-3.9 to 11)	0.34
Angulation radius, °	27 ± 16	23 ± 15	4.6 (-0.9 to 10)	0.10
Angulation ulna, °	25 ± 21	20 ± 13	5.0 (-1.7 to 12)	0.15

Data presented as % (n) or mean 6 SD, unless noted otherwise.

#### **RESULTS**

## Does K-wire Stabilization of Reduced Metaphyseal Both-bone Forearm Fractures in Children Provide Better Forearm Rotation at Minimum 5-year Follow-up?

K-wire stabilization of reduced metaphyseal both-bone forearm fractures in children did not provide better forearm rotation at minimum 5-year follow-up. There was a mean limitation in pro-supination in the K-wire group of  $5^{\circ} \pm 8^{\circ}$  and a mean limitation of  $5^{\circ} \pm 11^{\circ}$  in the Casting group with a mean difference of  $0.3^{\circ}$  (95% CI -3° to 4°; p = 0.86) (Table 2). Radiographic results were similar. There was less residual angulation of the radius in the coronal plane in the Casting group (4° [95% CI 3° to 5°) than in the K-wire group (5° [95% CI 4° to 6°], mean difference -1° (95% CI -3° to -0.4°; p = 0.04). We found no differences in patient-reported outcome measures (QuickDASH and ABILHAND-kids), VAS score for cosmetics, and handgrip strength (Table 2).

**Table 2.** Radiographic and functional results (Casting vs K-wire group)

		Casting group	K-wire group	Mean difference	p value
Radiographic outcomes		(n = 67)	(n = 61)	(95% CI)	
Consolidationa	Radius – PA	8° ± 7°	6° ± 4°	2° (-0.6° to 4°)	0.12
	Radius - Lateral	13° ± 10°	8° ± 4°	5° (2° to 9°)	0.01
	Ulna - PA	7° ± 4°	6° ± 4 °	1° (-0.7° to 3°)	0.25
	Ulna - lateral	7° ± 5°	7° ± 5°	0.5° (-2° to 3°)	0.67
		(n = 54)	(n = 51)		
7-year follow-up	Radius – PA	4° ± 3°	5° ± 3°	-1° (-3° to -0.4°)	0.04
	Radius - lateral	4° ± 3°	4° ± 3°	-0.4° (-2° to 0.9°)	0.52
	Ulna - PA	5° ± 3°	5° ± 3°	-0.3° (-2° to 1°)	0.68
	Ulna - lateral	3° ± 3°	4° ± 3°	-1° (-3° to 0.2°)	0.08
Functional outcom	nes				
7- year follow-up	Limitation in pro-supination	5° ± 11°	5° ± 8°	0.3° (-3° to 4°)	0.86
	QuickDASH	5.8 ± 11	3.4 ± 5	2.4 (-1.0 to 5.8)	0.16
	ABILHAND	41 ± 2	42 ± 1	-0.5 (-1.1 to 0.8)	0.09
	Cosmetics (patient)	8.3 ± 2	$7.8 \pm 3$	0.5 (-0.4 to 1.4)	0.29
	Cosmetics (clinician)	8.7 ± 2	8.1 ± 2	0.6 (-0.2 to 1.4)	0.17
	Hand grip strength %	99 ± 21	100.0 ± 18	-1.8 (-9.6 to 6.0)	0.64

<sup>&</sup>lt;sup>a</sup>Data in these rows are from a prior publication <sup>9</sup>; PA = posteroanterior.

## Do Malunions of Reduced Metaphyseal Both-Bone Forearm Fractures in Children Induce Worse Functional Results?

Malunions of reduced metaphyseal both-bone forearm fracture in children occurred more often in the Casting group than the K-wire group at short-term follow-up: 19% (13 of 67) versus 7% (4 of 61) with an odds ratio of 0.22 for K-wires (95% CI 0.06 to 0.80; p = 0.02). At minimum 5-year follow-up, there was a mean limitation of forearm rotation of 6°  $\pm$  16 in the Malunion group versus 5°  $\pm$  9° in the Acceptable alignment group, with a mean difference of 0.8 (95% CI -5° to 7°; p = 0.87). Angulation of the ulna in the sagittal plane was less in the Malunion group (1° [95% CI -0.8° to 3°]) than in the Acceptable alignment group (4° [95% CI 3° to 5°]), with a mean difference of -3° (95% CI -5 to -0.4°; p = 0.02). Patient-reported outcomes (QuickDASH and ABILHAND-kids), cosmetic appearances scores, and grip strength were not different (Table 3).

 Table 3. Radiographic and functional results (Malunion vs Acceptable alignment group)

			Acceptable		
		Malunion group	alignment group	Mean difference (95%	
		(n = 13)	(n = 115)	CI)	p value
Radiographic outo	comes				
Consolidationa	Radius - PA	15° ± 7°	6° ± 4°	9.6° (4.0° to 15°)	< 0.001
	Radius - lateral	17° ± 6°	9° ± 8°	7.2° (1.5° to 13°)	0.01
	Ulna - PA	7° ± 5°	6° ± 4°	1.6° (-1.2° to 4.3°)	0.26
	Ulna - lateral	10° ± 7°	6° ± 5°	3.4°(-1.0° to 6.9°)	0.06
		(n = 11)	(n = 94)		
7-year follow-up	Radius - PA	5° ± 3°	5° ± 3°	-0.1° (-2.4° to 2.1°)	0.91
	Radius - lateral	4° ± 3°	4° ± 3°	0.3° (-1.7° to 2.3°)	0.76
	Ulna - PA	5° ± 3°	5° ± 3°	0.01° (-2.2° to 2.2°)	0.99
	Ulna - lateral	1° ± 2°	4° ± 4°	-2.8° (-5.2° to -0.4°)	0.02
Functional outcom	nes	(n = 11)	(n = 94)		
7-year follow-up	Limitation in	6° ± 16°	5° ± 9°	0.00 / 5.20 +0.000	0.87
	prosupination	0 110	5 19	0.8° (-5.2° to 6.9°)	0.87
	QuickDASH	$3.4 \pm 6$	$4.6 \pm 9$	-1.3 (-6.8 to 4.2)	0.64
	ABILHAND	41 ± 2	41 ± 2	0.01 (-1.0 to 1.1)	0.98
	Cosmetics (patient)	8.0 ± 2	8.3 ± 2	-0.2 (-1.5 to 1.1)	0.58
	Cosmetics (clinician)	8.6 ± 1	8.7 ± 2	0.2 (-1.0 to 1.4)	0.76
	Hand grip strength %	98 ± 15	99 ± 20	-1.0 (-14 to 12)	0.88

#### Which Factors Lead to Limited Forearm Rotation of More than 20°?

At minimum 5-year follow-up, two factors were associated with a clinically relevant limitation in forearm rotation of  $\geq$  20°: occurrence of a malunion after above-elbow casting (OR 5.2 [95% CI 1.0 to 27]; p = 0.045) and a refracture (OR 7.1 [95% CI 1.4 to 37]; p = 0.02). Limitation in forearm rotation  $\geq$  20° was seen in the Malunion group in 27% (3 of 11) versus 7% (7 of 94) in the Acceptable alignment group. Also, this limitation was seen in 33% (3 of 9) of patients in whom a refracture occurred versus in 7% (7 of 96) of patients without a refracture (Table 4). Sex and age at trauma older than 10 years were not associated with a limitation in forearm rotation  $\geq$  20° at minimum 5-year follow-up during exploratory univariate logistic regression analysis (p values of 0.11 and 0.49, respectively).

Table 4. Multivariable logistic regression analysis

Subgroup	≥ 20° of limitation	Odds ratio (95% CI)	p-value
Malunion group	27% (3 of 11)	5.2 (1.0-27)	0.045
Nonmalunion group	7% (7 of 94)		
Refracture	33% (3 of 9)	7.1 (1.4-37)	0.02
No refracture	7% (7 of 96)		

Factors associated with limitation in forearm rotation of ≥20° at minimum 5-years follow-up.

#### DISCUSSION

#### **Background and Rationale**

Displaced metaphyseal both-bone forearm fractures in children, which are stable after closed reduction show high risk of re-displacement in a cast, which can cause malunion and limitation in forearm rotation <sup>9, 26</sup>. Re-displacement can be prevented by K-wire stabilization. To determine if K-wire stabilization is essential for all reduced metaphyseal both-bone forearm fractures in children or that such malunions will correct by growth, we reassessed ROM, patient-reported outcome measures, and radiographic parameters of patients included in our previous RCT after a minimum of 5-year follow-up.

#### Limitations

A key limitation is that we could not include enough patients to perform a powerful multivariable analysis including more potentially relevant factors, such as the direction of malunion angulation and degree of initial displacement, but also, we could not adequately control for patient's age and sex. Concerning direction of malunion angulation, Roberts et al. <sup>24</sup> demonstrated that radial deviation is more closely related to loss of forearm rotation than dorsal angulation. Zimmerman et al. 33 compared palmar versus dorsal displaced pediatric metaphyseal radius fractures and found no differences in remodeling capacity, but they did find a higher restriction of supination in palmar displaced malunions. Furthermore, the degree of initial angulation at trauma may be predictive for redisplacement risk after 1 or 2 weeks. Initial angulation may predict the degree of fracture stability. Although in our study female sex and being older than 10 years at trauma were not associated with a clinically relevant limitation in forearm rotation (≥ 20°), we still cannot assume the findings will apply equally to both sexes at any age. Girls can be more skeletally advanced than boys with the same age, as the mean age for ossification of the physis differs between boys and girls (14.5 and 12.9 years, respectively), which results in less remodeling potential <sup>25</sup>. Greater remodeling potential is generally found in patients with more residual growth, a smaller distance to the most active growth plate, and fracture angulation in the sagittal plane <sup>16</sup>. Therefore, in clinical practice, one should be cautious to apply our results especially to nearly skeletally mature girls with severe (radial or volar) re-displacement. A second limitation is that although the RCT protocol stated to perform re-manipulation in case of a re-displacement, 13 of 30 re-displacements were left untreated. This introduced a treatment bias because there may have been factors influencing a surgeon to accept the re-displacement (for instance younger age), which could skew the impact of that redisplacement on the ultimate clinical result. This indicates that the criteria for reduction possibly were too stringent.

Furthermore, functional and radiologic assessments were not blinded and were performed by only one investigator. Blinded assessment was not possible because of the assessment of cosmetic appearance (including scars). The measurements of forearm rotation could also have inter- and intraobserver variations, thus our conclusions based on these measurements would be stronger if repeated measurements had been performed. Finally, below-elbow cast (compared with above-elbow cast) has been shown to be sufficient in treatment of distal forearm fractures in children, but this became apparent after initiation of our original RCT <sup>4, 11, 29</sup>.

## Does K-wire Stabilization of Reduced Metaphyseal Both-bone Forearm Fractures in Children Provide Better Forearm Rotation at Minimum 5-year Follow-up?

Although this RCT showed superior results of stabilization with K-wires in addition to an above-elbow cast after 7 months of follow-up 9, a minimum 5-year follow-up stabilization with K-wires did not provide better forearm rotation, radiographic parameters, or patientreported results. Therefore, children with a displaced metaphyseal both-bone forearm fractures can be treated with closed reduction and an above-elbow cast without K-wire fixation. Previously, one meta-analysis compared results of displaced distal radius fractures between children treated with an above-elbow cast versus K-wire fixation <sup>26</sup>. This metaanalysis included three RCTs <sup>9, 20, 21</sup>, one prospective cohort study <sup>15</sup>, and two retrospective cohort studies <sup>22, 28</sup>. In this meta-analysis, 76% (292 of 382) of included children had a bothbone forearm fracture. In the Casting group, the re-displacement proportion was 46% (90 of 197) patients versus 4% (7 of 185) in the K-wire group (OR 0.07 [95% CI 0.03 to 0.15]). Complications other than re-displacement occurred more often in the K-wire group than in the Casting group (15.7% versus 3.6%). In contrast to the study by Colaris et al. 9, the studies by McLauchlan et al. <sup>20</sup> and Ozcan et al. <sup>22</sup> found no differences in functional results between the two treatment groups at 3 and 20 months of follow-up, respectively. Based on the combined results of these three studies, Sengab et al. <sup>26</sup> concluded that K-wire fixation does not result in better ROM but leads to a lower re-displacement proportion and fewer reinterventions. This is consistent with our findings. Future research, such as a metaanalysis or a large prospective observational study, is required to establish the influence of (skeletal) age, gender, and the severity and direction of malunion angulation of both the radius and ulna on clinical result. Currently, we await the results of the comparison of intervention and conservative treatment for angulated fractures of the distal forearm in children (AFIC) RCT by Adrian et al. 1, in which children (younger than 11 years of age) with displaced distal forearm fractures with up to 30° angulation are randomized between: cast immobilization versus closed reduction with or without additional K-wire fixation.

## Do Malunions of Reduced Metaphyseal Both-bone Forearm Fractures in Children Induce Worse Functional Results?

Malunions lead to a higher risk (27% versus 7%) of a clinically relevant limitation in forearm rotation ( $\geq$  20°) at minimum 5-year follow-up. Our results, however, show no differences in mean limitations between the two groups (Malunion versus Acceptable alignment group). This may seem contradictory, but it can be explained by the fact that most patients with a malunion (73%) still showed good forearm rotation at minimum 5-year follow-up, leading to a low mean limitation in forearm rotation of the whole malunion group. In clinical practice if fracture re-displacement occurs 1 or 2 weeks after the initial trauma, we advise to (based on sex, age and direction of angulation) consider re-manipulation and K-wire fixation promptly to decrease the risk of developing a persistent limitation in forearm rotation. Earlier, Colaris et al.  $^7$  showed that pediatric metaphyseal both-bone forearm malunions angulated  $\geq$  16° developed a clinically relevant limitation in forearm rotation in 60% after a mean follow-up of 7 months.

#### Which Factors Lead to Limited Forearm Rotation?

At minimum 5-year follow-up, factors associated with a clinically relevant limitation in forearm rotation were malunion after above-elbow casting and a refracture. A study performed by Zimmerman et al.  $^{32}$  revealed that children older than 10 years whose fractures healed with an angular deformity of more than 20° had the poorest long-term results, while in children younger than 10 years of age, angular deformity did not influence long-term results. The occurrence of a refracture was also associated with limited forearm rotation of  $\geq 20^\circ$ , possibly explained by repeated immobilization in a cast leading to soft tissue contractures  $^{10}$ . Refractures are eight times more likely to reoccur in diaphyseal fractures as in distal forearm fractures  $^5$ . Diaphyseal fractures behave vastly different to metaphyseal forearm fractures. In 1962, Hughston  $^{18}$  claimed that in diaphyseal fractures "growth will not correct angulation deformity as it does in metaphyseal fractures". Because of the relatively long distance between a diaphyseal fracture and the growth plates, only minimal correction of malalignment by growth can be expected.

#### **CONCLUSIONS**

At minimum 5-year follow-up in children with metaphyseal both-bone forearm fractures that were stable after closed reduction, we found no differences in forearm rotation between treatment with only an above-elbow cast and treatment with additional K-wire fixation. Re-displacement occurs more often if treated by an above-elbow cast alone. If fracture re-displacement is not treated promptly, a malunion may occur which is a risk factor for a clinically relevant limitation in forearm rotation at minimum 5-year follow-up. Children with a displaced metaphyseal both-bone forearm fracture can be treated with closed reduction and an above-elbow cast without additional K-wire fixation. The clinician should inform parents and patient about the high risk of fracture re-displacement, which, if left untreated, results in malunion with risk for forearm rotation limitations. Weekly radiographic monitoring is essential. If re-displacement occurs, re-manipulation and K-wire fixation should be considered based on sex, age and direction of angulation. Future research is needed to establish the influence of (skeletal) age, sex, severity of initial displacement and the direction of malunion angulation on clinical result.

#### Acknowledgments

We thank head of departments L. U. Biter MD, PhD, M. R. de Vries MD, PhD, Dr. C. P. van de Ven MD, PhD, and R. M. H. Wijnen MD, PhD, for their collaboration to make this research project possible at their departments. We thank Dr. N. M. C. Mathijssen MSc, PhD, for her scientific advice and support. Finally, we are grateful to all members of the administrative staff and outpatient departments of the four participating hospitals (Haga Hospital, Erasmus Medical Centre, Franciscus Hospital, and Reinier de Graaf Hospital).

#### REFERENCES

- Adrian M, Wachtlin D, Kronfeld K, Sommerfeldt D, Wessel LM. A comparison of intervention and conservative treatment for angulated fractures of the distal forearm in children (AFIC): study protocol for a randomized controlled trial. Trials. 2015;16:437.
- Arnould C, Penta M, Renders A, Thonnard JL. ABILHAND-Kids: a measure of manual ability in children with cerebral palsy. Neurology. 2004;63:1045-1052.
- Beaton DE, Wright JG, Katz JN, Upper Extremity Collaborative G. Development of the QuickDASH: comparison
  of three item-reduction approaches. J Bone Joint Surg Am. 2005;87:1038-1046.
- 4. Bohm ER, Bubbar V, Hing KY, Dzus A. Above and below-the-elbow plaster casts for distal forearm fractures in children: A randomized controlled trial. J Bone Joint Surg A. 2006;88:1-8.
- 5. Bould M, Bannister GC. Refractures of the radius and ulna in children. Injury. 1999;30:583-586.
- 6. Buffart LM, Roebroeck ME, Janssen WG, Hoekstra A, Hovius SE, Stam HJ. Comparison of instruments to assess hand function in children with radius deficiencies. J Hand Surg Am. 2007;32:531-540.
- Colaris J, Reijman M, Allema JH, et al. Angular malalignment as cause of limitation of forearm rotation: An
  analysis of prospectively collected data of both-bone forearm fractures in children. Injury. 2014;45:955-959.
- 8. Colaris J, van der Linden M, Selles R, Coene N, Allema JH, Verhaar J. Pronation and supination after forearm fractures in children: Reliability of visual estimation and conventional goniometry measurement. Injury. 2010;41:643-646.
- Colaris JW, Allema JH, Biter LU, et al. Re-displacement of stable distal both-bone forearm fractures in children: a randomised controlled multicentre trial. Injury. 2013;44:498-503.
- 10. Colaris JW, Allema JH, Reijman M, et al. Which factors affect limitation of pronation/supination after forearm fractures in children? A prospective multicentre study. Injury. 2014;45:696-700.
- 11. Colaris JW, Biter LU, Allema JH, et al. Below-elbow cast for metaphyseal both-bone fractures of the distal forearm in children: A randomised multicentre study. Injury. 2012;43:1107-1111.
- Cruz Al, Jr., Kleiner JE, DeFroda SF, Gil JA, Daniels AH, Eberson CP. Increasing rates of surgical treatment for pediatric diaphyseal forearm fractures: a National Database Study from 2000 to 2012. J Child Orthop. 2017;11:201-209.
- Delgado DA, Lambert BS, Boutris N, et al. Validation of digital visual analog scale pain scoring with a traditional paper-based visual analog scale in adults. J Am Acad Orthop Surg Glob Res Rev. 2018;2:e088.
- 14. Eismann EA, Little KJ, Kunkel ST, Cornwall R. Clinical research fails to support more aggressive management of pediatric upper extremity fractures. J Bone Joint Surg Am. 2013;95:1345-1350.
- 15. Gibbons CLMH, Woods DA, Pailthorpe C, Carr AJ, Worlock P. The management of isolated distal radius fractures in children. J Pediatr Orthop. 1994;14:207-210.
- 16. Hang JR, Hutchinson AF, Hau RC. Risk factors associated with loss of position after closed reduction of distal radial fractures in children. J Pediatr Orthop. 2011;31:501-506.
- 17. Hansen BA, Greiff J, Bergmann F. Fractures of the tibia in children. Acta Orthop Scand. 1976;47:448-453.
- 18. Hughston JC. Fractures of the forearm in children. J Bone Joint Surg. 1962;44:1678-1693.
- 19. Jeroense KTV, America T, Witbreuk MMEH, Van DS. Malunion of distal radius fractures in children: Remodeling speed in 33 children with angular malunions of â%¥ 15 degrees. Acta Orthop. 2015;86:233-237.

- McLauchlan GJ, Cowan B, Annan IH, Robb JE. Management of completely displaced metaphyseal fractures of the distal radius in children. A prospective, randomised controlled trial. J Bone Joint Surg Br. 2002;84:413-7.
- 21. Miller BS, Taylor B, Widmann RF, Bae DS, Snyder BD, Waters PM. Cast immobilization versus percutaneous pin fixation of displaced distal radius fractures in children: A prospective, randomized study. J Pediatr Orthop. 2005;25:490-494.
- 22. Ozcan M, Memisoglu S, Copuroglu C, Saridogan K. Percutaneous Kirschner wire fixation in distal radius metaphyseal fractures in children: Does it change the overall outcome? Hippokratia. 2010;14:265-270.
- 23. Ploegmakers JJW, Verheyen CCPM. Acceptance of angulation in the non-operative treatment of pediatric forearm fractures. J Pediatr Orthop Part B. 2006;15:428-432.
- 24. Roberts JA. Angulation of the radius in children's fractures. J Bone Joint Surg Br. 1986;68:751-754.
- 25. Roth KC, Denk K, Colaris JW, Jaarsma RL. Think twice before re-manipulating distal metaphyseal forearm fractures in children. Arch Orthop Trauma Surg. 2014;134:1699-1707.
- 26. Sengab A, Krijnen P, Schipper IB. Displaced distal radius fractures in children, cast alone vs additional K-wire fixation: a meta-analysis. Eur J Trauma Emerg Surg. 2019;45:1003-1011.
- 27. van der Sluijs JA, Bron JL. Malunion of the distal radius in children: accurate prediction of the expected remodeling. J Child Orthop. 2016;10:235-240.
- 28. Van Egmond PW, Schipper IB, Van Luijt PA. Displaced distal forearm fractures in children with an indication for reduction under general anesthesia should be percutaneously fixated. Eur J Orthop Surg Traumatol. 2012;22:201-207.
- 29. Webb GR, Galpin RD, Armstrong DG. Comparison of short and long arm plaster casts for displaced fractures in the distal third of the forearm in children. J Bone Joint Surg Am. 2006;88:9-17.
- 30. Wilkins KE. Principles of fracture remodeling in children. Injury. 2005;36(Suppl 1):A3-S-A11.
- 31. Zamzam MM, Khoshhal KI. Displaced fracture of the distal radius in children: factors responsible for redisplacement after closed reduction. J Bone Joint Surg Br. 2005;87(6):841-843.
- 32. Zimmermann R, Gschwentner M, Kralinger F, Arora R, Gabl M, Pechlaner S. Long-term results following pediatric distal forearm fractures. Arch Orthop Trauma Surg. 2004;124:179-186.
- 33. Zimmermann R, Gschwentner M, Pechlaner S, Gabl M. Remodeling capacity and functional outcome of palmarly versus dorsally displaced pediatric radius fractures in the distal one-third. Arch Orthop Trauma Surg. 2004;124:42-48.

## PART II:

Diaphyseal forearm fractures in children

Long-term follow-up shows that early conversion to a below-elbow cast for reduced diaphyseal both-bone forearm fractures in children is safe

Only chapter headings pending publication

Linde Musters, Kasper Roth, Leon Diederix, Pim Edomskis, Joyce Benner, Max Reijman, Denise Eygendaal, Joost Colaris

Both-bone forearm fractures in children: the outcomes of a prospective cohort of 316 patients with a mean follow-up of 7 years.

Only chapter headings pending publication

Kasper Roth, Linde Musters, Leon Diederix, Pim Edomskis, Denise Eygendaal, Joost Colaris

### PART III:

Malunited forearm fractures in children

Factors determining outcome of corrective osteotomy for malunited pediatric forearm fractures: a systematic review and meta-analysis

J Hand Surg Eur Vol. 2017 Oct;42(8):810-816.

Kasper Roth, Monique Walenkamp, Rutger van Geenen, Max Reijman, Jan Verhaar, Joost Colaris

#### **ABSTRACT**

The aim of this study was to identify predictors of a superior functional outcome after corrective osteotomy for pediatric malunited radius and both-bone forearm fractures. We performed a systematic review and meta-analysis of individual participant data, searching databases up to 1 October 2016. Our primary outcome was the gain in prosupination seen after corrective osteotomy. Individual participant data of 11 cohort studies were included, concerning 71 participants with a median age of 11 years at trauma. Corrective osteotomy was performed after a median of 12 months after trauma, leading to a mean gain of 77° in pro-supination after a median follow-up of 29 months. Analysis of variance and multiple regression analysis revealed that predictors of superior functional outcome after corrective osteotomy are: an interval between trauma and corrective osteotomy of less than 1 year, an angular deformity of greater than 20° and the use of three-dimensional computer-assisted techniques.

Level of evidence: II.

#### INTRODUCTION

Displaced forearm fractures in children are commonly treated by closed reduction and cast immobilisation. This treatment carries the risk of re-displacement of the fracture in cast, resulting in malunion <sup>1</sup>. In general, young children with a malunion located close to the most active distal physis have the potential to remodel and have unrestricted function and a satisfactory cosmetic outcome. However, both-bone forearm fractures localized in the distal metaphysis have a high chance (60%) of developing a clinically relevant limitation of forearm rotation in case of more severe angular malalignment (greater than 16°), whereas children with diaphyseal both-bone forearm fractures had a moderate chance of limitation (13-33%) irrespective of the severity of the angular malalignment <sup>2</sup>. Unfortunately, severe malunions in older children have less potential for remodeling, which can result in disappointing clinical outcomes. Nevertheless, there is still no consensus on how much angular deformity is acceptable 3-5. Although malunions of forearm fractures in children are relatively uncommon, they have a tendency to result in persistent functional impairment <sup>6,7</sup>. For these children, a corrective osteotomy may be considered, but few papers have been published on the outcome of corrective osteotomy for malunited forearm fractures in children. Previous studies have found that corrective osteotomies performed in patients older than 10 years and a time from injury until osteotomy of more than one year showed less favorable results <sup>1,8,9</sup>. Other studies have indicated that the location and type of fracture, the level of pre-operative disability and use of three-dimensional computerassisted planning techniques may affect functional outcome after corrective osteotomy <sup>7,8,10</sup>. All previous studies have reported only small numbers of patients, limiting the reliability of the results. The aim of this study was to conduct a metaanalysis of individual participant data to provide the best available evidence on determinants of a superior functional outcome after corrective osteotomy for malunited radius or both-bone forearm fractures in children.

#### MATERIALS AND METHODS

We performed a meta-analysis of individual participant data (IPD), which we reported according to the Preferred Reporting Items for Systematic Reviews and Meta-Analysis of Individual Participant Data (PRISMA-IPD) statement <sup>11</sup>. Prior to starting the systematic search, we defined the research question, inclusion and exclusion criteria, treatment of interest and outcomes of interest. The protocol of this meta-analysis can be accessed on PROSPERO with trial registration number: PROSPERO CRD42015023964.

We included prospective and retrospective cohort studies containing data on functional outcomes (raw data published or supplied on request). Eligible participants were children with post-traumatic malunion of the radius or both forearm bones, who underwent a corrective osteotomy because of impairment in pronation and/or supination. Patients with an age at trauma of 16 years or younger; an age at corrective osteotomy of 18 years or younger; and an interval between trauma and corrective osteotomy of greater than 6 weeks, were included. We excluded participants with complex fractures (Monteggia, Galeazzi, intra-articular or open fractures) and those treated by callus osteoclasis. Our treatment of interest was corrective osteotomy, subdividing conventional corrective osteotomies using two-dimensional radiographic planning and three-dimensional computer-assisted corrective osteotomies. Our primary outcome of interest was the gain in forearm rotation measured at final followup after corrective osteotomy. Minimum follow-up required was six months after corrective osteotomy. Factors possibly influencing the gain in range of motion observed after corrective osteotomy were analyzed. Data were sought for the following variables: age at injury; age at osteotomy; time from trauma until osteotomy; level of malunion; single or both-bone fracture; degree of angular deformity; and the use of three-dimensional computer assisted techniques.

To identify all studies regarding the outcome after corrective osteotomy for post-traumatic malunions of the forearm in children, the following databases were searched: Medline, Embase, Web-of-Science, Scopus, Cinahl, Pubmed publisher, Cochrane and Google Scholar for articles published before March 21st, 2016. We repeated the search on the 1st of October 2016. The complete search strategy is described in Appendix 1. The search was limited to articles written in English, Dutch or German. Two reviewers (KCR and JWC) assessed the studies for relevance by initially reviewing the titles and abstracts and categorizing the papers in folders of relevancy within an EndNote library. All studies containing functional outcomes after corrective osteotomy of the radius or forearm were deemed potentially relevant. Next, the full manuscript was retrieved to determine appropriateness, by verifying if the studies met the inclusion and exclusion criteria. Any disagreements were resolved by consensus or

consultation of a third reviewer. The references of the retrieved studies were scanned to identify additional relevant publications missed by the initial search.

The included studies were evaluated for their methodological quality by two authors (KCR and MMJW) independently. The Methodological Index for Non-Randomized Studies score (MINORS) was utilized for quality assessment and is provided in Appendix  $2^{12}$ . Any disagreements were resolved by consensus or consultation of a third reviewer (JWC).

Individual participant data were extracted from the included studies. If data were unavailable, authors were contacted and raw data were requested. In additional data provided by authors, angular deformities were measured on original radiographs. These additional measurements were added to the data sheet. Intra-class correlation range was determined. Van Geenen et al. anonymously supplied radiographs of 19 eligible participants, in which we measured the angular deformities with an intra-class correlation range of 0.91-0.99 <sup>1</sup>. Walenkamp et al. also provided raw data, supplied in Appendix 3 <sup>13</sup>. Within the included studies, participants' raw data were screened and only participants meeting the inclusion criteria were included in our meta-analysis. Reasons for exclusion involved other indications for corrective osteotomy than deficit in range of motion; an age at trauma over 16 years of age and/or an age at osteotomy over 18 years of age. Data extraction was verified by the second reviewer. The available individual participant data were assembled and analyzed as if they were results from one study.

We performed one-way analysis of variance (ANOVA) with clinically relevant subgroups for each factor we investigated. Subgroups were created for: 1) Age at trauma (younger than 10 years versus 10 years and older); 2) Age at corrective osteotomy: (younger than 13 years versus 13 years and older); 3) Time from trauma until corrective osteotomy (within one year after trauma versus one year after trauma or more); 4) Level of malunion (in the proximal, middle or distal third); 5) Severity of angular deformity (under 20 degrees versus 20 degrees or more); 6) Type of corrective osteotomy (3-D computer assisted corrective osteotomy versus conventional corrective osteotomy using 2-D radiographic planning); and 7) Pre-operative complaint (predominant deficit in pronation versus predominant deficit in supination). Performing a corrective osteotomy within one year after trauma was defined as early management, whereas more than one year was defined as late management <sup>9</sup>. Subgroups dividing age at trauma were set at below or above 10 years in accordance with an earlier study <sup>1</sup>.

We set the cut-off for age at osteotomy at below or above 13 years of age, due to a mean time from trauma until osteotomy of 3 years in a previous study  $^1$ . Severity of angulation was subdivided at below or above 20 degrees, because in a cadaveric study, there was a statistically significant and functionally important loss of forearm rotation if angulation exceeded 20 degrees  $^{14}$ .

Next, multivariate regression analysis was performed to study the effect of the various factors on the gain in range of motion after corrective osteotomy, using a stepwise backward procedure. We reported medians and interquartile range (IQR) for non-parametric variables, and means and standard deviations (SD) for normally distributed variables. The 95% confidence intervals (CI) were calculated using the formula:  $\chi \pm 1.96$  ( $\sigma/Vn$ ), with  $\chi$  = mean; a confidence coefficient of 1.96 for a confidence level of 95%;  $\sigma$  = standard deviation of sample; (square root of) n = sample size. Statistical analyses were performed with Statistical Package for Social Sciences (SPSS). P values < 0.05 were considered statistically significant.

# **RESULTS**

Our search resulted in 1423 potentially eligible studies, of which 22 full text articles were analyzed for eligibility. 12 studies met the inclusion criteria <sup>1,7-9,13,15-21</sup>. Two studies by Meier et al. contained duplicate participants <sup>18,19</sup>. Therefore 11 studies with individual participant data were included in the IPD meta-analysis, shown in the flow diagram in Figure 1. Assessment of methodological quality the included studies is provided in Table 1.

**Table 1.** MINORS methodological quality

Study	Clear aim	Inclusion Patients	Collection data	Appropriate end points	Assessment end points	Follow up period	Loss to follow-up	Calculation study size	Total
Trousdale	1	2	0	2	0	2	1	0	8
Meier	2	2	0	2	0	2	2	0	10
Price	2	2	0	2	0	2	2	0	10
Van Geenen	1	2	0	2	0	2	2	0	10
Murase	2	2	2	2	1	2	2	0	13
Nagy	2	0	0	2	1	2	2	0	9
Chia	2	2	0	2	0	2	2	0	10
Miyake	2	2	0	2	1	2	1	0	10
Kataoka	2	2	0	2	1	2	2	0	11
Boeckers	1	2	0	2	0	1	2	0	8
Walenkamp	2	2	0	2	1	1	0	0	8

<sup>&</sup>lt;sup>†</sup> The items are scored 0 (not reported), 1 (reported but inadequate) or 2 (reported and adequate).

# Chapter 6

The included studies contained 158 participants who were treated for a symptomatic radius or both-bone forearm malunion by corrective osteotomy, of which 71 participants met the inclusion criteria. The participants fulfilling the eligibility criteria are reported in Table 2 with notes on the reasons for exclusion. The commonest reasons for exclusion were failure to match the inclusion criteria for age, or due to alternative indications for corrective osteotomy, such as a painful distal radio-ulnar joint, cosmetic appearance or a congenital deformity. Details on degree of radiographic angular deformity were provided in 49 out of 71 participants. Corrective osteotomies using three-dimensional computer-assisted techniques were performed in four out of 11 studies.

**Table 2.** Extraction of individual participant data

		Table 2	. LXII dCIIOII	or marviadar p	articipant data	
Year	Study	Eligible	Total	Design	Excluded	Reasons for
		participants	Participants		(participant number)	exclusion**
1995	Trousdale	14	27	Retrospective	3,6,10,14,15,19,21-27	Age, Other
2003	Meier (GER)	6	14	Retrospective	All but 4,8-11,14	Other, Age, TUO,
2006	Price	9	9	Retrospective	None	-
2007	van Geenen	17	21	Retrospective	6,12,20,21	TUO, FU, Age
2008	Murase*	4	22	Prospective	All but 5,8,9,14	Age
2008	Nagy	7	17	Retrospective	2,6,7, 11-17	Age, Other
2011	Chia	1	6	Retrospective	All but 4	Age
2012	Miyake*	9	20	Retrospective	1,4-7,13,15-18,20	Age
2013	Kataoka*	1	9	Retrospective	All but 5	Age at trauma
2014	Boeckers (GER)	1	5	Retrospective	All but 4	FU, TUO
2015	Walenkamp*	2	8	Retrospective	All but 4,8	Age, Other
2016	Current study	71	158	Meta-analysis	-	-

<sup>\* = 3-</sup>D computer assisted corrective osteotomy, GER = German.

A summary of characteristics and outcomes of the individual studies is presented in Table 3, with medians for age at trauma, time until osteotomy and duration of follow-up and mean functional and radiographic measurements. A full overview of extracted individual participant data is supplemented in Table S2 on pages 112 and 113.

<sup>\*\*</sup>Age = age at trauma above 16 and/or osteotomy above 18 years, TUO = time until osteotomy < 6w, FU = follow-up < 6m

**Table 3.** Study characteristics

Year	Study	Age at trauma	Years until osteotomy	Months follow-up	Angulation	Pre-op ROM	ROM at FU	Gain in ROM	Complications
1995	Trousdale	11	3	61	NR	78°	132°	53°	5
2003	Meier	11	1	13	NR	76°	159°	83°	1
2006	Price	7	1	22	31°	63°	165°	102°	2
2007	van Geenen	9	2	26	30°	34°	120°	86°	1
2008	Murase*	11	4	22	18°	51°	144°	93°	1
2008	Nagy	12	4	41	18°	86°	137°	51°	0
2011	Chia	14	1	42	20°	130°	175°	45°	0
2012	Miyake*	11	4	30	22°	57°	146°	90°	0
2013	Kataoka*	4	7	22	35°	70°	130°	60°	0
2014	Boeckers	13	0,1	7	NR	90°	180°	90°	0
2015	Walenkamp*	1	4	18	14°	103°	158°	55°	0
2016	Current study	11	1,0	29	25°	63°	140°	77°	10

<sup>\* = 3-</sup>D computer assisted corrective osteotomy, NR = Not Reported.

# **Characteristics of Individual Participant Data**

The majority of participants were male (61%). Fractures of both forearm bones were seen in 45 out of 71 participants (63%). The malunions were located in the proximal third in 15 participants (21%), the middle third in 44 (62%) and the distal third in 12 (17%). Included participants had a median age at trauma of 11 years (IQR 8 to 13). Median age at corrective osteotomy was 13 years (IQR 11 to 16). Median time from trauma until osteotomy was 12 months (IQR 6 to 48). Functional outcome at final follow-up was measured at a median time of 29 months (IQR 16 to 37) after corrective osteotomy. As pre-operative complaint, 20 predominately had a deficit in pronation, 34 predominately had a deficit in supination and 17 had a similar deficit in both proand supination. Corrective osteotomies using three-dimensional computer-assisted techniques were performed in 16 participants, whereas 55 participants underwent conventional corrective osteotomy using two-dimensional pre-operative planning with standard radiographs. There was a complication rate of 14%, which primarily consisted of superficial infection or transient dysesthesia of the radial sensory nerve. There were no major complications.

### Results of syntheses

Overall, there was a mean pre-operative forearm rotation of 63° (95% CI: 55° to 70°). At final follow-up, there was a mean forearm rotation of 140° (132° to 148°) indicating that corrective osteotomy provided a mean gain in forearm rotation of 77° (68° to 86°). Results of one-way analysis of variance (ANOVA) are presented in Table 4 showing comparisons of outcomes of clinically relevant subgroups with regards to our primary outcome, the gain in forearm rotation.

We found the following statistically significant differences during ANOVA: Children who underwent corrective osteotomy at an age younger than 13 years had a mean gain of 87° (74° to 101°) in forearm rotation, versus a mean gain of 68° (56° to 80°) in children aged 13 years and older (p = 0.031). Participants who underwent corrective osteotomy within one year after trauma gained 93° (80° to 106°) versus 61° (50° to 72°) in those who underwent osteotomy more than one year after trauma (p < 0.001). Participants who had an angular deformity of less than 20 degrees had a mean gain in forearm rotation after corrective osteotomy of 59° (45° to 74°) versus a mean gain of 97° (85° to 108°) in those with 20 degrees of angulation or more (p < 0.001).

ANOVA revealed that level of malunion was not statistically significantly associated with a higher gain in pro-supination. An additional Independent Sample's T-test was performed comparing malunions located in the middle third versus malunions located in the proximal and distal third, revealed a gain of respectively 84° (72° to 95°) vs. 66° (51° to 81°) in pro-supination (p = 0.057).

Multi-variate regression analysis revealed that a shorter time until osteotomy, a greater angular deformity and the use of three-dimensional computer assisted techniques were factors associated with a greater gain in forearm rotation (p-values are respectively 0.002; 0.044; and 0.042). The results of multiple regression analysis, including Beta values and standard errors, are presented in Table 5. There was an R square of 0.35.

**Table 4.** ANOVA: Effect of factors on gain in pro-supination.

Factor		N	Pre-op ROM (95% CI)	P =	ROM at FU (95% CI)	P =	Gain in ROM (95% CI)	P =	
Age at	<10 years	28	57° (46° to 69°)		132° (118° to 145°)		74° (58° to 90°)		
trauma	≥10 years	43	66° (57° to 77°)	0.23	145° (135° to 156°)	0.11	79° (67° to 90°)	0.64	
Age at	< 13 years	33	53° (42° to 65°)		141° (128° to 154°)		87° (74° to 101°)		
osteotomy	≥13 years	38	71° (62° to 81°)	0.013	139° (128° to 150°)	0.87	68° (56° to 80°)	0.031	
Time until	< 1 year	36	61° (50° to 73°)	0.50	154° (144° to 164°)	<0.00	93° (80° to 106°)	<0.00	
osteotomy	≥ 1 year	35	64° (55° to 74°)	0.69	125° (114° to 137°)	1	61° (50° to 72°)	1	
	Proximal	15	50° (32° to 68°)		113° (96° to 130°)		63° (43° to 84°)		
Location of malunion	Middle	44	63° (54° to 73°)	0.08	147° (137° to 157°)	0.003	84° (73° to 95°)	0.16	
maiumon	Distal	12	63° (55° to 70°)		146° (126° to 166°)		69° (43° to 95°)		
Boned	Single	26	67° (55° to 80°)	0.40	142° (129° to 155°)	0.55	75° (60° to 90°)	0.77	
malunited	Both-bone	45	60° (51° to 70°)	0.40	138° (128° to 149°)	0.66	78° (66° to 90°)	0.77	
A	<20°	18	70° (54° to 86°)	0.020	129° (109° to 149°)	0.00	59° (45° to 74°)	<0.00	
Angulation	≥20°	31	50° (38° to 61°)	0.030	146° (136° to 156°)	0.08	97° (85° to 108°)	1	
<del>-</del>	Conventional	55	63° (54° to 72°)	0.00	138° (128° to 148°)	0.40	75° (64° to 85°)	0.44	
Technique	3-D Assisted	16	62° (48° to 76°)	0.88	146° (129° to 162°)	0.43	84° (64° to 104°)	0.41	
0	Pro- deficit	34	65° (54° to 76°)	0.10	136° (123° to 149°)	0.74	71° (58° to 83°)	0.42	
Complaint	Sup- deficit	20	77° (64° to 90°)	0.18	139° (124° to 154°)	0.74	63° (45° to 80°)	0.42	
Total		71	63° (55° to 70°)		140° (132° to 148°)		77° (68° to 86°)		

ROM: range of motion; CI: confidence intervals; FU: follow-up; 3-D: three-dimensional.

Table 5. Multiple regression analysis

Table 5. Mil	iitibie regi	ession analysi	5
	L	Instandardized o	coefficients
Model	В	Std. Error	Significance
(Constant)	62.1	15.1	0.000
Months until osteotomy	-0.45	0.14	0.002
Angulation	0.95	0.46	0.044
3-D techniques	24.3	11.6	0.042

R square: 0.345, adjusted R square 0.302

# **DISCUSSION**

### Comparison to literature

In the literature, recommendations on indications for corrective osteotomy have been based on age and location of the malunion, severity of functional impairment and/or severity of angular deformity. Prommersberger et al. stated that in the case of functional disability, there is an indication for corrective osteotomy over the age over twelve in malunion of a fracture located in the distal third, and over the age of five in gross deformity of fractures to the midshaft of the forearm <sup>22</sup>. Others stated that an early corrective osteotomy is justified in patients with an established malunion with considerable functional impairment (pro-supination of less than 50-60% of normal)<sup>1</sup>. Price et al. recommended to perform corrective osteotomy in forearm shaft malunions with angulations of greater than 30 degrees as soon as possible; and to wait at least six months in malunions with angulations ranging from 20-30 degrees, because the greatest amount of remodeling occurs in the first six months <sup>21</sup>.

Previous studies have generally suggested that children gain more in range of motion (ROM) if corrective osteotomy is performed at a younger age. It is suggested that this is due to the potential for residual bone deformities to improve with additional skeletal growth <sup>1,7</sup>. In our IPD meta-analysis, ANOVA revealed that both a younger age at osteotomy and a shorter time until osteotomy were associated with a better functional outcome. Logically, there was an overlap between these two groups, because participants with a shorter time until osteotomy often had a younger age at osteotomy than participants with a longer time until osteotomy. However, multiple regression analysis, which simultaneously studies the relationship between multiple factors, revealed that a shorter time until osteotomy is associated with a higher functional outcome, and this achieved statistical significance. This was not the case with a younger age at osteotomy.

Previous studies also found that a longer time from trauma until osteotomy compromised functional gain, which was thought to be the result of secondary joint changes and soft-tissue contractures <sup>1,9</sup>. However, the presence of these soft-tissue contractures is yet to be proven. In a previous study, children who had a persisting deficit in pro-supination exceeding 40° at a follow-up beyond 6 months after fracture of both forearm bones underwent MRI analysis, which did not reveal contractures of the interosseous membrane <sup>23</sup>. The question remains whether the contractures did not exist, or whether they were not detectable on MRI. In our IPD meta-analysis, a shorter time until osteotomy was the most decisive factor in predicting a superior functional outcome, which does suggest a role of secondary joint changes and soft-tissue contractures.

One previous study analyzed the effect of location of the malunion and the outcome after corrective osteotomy and found no statistically significant effect <sup>1</sup>. In our IPD meta-analysis, we saw a moderate trend for the most favorable results after corrective osteotomies for malunions located in the middle third and the poorest results in proximal malunions; this did not achieve statistical significance (p = 0.057). Although a recent cadaveric study showed that dorsal tilt up to 30° did not lead to any significant restriction in forearm pro-supination <sup>24</sup>, most studies have shown that angular deformity plays an important role in the limitation of forearm rotation <sup>2,14,25-27</sup>. In our IPD meta-analysis greater pre-operative angulation was associated with superior functional outcomes after corrective osteotomy. Moreover, a previous study advocated that improvement in ROM was greater in those who predominately had a supination deficit as pre-operative complaint <sup>7</sup>. This was not supported by our IPD meta-analysis.

In a previous study, computer-assisted 3D planning was found to improve functional results in patients with symptomatic radius malunions <sup>13,28</sup>. In our meta-analysis, the use of 3-D computer-assisted techniques also had a statistically significant effect on functional outcome.

# Strengths and weaknesses

The main strength of this study is the access to individual participant data, which provided the opportunity to analyze a higher number of patients, resulting in several recommendations. A weakness of this meta-analysis is that the majority of the included studies were of retrospective nature. Furthermore, patient reported outcomes measures were not reported in the majority of included studies. Also, there were no control groups, so there is no possibility to compare functional outcomes with those who did not undergo a corrective osteotomy for their post-traumatic forearm malunion. Lastly, we included isolated radius fractures as well as fractures of both forearm bones in our IPD meta-analysis. However, we found no statistically significant difference in the gain of function after corrective osteotomy when comparing isolated radius and both-bone forearm fractures.

# CONCLUSIONS

This meta-analysis of individual participant data provides recommendations which can facilitate decision making when considering corrective osteotomy for malunited pediatric fractures of the radius or both forearm bones. Based on this meta-analysis, predictors of a superior functional outcome are: an interval between trauma and corrective osteotomy of less than one year; an angular deformity greater than 20 degrees; and the use of three-dimensional computer assisted techniques.

# SUPPLEMENTARY FIGURES AND TABLES

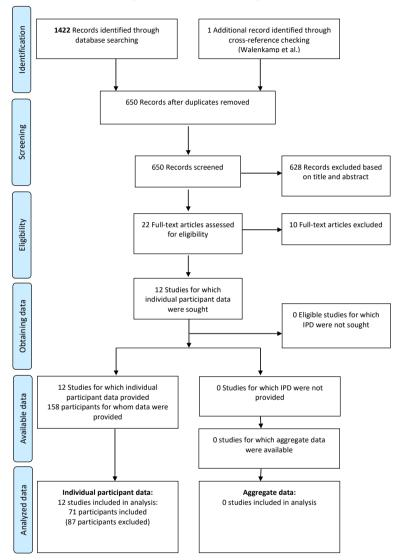

Figure \$1. PRISMA flow diagram

Chapter 6

Supplementary table S2: Overview of extracted individual participant data

Year Study  N Sex Sex Angulation Age trauma Age osteotomy Years until osteotomy Pre-op pronation Pre-op pronation Pre-op supination Pre-opsupination Pre-opsupination Pre-opsupination Complete Some Supination Pre-opsupination Pr	N N
1995 Trousdale 1 F Distal Y NR 13 13 0.7 35 72 30 102 85 85 170 68 N	N IN
1995 Trousdale 2 M Distal Y NR 16 17 1 180 20 75 95 60 70 130 35 N	Y N
1995 Trousdale 4 F Proximal N NR 12 13 0.4 19 20 90 110 45 85 130 20 N	N N
1995 Trousdale 5 M Middle Y NR 9 10 0.4 84 10 10 20 90 90 180 160 N	Y N
1995 Trousdale 7 F Proximal Y NR 16 17 1 34 65 15 80 85 85 170 90 N	N N
1995 Trousdale 8 M Distal N NR 13 13 0.2 31 15 30 45 85 70 155 110 N	N N
1995 Trousdale 9 F Middle N NR 16 17 0.7 49 75 40 115 75 75 150 35 N	Y N
1995 Trousdale 11 M Distal Y NR 8 10 2 15 90 0 90 85 40 125 35 N	N N
1995 Trousdale 12 M Distal Y NR 7 18 11 65 80 5 85 70 5 75 -10 N	Y N
1995 Trousdale 13 M Middle Y NR 11 13 2 14 0 85 85 90 90 180 95 N	N N
1995 Trousdale 16 M Proximal N NR 11 17 6 120 20 50 70 50 -5 45 -25 N	Y N
1995 Trousdale 17 M Proximal Y NR 6 12 6 80 45 0 45 60 35 95 50 N	N N
1995 Trousdale 18 M Proximal N NR 4 9 6 90 85 15 100 75 45 125 25 N	N N
1995 Trousdale 20 F Proximal Y NR 12 16 4 36 10 45 55 85 30 115 60 N	N N
2003 Meier 4 F Distal N NR 14 14 0.4 19 70 30 100 100 90 190 90 N	N N
2003 Meier 8 M Middle NR NR 5 6 0.8 12 50 30 80 45 70 115 35 N	N N
2003 Meier 9 F Middle NR NR 11 14 3 8 40 30 70 80 80 160 90 N	Y N
2003 Meier 10 F Middle NR NR 10 10 0.2 17 20 20 40 70 90 160 120 N	N N
2003 Meier 11 F Middle NR NR 10 12 2 6 0 90 90 90 70 160 70 N	N N
2003 Meier 14 M Middle NR NR 15 16 0.3 16 45 30 75 90 80 170 95 N	N N
	N N
	N N
	N N
	N N
	N N
	N N
	N N
	Y N
	Y N N Y
	N Y N Y
	N Y
	N T
	N Y
	N Y
	N Y
	N Y
	Y Y
	N Y
	N Y

Year	Study	Z	Sex	Fracture location	Both-bone fracture	Angulation	Age trauma	Age osteotomy	Years until osteotomy	Follow-up (months)	Pre-op pronation	Pre-op supination	Pre-operative ROM	Pronation at FU	Supination at FU	Pro-sup at FU	Gain in ROM	Use of 3-D technique	Complication	Supplied on request
2007	van Geenen	14	F	Proximal	Υ	45	8	8	0.3	26	20	20	40	60	80	140	100	N	N	Υ
2007	van Geenen	15	F	Proximal	Υ	23	8	8	0.7	22	20	10	30	60	80	140	110	Ν	Ν	Υ
2007	van Geenen	16	Μ	Middle	Υ	15	13	14	0.5	24	10	-10	0	10	10	20	20	Ν	Ν	Υ
2007	van Geenen	17	Μ	Proximal	Ν	20	12	13	2	21	0	45	45	60	80	140	95	Ν	Ν	Υ
2007	van Geenen	18	Μ	Distal	Υ	20	14	15	2	19	45	40	85	85	80	165	80	Ν	Ν	Υ
2007	van Geenen	19	F	Proximal	Υ	27	11	12	1	15	45	-45	0	80	20	100	100	Ν	Ν	Υ
2008	Nagy	1	F	Middle	Υ	15	12	18	7	119	15	75	90	70	80	150	60	Ν	Ν	Ν
2008	Nagy	3	Μ	Middle	Υ	20	14	16	2	12	10	75	85	60	80	140	55	Ν	Ν	Ν
2008	Nagy	4	F	Middle	Υ	16	13	14	0.9	6	5	90	95	50	90	140	45	Ν	Ν	Ν
2008	Nagy	5	F	Distal	Υ	16	15	16	2	37	40	60	100	65	50	115	15	Ν	Ν	Ν
2008	Nagy	8	Μ	Middle	Υ	16	14	18	4	46	70	0	70	60	90	150	80	Ν	Ν	Ν
2008	Nagy	9	Μ	Middle	Υ	30	11	13	2	18	90	10	100	80	90	170	70	Ν	Ν	Ν
2008	Nagy	10	Μ	Middle	Υ	10	7	18	11	46	60	0	60	25	70	95	35	Ν	Ν	Ν
2008	Murase	5	F	Middle	Υ	12	8	16	8	24	80	-30	50	80	10	90	40	Υ	Υ	Ν
2008	Murase	8	Μ	Middle	Υ	33	12	12	0.5	22	10	15	25	95	80	175	150	Υ	Ν	Ν
2008	Murase	9	Μ	Middle	Ν	22	13	14	0.8	23	60	-20	40	70	70	140	100	Υ	Ν	Ν
2008	Murase	14	Μ	Middle	Υ	6	11	18	7	14	80	10	90	90	80	170	80	Υ	Ν	Ν
2011	Chia	4	Μ	Proximal	Ν	20	14	16	1.3	42	65	65	130	90	85	175	45	Ν	Ν	Ν
2012	Miyake	2	Μ	Middle	Ν	22	12	13	0.8	24	60	-20	40	70	70	140	100	Υ	Ν	Ν
2012	Miyake	3	F	Middle	Υ	12	7	15	8	24	80	-30	50	80	0	80	30	Υ	Ν	Ν
2012	Miyake	8	Μ	Middle	Υ	33	11	12	0.4	24	10	15	25	80	95	175	150	Υ	Ν	Ν
2012	Miyake	9	Μ	Middle	Υ	16	13	18	6	33	70	20	90	70	90	160	70	Υ	Ν	Ν
2012	Miyake	10	Μ	Middle	Ν	14	16	16	0.7	48	60	10	70	70	80	150	80	Υ	Ν	Ν
2012	Miyake	11	F	Middle	Υ	13	11	16	5	37	60	0	60	90	90	180	120	Υ	Ν	Ν
2012	Miyake	12	Μ	Middle	Υ	23	13	17	4	24	0	45	45	70	90	160	115	Υ	Ν	Ν
2012	Miyake	14	Μ	Middle	Υ	27	10	11	8.0	32	60	0	60	80	80	160	100	Υ	Ν	Ν
2012	Miyake	19	F	Middle	Υ	35	3	11	8	28	90	-20	70	90	20	110	40	Υ	Ν	N
2013	Kataoka	5	F	Middle	Υ	35	4	11	7	22	90	-20	70	90	40	130	60	Υ	Ν	Ν
2014	Boeckers	4	Μ	Distal	Ν	NR	13	13	0.1	7	90	0	90	90	90	180	90	Ν	Ν	Ν
2015	Walenkamp	4	М	Middle	Υ	12	14	18	4	13	40	40	80	60	75	135	55	Υ	Ν	Υ
2015	Walenkamp	8	М	Middle	Υ	16	12	13	8.0	23	90	35	125	90	90	180	55	Υ	Ν	Υ

NR = Not reported, M = Male, F = Female, Y = Yes, N = No.

### **REFERENCES**

- 1. van Geenen RC, Besselaar PP. Outcome after corrective osteotomy for malunited fractures of the forearm sustained in childhood. J Bone Joint Surg Br. 2007, 89: 236-9.
- 2. Colaris J, Reijman M, Allema JH et al. Angular malalignment as cause of limitation of forearm rotation: An analysis of prospectively collected data of both-bone forearm fractures in children. Injury. 2014(a), 45: 955-9.
- 3. Hove LM, Brudvik C. Displaced pediatric fractures of the distal radius. Arch Orthop Trauma Surg. 2008, 128: 55-60
- 4. Ploegmakers JJ, Verheyen CC. Acceptance of angulation in the non-operative treatment of pediatric forearm fractures. J Pediatr Orthop B. 2006, 15: 428-32.
- 5. Roth KC, Denk K, Colaris JW, Jaarsma RL. Think twice before re-manipulating distal metaphyseal forearm fractures in children. Arch Orthop Trauma Surg. 2014, 134: 1699-707.
- 6. Fuller DJ, McCullough CJ. Malunited fractures of the forearm in children. J Bone Joint Surg Br. 1982, 64: 364-7.
- 7. Nagy L, Jankauskas L, Dumont CE. Correction of forearm malunion guided by the preoperative complaint. Clin Orthop Relat Res. 2008, 466: 1419-28.
- 8. Miyake J, Murase T, Oka K, Moritomo H, Sugamoto K, Yoshikawa H. Computer-assisted corrective osteotomy for malunited diaphyseal forearm fractures. J Bone Joint Surg Am. 2012, 94: e150.
- 9. Trousdale RT, Linscheid RL. Operative treatment of malunited fractures of the forearm. J Bone Joint Surg Am. 1995, 77: 894-902.
- Leong NL, Buijze GA, Fu EC, Stockmans F, Jupiter JB. Computer-assisted versus non-computer-assisted preoperative planning of corrective osteotomy for extra-articular distal radius malunions: A randomized controlled trial. BMC Musculoskelet Disord. 2010. 11: 282.
- 11. Stewart LA, Clarke M, Rovers M et al. Preferred reporting items for systematic review and meta-analyses of individual participant data: The prisma-ipd statement. JAMA. 2015, 313: 1657-65.
- 12. Slim K, Nini E, Forestier D, Kwiatkowski F, Panis Y, Chipponi J. Methodological index for non-randomized studies (minors): Development and validation of a new instrument. ANZ J Surg. 2003, 73: 712-6.
- 13. Walenkamp MM, de Muinck Keizer RJ, Dobbe JG, Streekstra GJ, Goslings JC, Kloen P, et al. Computer-assisted 3D planned corrective osteotomies in eight malunited radius fractures. Strategies Trauma Limb Reconstr. 2015;10(2):109-16.
- 14. Matthews LS, Kaufer H, Garver DF, Sonstegard DA. The effect on supination-pronation of angular malalignment of fractures of both bones of the forearm. J Bone Joint Surg Am. 1982, 64: 14-7.
- 15. Boeckers P, Gehrmann SV, Wild M, Schadel-Hopfner M, Windolf J. Early corrective osteotomy after secondary displaced distal radius fractures in children. Handchir Mikrochir Plast Chir. 2014, 46: 26-30.
- 16. Chia DS, Lim YJ, Chew WY. Corrective osteotomy in forearm fracture malunion improves functional outcome in adults. J Hand Surg Eur. 2011, 36: 102-6.
- 17. Kataoka T, Oka K, Miyake J, Omori S, Tanaka H, Murase T. 3-dimensional prebent plate fixation in corrective osteotomy of malunited upper extremity fractures using a real-sized plastic bone model prepared by preoperative computer simulation. J Hand Surg Am. 2013, 38: 909-19.

# Factors determining outcome after corrective osteotomy

- 18. Meier R, Prommersberger KJ, Lanz U. Surgical correction of malunited fractures of the forearm in children. Z Orthop Ihre Grenzgeb. 2003, 141: 328-35.
- 19. Meier R, Prommersberger KJ, van Griensven M, Lanz U. Surgical correction of deformities of the distal radius due to fractures in pediatric patients. Arch Orthop Trauma Surg. 2004, 124: 1-9.
- Murase T, Oka K, Moritomo H, Goto A, Yoshikawa H, Sugamoto K. Three-dimensional corrective osteotomy of malunited fractures of the upper extremity with use of a computer simulation system. J Bone Joint Surg Am.. 2008. 90: 2375-89.
- 21. Price CT, Knapp DR. Osteotomy for malunited forearm shaft fractures in children. J Pediatr Orthop. 2006, 26: 193-6.
- 22. Prommersberger KJ, Lanz U. Malunited fractures of the forearm during the growth period with special reference to the forearm longitudinal axis. Case reports. Handchir Mikrochir Plast Chir. 2000, 32: 250-9.
- 23. Colaris JW, Oei S, Reijman M, Holscher H, Allema JH, Verhaar JA. Three-dimensional imaging of children with severe limitation of pronation/supination after a both-bone forearm fracture. Arch Orthop Trauma Surg. 2014(b), 134: 333-41.
- 24. Bronstein A, Heaton D, Tencer AF, Trumble TE. Distal radius malunion and forearm rotation: A cadaveric study. J Wrist Surg. 2014, 3: 7-11.
- 25. Dumont CE, Thalmann R, Macy JC. The effect of rotational malunion of the radius and the ulna on supination and pronation. J Bone Joint Surg Br. 2002;84(7):1070-1074.
- 26. Sarmiento A, Ebramzadeh E, Brys D, Tarr R. Angular deformities and forearm function. J Orthop Res. 1992, 10: 121-33.
- 27. Tarr RR, Garfinkel AI, Sarmiento A. The effects of angular and rotational deformities of both bones of the forearm. An in vitro study. J Bone Joint Surg Am. 1984, 66: 65-70.
- 28. Vroemen JC, Dobbe JG, Strackee SD, Streekstra GJ. Positioning evaluation of corrective osteotomy for the malunited radius: 3-D CT versus 2-D radiographs. Orthopedics. 2013, 36: e193-9.

Chapter 7

# Outcomes of 3D corrective osteotomies for pediatric malunited diaphyseal both-bone forearm fractures

J Hand Surg Eur Vol. 2022 Feb;47(2):164-171.

Kasper Roth, Eline van Es, Gerald Kraan, Jan Verhaar, Filip Stockmans, Joost Colaris

# **ABSTRACT**

Closed treatment of pediatric diaphyseal forearm fractures carries the risk of redisplacement, which can lead to symptomatic malunions, as growth will not correct angulation deformity as it does in metaphyseal fractures. The purpose of this prospective cohort study was to evaluate the outcomes after 3D-planned corrective osteotomy with patient-specific surgical guides for pediatric malunited forearm fractures causing impaired pro-supination. Our primary outcome measure was the gain in pro-supination at 12 months follow-up. Fifteen patients with a mean age at trauma of 9.6 years and time until osteotomy of 5.9 years were included. Pre-operatively, patients displayed a mean pro-supination of 67° corresponding to 44% of contralateral. At final follow-up, this improved to 128°, achieving 85% of contralateral. Multivariate linear regression analysis revealed that predictors of greater functional gain after 3D corrective osteotomy are severe pre-operative impairment in pro-supination, shorter interval until 3D corrective osteotomy and greater angulation of the radius.

Level of evidence: IV

### INTRODUCTION

Diaphyseal forearm fractures account for 15% of pediatric fractures <sup>1</sup>. Closed reduction and cast immobilization continue to be a major treatment method, due to the great remodeling ability of pediatric fractures <sup>2</sup>. However, fracture re-displacement occurs in 34% of displaced diaphyseal forearm fractures in children <sup>3</sup>, leading to malunion and decreased forearm rotation <sup>4</sup>, which may need a corrective osteotomy <sup>5</sup>. Previously, a corrective osteotomy is indicated when pro-supination is less than 50-60% of the contralateral side <sup>5</sup>. Price and Knapp (2006) recommended performing corrective osteotomy in forearm shaft malunions with angulations greater than 30° as soon as possible, and to wait at least 6 months in malunions with angulations ranging from 20-30° <sup>7</sup>.

A corrective osteotomy is challenging, due to angular deformity of both radius and ulna in coronal, sagittal and axial planes <sup>8,9</sup>. 3D planned corrective osteotomy can aid in accurate correction of forearm malunions <sup>10</sup>. Using this method patient-specific drilling and cutting guides can be 3D printed to transfer the planned osteotomy plane to the patient's bony anatomy during surgery.

The purpose of this prospective cohort study was to evaluate the clinical outcomes after 3D-planned corrective osteotomy using patient-specific guides for malunited diaphyseal both-bone forearm fractures, sustained during childhood. Our main research questions were: what gain in forearm rotation can be achieved after 3D corrective osteotomy for pediatric malunited forearm fractures and which factors are associated with greater functional gain?

# **METHODS**

This prospective cohort study was performed at a tertiary referral hospital (Erasmus University Medical Center, Rotterdam, the Netherlands). Ethical approval for this study was obtained from the Medical Ethical Testing Committee (reference 52987.078.15). Written informed consent was obtained from all participants and their parents before the study. Our research protocol was registered in the National Trial Register (reference number 6324). This study was reported according to the guidelines by the STROBE statement <sup>11</sup>.

### **Participants**

Inclusion criteria were a forearm malunion after a diaphyseal both-bone forearm fracture, sustained during childhood (<18 years), resulting in impaired pro-supination (pronation or supination of <50°), with unsatisfactory improvement after conservative treatment and a minimum age of ten years. Diaphysis was defined as the segment of the bone between 20% and 80% of its entire length <sup>12</sup>. Exclusion criteria were a traumatic osseous deformity of the contralateral forearm and a congenital or developmental deformity of the contralateral or affected forearm (such as radial or ulnar longitudinal deficiency, radioulnar synostosis, congenital radial head dislocation and Madelung deformity) <sup>13</sup>. Authors differentiated between traumatic and congenital deformity by inquiring about the manifestation and evolution of the forearm complaints, presence of trauma in previous medical history and studying clinical and radiographic appearance of both forearms. Patients' demographics were collected at baseline: age at trauma, age at osteotomy, sex, side of malunion, dominant arm, occurrence of a re-fracture in previous medical history, previous (operative) treatment of forearm malunion.

# Pre-operative planning

In collaboration with Materialise (Materialise N.V., Leuven, Belgium) planning of the corrective osteotomy was performed according to the following steps: First, a CT scan of both forearms was obtained (0.7 mm slice thickness). Scans were performed with the patient prone with the shoulders in maximal abduction, elbows in maximal extension and forearms as close as possible to neutral (Superman position). A virtual model of the malunited forearm bones was superimposed on a mirrored version of the contralateral forearm bones. Next, the location and degree of deformity were determined. Virtual cutting planes to perform the osteotomy were selected to best match the contralateral side, whilst taking surgical approaches into account. Lastly, patient-specific drilling and cutting guides were 3D-printed and sterilized to be used during surgery (Figure 1). The drilling guides were designed with the rotational and angular correction built-in so that once the osteotomies are completed, the placement of screws determines the correction <sup>14</sup>. Also, real-sized models of the forearm bones of the pre-operative situation and planned correction were 3D-printed and used for orientation during surgery and, if needed, for bending of the plates (Figure 2).



Figure 1. 3D printed patient-specific drilling and cutting guides.

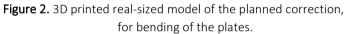

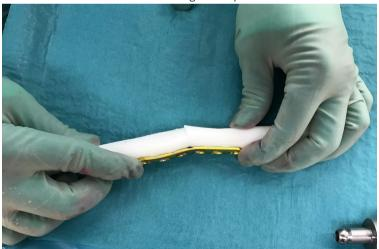

### Surgical approach

The radius was exposed using a volar Henry approach. Precise positioning of the patient-specific guides was realized by obtaining a wide exposure, searching for recognizable bony landmarks, comparing the intra-operative guide fitting with the 3D-printed bone models as reference, and use of fluoroscopy. The drilling guide was fixed to the radial shaft with 1.25 mm K-wires to direct correct positioning of the screw holes. The osteotomy cutting guide was then positioned using the same K-wires and the osteotomy cut was made using an oscillating saw. Next, the ulna was approached in the interval between the flexor and extensor carpi ulnaris and the planned ulnar osteotomy was performed in a similar manner (Figure 3A-3F). Subsequently, the planned correction was performed by positioning the bone segments in a manner that the previously drilled screw holes align. Internal fixation was accomplished using a 3.5 mm 6-holes locking compression plate (DePuy Synthes Products, Inc., Warsaw, IN, USA). Lastly, the correction and the plate osteosynthesis of the radius were performed in a likewise manner. No patient-specific plates were used. No bone grafts were used. After completing the osteosynthesis, range of motion and distal radio-ulnar joint (DRUJ) stability were tested.

If there was unsatisfactory pro-supination after corrective osteotomy, a radio-ulnar osseous impingement was excluded and a further release of the interosseous membrane (IOM) could be performed. The IOM was routinely partially released at the level of the osteotomies: the extent of the partial release was the required release that allows the patient-specific drilling and cutting guides to fit around the radius and ulna. If there was persistent impairment in pronation or supination, respectively the dorsal or volar DRUJ capsule could be released. Kleinman et al. previously stated that a predictable loss of forearm supination will result from posttraumatic contracture of the oblique folds of the redundant volar capsule; pronation loss can result from similar pathology of the dorsal capsule <sup>15</sup>.

Volar DRUJ release was performed by a "silhouette" resection of the volar DRUJ capsule to eliminate pathological thickened tissue that prevents normal forearm rotation  $^{16}$ .

This was performed using a volar approach: After identifying the position of the triangular fibrocartilage complex by fluoroscopy, the DRUJ was approached through an interval between the ulnar neurovascular bundle and the flexor carpi ulnaris tendon; the neurovascular bundle was retracted radially; the volar radio-ulnar ligament was identified and protected with great care; and then a volar "silhouette" resection of the DRUJ capsule was performed to completely excise the thickened elements of the capsule itself while protecting the articular surfaces of the distal ulna and distal radius sigmoid notch from injury, as described by Kleinman et al <sup>15</sup>.

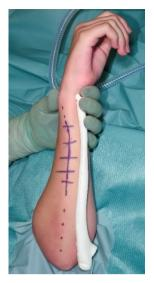

Figure 3A.

Real-sized model of
the pre-operative ulna
(for orientation)

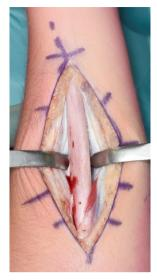

**Figure 3B.** Surgical approach of the ulna

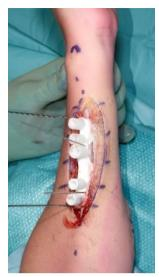

Figure 3C.

Positioning of the patientspecific drilling guide
(for screw positioning).

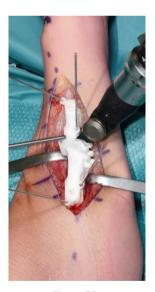

Figure 3D.

Positioning of patient-specific cutting guide

(for corrective osteotomy cut)

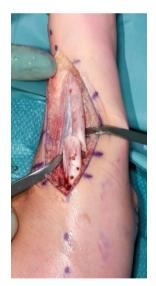

**Figure 3E**.
Corrective osteotomy of the ulna.

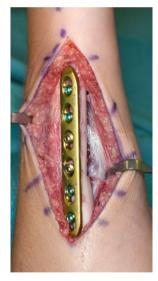

**Figure 3F**. Plate osteosynthesis of the ulna

### Post-operative management

Post-operative management was patient-specific. If full pro-supination was achieved peroperatively, patients received a pressure bandage post-operatively. If there was a supination deficit post-operatively, patients received a cast in maximum supination for two weeks and vice versa for pronation deficits. Afterwards, treatment was functional (with restrictions for lifting until radiographic consolidation). Patients underwent physiotherapy and were referred to a Physical medicine and rehabilitation physician. If full pro-supination was not achieved, dynamic bracing in pro- or supination (depending on the deficit) was used (Figure 4).

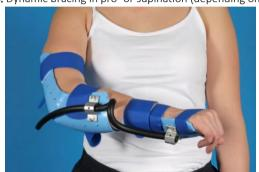

Figure 4. Dynamic bracing in pro- or supination (depending on deficit).

### Outcome measures

Our primary outcome was the gain in pro-supination at 12 months follow-up, measured with a universal goniometer, using the method as prescribed by the American Society of Hand Therapists <sup>17</sup>. We used a 180° protractor goniometer with two movable arms of 20 cm, constructed of clear, flexible plastic. One arm of the goniometer was lined up parallel to the upper arm of the patient, the other arm was placed parallel to the distal third of the forearm.

Our secondary outcomes were patient-reported outcome measures (PROMs): the QuickDASH questionnaire (11 items, range 0-100), patient-reported numerical rating scale (NRS) scores for pain and cosmetic appearance (range 0-10: higher score indicates more pain or poorer cosmetic appearance), maximal grip strength (best of three efforts) using a JAMAR-dynamometer (J.A. Preston Corporation, New York, NY, USA); and the occurrence of complications. Functional outcomes were measured by two non-blinded authors independently (E.E and J.C), two separate measurements (of pro-supination) were performed at each follow-up, and averages of both measurements were used. At final follow-up at 12 months after surgery, NRS score for treatment satisfaction was reported (range 1-5: higher score indicates more satisfaction). Outcomes were collected at baseline, 6 months and 12 months follow-up.

### Radiographic analysis

One author (KR) measured angular deformity of the radius and ulna in reference to the contralateral forearm using radiographs in the same forearm position. By superposition of the outlines of the affected and contralateral forearm bones, we determined the location of maximal deformity and angular deformity in both planes <sup>12</sup>. The maximum deformity angle (MDA) was calculated from two measurements of angular deformity - one on the anteroposterior and 1 on the lateral radiograph - which represented the true angular deformity <sup>18</sup>. Hereby, deformity was reported as one calculated finding: the true angulation, which increases the comparability of fracture characteristics <sup>12, 19</sup>. Radiographic angulation was re-measured in all cases by a different author (EE) to assess reproducibility.

### Statistics

Outcomes were tested for normality by using the Shapiro-Wilk normality test. We reported medians and interquartile range (IQR) for non-parametric variables and means and 95% confidence intervals (CI) for normally distributed variables. P-values <0.05 were considered statistically significant. Intra-class correlations were calculated to compare reliability of prosupination and radiographic angulation measurements between observers. Differences between the pre-operative and the post-operative ranges of motion, patient-reported outcomes, grip strength and NRS pain and cosmetic appearance scores were determined using the related samples Wilcoxon signed-rank test, due to the small sample size of 15 patients.

ANOVA was performed to assess the relationship between the gain in pro-supination after corrective osteotomy and clinically relevant factors. Subgroups were created for: age at trauma (<10 years vs. ≥10 years); time from trauma until corrective osteotomy (<1 year vs. ≥1 year); severity of angular deformity (<20° vs ≥20°); severe vs. moderate pre-operatively impaired pro-supination (<69° vs. ≥69°). Severely impaired pro-supination was defined as an arc of less than 69° of pro-supination, which was based on the necessary arc of 103° (SD 34°), reported by Sardelli et al, (2011) and subtracting one standard deviation, equaling 69° <sup>20</sup>. Early corrective osteotomy was defined as corrective osteotomy performed within one year after trauma. Next, multivariate linear regression analysis was performed to assess the effect of each factor on a continuous scale, while correcting for baseline pro-supination, as we assumed that baseline pro-supination would definitely influence outcome.

# **RESULTS**

15 participants with a malunited pediatric diaphyseal both-bone forearm fracture with symptomatic impairment in pro-supination were included between October 2016 and July 2018. All patients underwent 3D-planned corrective osteotomies of both radius and ulna. All surgeries were performed by two surgeons operating together (JC and FS). Patient demographics are presented in the supplementary Table S1.

**Table 1.** Association between factors and postoperative gain in pro-supination.

Factors	Number of patients	Gain in pro-supination (°)*	p -value
Age at trauma			
< 10 years	10	59 (48-70)	
10 years or more	5	48 (26-108)	0.53
Age at osteotomy			
< 13 years	6	71 (50-92)	
13 years or more	9	55 (38-72)	0.17
Time until osteotomy			
< 1 year	3	83 (13-152)	0.05
More than 1 year	12	56 (45-68)	0.06
Angulation of Radius			
< 20°	8	50 (36-64)	
20° or more	7	75 (57-93)	0.02
Angulation of Ulna			
< 20°	13	63 (49-77)	
20° or more	2	53 (15-91)	0.57
Pre-op pro-supination			
< 69°	8	70 (50-89)	0.14
69° or more	7	53 (37-68)	0.14

<sup>\*</sup>Gain in pro-supination data presented as mean (95% confidence interval)

Mean age of these patients at trauma of 9.6 years (range 4-17.6) and a mean interval between trauma and corrective osteotomy of 5.9 years (range 0.4-12.4). There was a mean age at osteotomy of 15.5 years (range 10.2-23.3). There was a mean pre-operative true radial angulation of 20° (range 11-31) and true ulnar angulation of 15° (range 6-27).

The interrater reproducibility of the radiological assessment showed an intra-class correlation of 0.78 (CI 0.34-0.93) for the radius and 0.90 (CI 0.71-0.97) for the ulna. Peroperatively, additional soft-tissue releases were performed in four out of 15 patients: there was persistent impairment in supination in patient 3, 4 and 15, who underwent an additional release of the volar DRUJ capsule; there was persistent impairment in pronation in patient 8, who underwent an additional further release of the interosseous membrane. There were no additional releases of the dorsal DRUJ capsule. We did not encounter instability of the distal radioulnar joint after corrective osteotomy requiring additional procedures.

Directly post-operatively, a cast in maximum pro- or supination was required in 10 patients: patient 2 and 8 received a cast in maximum pronation; patient 3, 4, 5, 9, 12, 13, 14 and 15 received a cast in maximum supination. After two weeks the cast was removed and patients received a dynamic removable split in maximum pro- or supination. From two to six weeks post-operatively, the dynamic splint was worn as much as possible and only removed for daily exercises from the physiotherapist. After six weeks the dynamic splint was used as a night splint, up to 3-6 months post-operatively, based on the function. In patients who did not receive a cast in maximum pro- or supination post-operatively (1, 6, 7 10 and 11), full pro-supination was not maintained and they too were treated by dynamic splinting. Patient 1 and 6 received a dynamic splint in maximum pronation, while patient 7, 10 and 11 received a dynamic splint which was alternatively used in maximum pro- and supination.

### Primary outcome

Pre-operatively, there was a mean pro-supination of 67° (CI 55°-78°) of the affected side. Contralaterally, there was a mean pro-supination of 153° (CI 148°-158°). Thus, the affected side had a mean pro-supination of 44% (CI 36%-51%) of the contralateral side pre-operatively. At 6 months follow-up there was a mean pro-supination of 118° (CI 105°-130°) resulting in a mean gain in pro-supination of 51° (CI 38°-64°), achieving 78% (CI 71%-85%) of the contralateral side. At 12 months follow-up there was a mean pro-supination of 128° (CI 118°-139°), resulting in a mean total gain of 62° (CI 50°-74°). Contralaterally, there was a mean pro-supination of 150° (CI 144°-155°) at 12 months follow-up, thus patients achieved 85% (CI 80%-91%) of contralateral range of motion. The data of individual patients are in supplementary Table S2.

# Predictors for greater functional gain

Multivariate linear regression analysis revealed that predictors of superior gain in prosupination at 12 months follow-up after 3D corrective osteotomy were: severe preoperative impairment in pro-supination (p=0.006), shorter time until corrective osteotomy (p=0.03) and substantial angular deformity of the radius (p=0.04) (Table 1).

### Secondary outcomes

3D corrective osteotomy provided a statistically significant and clinically relevant improvement of the quickDASH score from 32 (15-38) at baseline to 2 (0-11) at final follow-up (p=0.01) <sup>21</sup>. Differences in grip strength were not statistically significant (p=0.90). Excellent scores for patient satisfaction were reported: 10 out of 15 patients were very satisfied, 4 patients were satisfied; 1 patient was neutral and 0 patients were unsatisfied/very unsatisfied. Secondary outcomes are presented in Table 2.

Table 2. Secondary outcomes before surgery and at 6- and 12-month follow up.

		Post operat	ive (months)
Outcome measures	Preoperative	6	12
QuickDASH score	32 (15-38)	14 (11-15)	2 (0-11)
Grip strength (%)*	93 (84-103)	82 (66-98)	93 (88-98)
NRS pain score	3 (0.5-6.5)	0 (0-6)	0 (0-3)
NRS cosmetic score	5 (2-6.5)	5 (2-7)	5 (4-5)
NRS satisfaction score	-	-	5 (4-5)

Data presented as score (interquartile range) in all except for grip strength; grip strength data presented as percentage of the contralateral side (range).

QuickDASH: Disabilities of Arm, Shoulder and Hand score

NRS score (range 1-5: higher score indicates better cosmetics or more satisfaction)

### Complications

Ulnar plate removal was performed in one case. One patient had a delayed union. There was a transient neuropraxia of the superficial radial nerve in one patient.

# **DISCUSSION**

This study investigated the clinical outcomes after 3D-planned corrective osteotomy with patient-specific surgical guides for pediatric malunited forearm fractures causing impaired pro-supination. The results of this prospective study suggest that 3D corrective osteotomy for pediatric malunited forearm fractures is a good treatment option to achieve a satisfactory restoration of forearm rotation. Our patients in this study had a mean improvement in pro-supination from 67° (44% of contralateral) pre-operatively, to 128° (85% of contralateral) at 12 months follow-up. Hereby, a greater gain in pro-supination was seen if there was a shorter interval between trauma and corrective osteotomy, substantial angular deformity of the radius and severely impaired pro-supination. This confirmed the findings of a recent Individual Patient Data meta-analysis, which stated that the use of 3D computer-assisted techniques, a shorter interval between trauma until corrective osteotomy and severe angular deformity were factors associated with a greater gain in prosupination after corrective osteotomy for pediatric forearm malunions 5. Furthermore, in our series 3D corrective osteotomy provided a high patient satisfaction, a decrease in pain score and a clinically relevant improvement in the quickDASH, without the occurrence of any serious complication.

Previously, 3D corrective osteotomies for pediatric malunited both-bone forearm fractures due to symptomatic impairment in pro-supination have been described in seven studies with in total 34 <sup>8,9,17,21-24</sup>. Four out of seven studies were included in an individual participant data (IPD) meta-analysis <sup>5</sup> with a mean gain in pro-supination of 84° (from 62° to 146°) in 16 patients who underwent 3D corrective osteotomy. Afterwards, Byrne et al. (2017) reported a mean gain in pro-supination of 61°, from 115° to 176°, in five patients <sup>24</sup>. Bauer et al. (2017) performed 3D corrective osteotomies for post-traumatic pediatric forearm deformities with impaired pro-supination in 10 patients, leading to a gain in pro-supination of 53°, from 85° to 138° <sup>8</sup>. In the study by Oka et al. (2019) a mean gain in pro-supination of 47° was seen, from 115° to 162°, in three patients (patients 9-11) after 3D corrective osteotomy <sup>17</sup>.

In the meta-analysis, a greater gain in pro-supination was found if corrective osteotomy was performed within one year after trauma: a mean gain of 93° vs. 61° <sup>5</sup>. In our prospective study only three out of 15 participants underwent corrective osteotomy within one year after trauma and a greater gain in pro-supination was realized (83° vs. 56°). Based on our experience, few patients undergo corrective osteotomy within one year after trauma, as preferred treatment starts with conservative management, awaiting the effect of remodeling and/or physiotherapy. Therefore, an interval until osteotomy of up to two years could be considered as an early corrective osteotomy.

# Chapter 7

Furthermore, severe pre-operative limitation in pro-supination was a predictor for greater functional gain in this study. In accordance with this, additional subgroup analysis of the 71 patients in the meta-analysis (including 16 3D corrective osteotomies and 55 conventional corrective osteotomies) revealed that 35 patients underwent corrective osteotomy with a pre-operative pro-supination  $<69^{\circ}$  and displayed a mean gain of 97°, while 36 patients had a pre-operative pro-supination  $\ge69^{\circ}$  and displayed a mean gain of 57°  $^{5}$ .

Also, our current study showed that severe angular deformity of the radius was associated with greater gain in pro-supination after 3D corrective osteotomy. A clear relationship between forearm shaft malunion and significant impairment in pro-supination has already been established <sup>25</sup>. Previously, in two cadaveric studies, it was demonstrated that angular deformities of 10° resulted in minimum limitation of pro-supination, whereas 20° of angulation caused an important loss of pro-supination, especially in middle-third deformities <sup>26, 27</sup>.

The value of the conservative treatment of a pediatric forearm malunion is unclear. Until the effect and role of conservative treatment is clear, we recommend considering corrective osteotomy if there is unsatisfactory improvement after conservative treatment. The additional costs for the 3D planning, patient-specific cutting and drilling guides and 3D printed real-sized bones of the radius and ulna is approximately 4.000 euro per case.

This study has several limitations and strengths. There was a relatively small number of patients and the absence of a control group, which would ideally include patients in which a conventional corrective osteotomy using two-dimensional radiographic planning without patient-specific 3D printed surgical guides was performed. Also, investigators were not blinded for the side of the surgery during functional evaluation (due to visible scar). Another limitation of the study is that rotational deformity was not assessed. Nevertheless, this is the largest series of corrective osteotomies for pediatric malunited forearm fractures up to date.

# SUPPLEMENTARY TABLES

**Table S1.** Individual participant data (Demographics)

Patient	Age at	Time until			Hand		Previous	Angulation o	fAngulation
number	trauma	osteotomy	Sex	Side	Dominance	Re-fracture	treatment	Radius	of Ulna
1	7.1	12.8	F	R	R	Υ	С	17.0	19.8
2	9.7	9.8	F	R	R	Υ	С	23.9	12.0
3	7.6	6.0	М	L	R	Υ	0	14.3	6.0
4	5.0	9.6	F	L	R	Υ	С	10.6	26.4
5	8.2	3.4	М	L	L	N	С	22.8	15.6
6	9.7	0.9	F	L	R	N	С	26.2	27.1
7	17.6	0.4	М	L	R	N	С	20.4	19.4
8	14.0	8.6	М	L	L	Υ	0	18.2	13.4
9	10.7	9.3	F	L	L	N	С	31.1	12.0
10	13.7	0.7	М	L	R	Υ	С	30.9	18.6
11	4.0	6.2	М	R	R	Υ	С	22.2	11.4
12	7.4	4.7	М	L	L	Υ	0	15.6	6.3
13	12.1	11.2	F	R	R	Υ	СО	13.5	9.5
14	9.0	3.2	F	R	L	N	0	13.4	7.2
15	14.8	1.8	М	R	R	N	0	14.9	17.7
Average	9.6	5.9	-	-	-	-	-	19.7	14.8

R/L: Right/Left; F/M: Female/Male; Y/N: Yes/No, C/O: Conservative/Operative; CO: Corrective Osteotomy.

Age at trauma and time until osteotomy data presented as year. Angulation of radius and angulation of ulna in degrees

 Table S2. Individual participant data (Functional outcomes)

				Pro-	supinatio	n				
	Pr	e-operativ	'e		Pos	stopera	tive follow	-up (mont	:hs)	
					6			12	2	
Pt	Pro/sup	Contra- lateral	% of contra	Pro/sup	% of contra	Gain	Pro/sup	Contra- lateral	% of contra	Gain
1	43/18	65/78	42%	25/65	67%	30°	30/70	58/75	75%	40°
2	30/18	63/90	31%	20/80	67%	53°	38/75	58/83	80%	65°
3	64/3	70/74	47%	48/48	63%	28°	55/53	65/78	75%	41°
4	53/-4	66/80	34%	33/45	51%	29°	50/55	68/80	71%	56°
5	62/10	74/83	46%	60/65	79%	54°	65/75	70/85	90%	68°
6	23/63	63/90	56%	48/80	80%	43°	53/83	58/85	95%	50°
7	5/35	75/85	25%	63/80	89%	103°	55/85	65/85	93%	100°
8	25/53	75/78	51%	38/73	72%	33°	38/80	75/75	78%	40°
9	45/43	63/90	57%	58/90	97%	60°	58/88	60/88	98%	58°
10	43/25	72/100	39%	60/90	97%	83°	68/98	73/103	94%	98°
11	43/5	80/88	28%	39/60	76%	69°	73/98	78/83	103%	88°
12	55/15	60/83	49%	39/80	76%	48°	70/78	63/85	90%	78°
13	43/65	78/83	67%	50/63	91%	33°	65/85	80/83	91%	28°
14	65/20	65/83	58%	46/68	79%	38°	78/70	68/83	92%	48°
15	50/-15	60/85	24%	47/53	84%	95°	68/75	58/85	91%	70°
Avg	43/24	68/85	44%	45/69	78%	51°	57/78	66/84	85%	62°

Pro-supination: pronation/supination

Pronation/supination and gain data presented as degrees

### REFERENCES

- Cheng JC, Ng BK, Ying SY, Lam PK. A 10-year study of the changes in the pattern and treatment of 6,493 fractures. J Pediatr Orthop. 1999, 19: 344-50.
- 2. Yang JJ, Chang JH, Lin KY, Lin LC, Kuo CL. Redisplacement of diaphyseal fractures of the forearm after closed reduction in children: a retrospective analysis of risk factors. J Orthop Trauma. 2012, 26: 110-6.
- 3. Colaris JW, Allema JH, Biter LU, Reijman M, van de Ven CP, de Vries MR, Bloem RM, Kerver AJ, Verhaar JA. Conversion to below-elbow cast after 3 weeks is safe for diaphyseal both-bone forearm fractures in children. Acta Orthop. 2013, 84: 489-94.
- Colaris JW, Reijman M, Allema JH, de Vries M, Biter U, Bloem R, van de Ven C, Verhaar J. Angular malalignment as cause of limitation of forearm rotation: an analysis of prospectively collected data of bothbone forearm fractures in children. Injury. 2014, 45: 955-9.
- Roth KC, Walenkamp MMJ, van Geenen RCI, Reijman M, Verhaar JAN, Colaris JW. Factors determining outcome of corrective osteotomy for malunited pediatric forearm fractures: a systematic review and metaanalysis. J Hand Surg Eu. 2017, 42: 810-6.
- van Geenen RC, Besselaar PP. Outcome after corrective osteotomy for malunited fractures of the forearm sustained in childhood. J Bone Joint Surg Br. 2007, 89: 236-9.
- Price CT, Knapp DR. Osteotomy for malunited forearm shaft fractures in children. J Pediatr Orthop. 2006, 26: 193-6.
- Bauer AS, Storelli DAR, Sibbel SE, McCarroll HR, Lattanza LL. Preoperative computer simulation and patientspecific guides are safe and effective to correct forearm deformity in children. J Pediatr Orthop. 2017, 37: 504-10.
- 9. Walenkamp MM, de Muinck Keizer RJ, Dobbe JG, Streekstra GJ, Goslings JC, Kloen P, Strackee SD, Schep NW. Computer-assisted 3D planned corrective osteotomies in eight malunited radius fractures. Strategies Trauma Limb Reconstr. 2015, 10: 109-16.
- von Elm E, Altman DG, Egger M, Pocock SJ, Gøtzsche PC, Vandenbroucke JP; STROBE Initiative. The Strengthening the Reporting of Observational Studies in Epidemiology (STROBE) statement: guidelines for reporting observational studies. J Clin Epidemiol. 2008, 61: 344-9.
- 11. Nagy L, Jankauskas L, Dumont CE. Correction of forearm malunion guided by the preoperative complaint. Clin Orthop Relat Res. 2008, 466: 1419-28.
- 12. Winfeld MJ, Otero H. Radiographic assessment of congenital malformations of the upper extremity. Pediatr Radiol. 2016, 46: 1454-70.
- 13. Storelli DA, Bauer AS, Lattanza LL, McCarroll HR Jr. The use of computer-aided design and 3-dimensional models in the treatment of forearm malunions in children. Tech Hand Up Extrem Surg. 2015, 19: 23-6.
- 14. Kleinman WB, Graham TJ. The distal radioulnar joint capsule: clinical anatomy and role in posttraumatic limitation of forearm rotation. J Hand Surg Am. 1998, 23: 588-99.
- 15. Garcia-Elias M, Hagert E. Surgical approaches to the distal radioulnar joint. Hand Clin. 2010, 26: 477-83.
- 16. MacDermid J, Solomon G, Valdes K, American Society of Hand Therapists. Clinical assessment recommendations 3rd ed. Chicago, 2015: Chapter 6.
- 17. Oka K, Tanaka H, Okada K, Sahara W, Myoui A, Yamada T, Yamamoto M, Kurimoto S, Hirata H, Murase T. Three-dimensional corrective osteotomy for malunited fractures of the upper extremity using patient-

# Chapter 7

- matched instruments: a prospective, multicenter, open-label, single-arm trial. J Bone Joint Surg Am. 2019, 101: 710-21.
- 18. Roth KC, Denk K, Colaris JW, Jaarsma RL. Think twice before re-manipulating distal metaphyseal forearm fractures in children. Arch Orthop Trauma Surg. 2014, 134: 1699-707.
- 19. Sardelli M, Tashjian RZ, MacWilliams BA. Functional elbow range of motion for contemporary tasks. J Bone Joint Surg Am. 2011, 93: 471-7.
- Franchignoni F, Vercelli S, Giordano A, Sartorio F, Bravini E, Ferriero G. Minimal clinically important difference
  of the disabilities of the arm, shoulder and hand outcome measure (DASH) and its shortened version
  (QuickDASH). J Orthop Sports Phys Ther. 2014;44(1):30-39
- 21. Murase T, Oka K, Moritomo H, Goto A, Yoshikawa H, Sugamoto K. Three-dimensional corrective osteotomy of malunited fractures of the upper extremity with use of a computer simulation system. J Bone Joint Surg Am. 2008, 90: 2375-89.
- 22. Miyake J, Murase T, Oka K, Moritomo H, Sugamoto K, Yoshikawa H. Computer-assisted corrective osteotomy for malunited diaphyseal forearm fractures. J Bone Joint Surg Am. 2012, 94: e150.
- 23. Kataoka T, Oka K, Miyake J, Omori S, Tanaka H, Murase T. 3-Dimensional prebent plate fixation in corrective osteotomy of malunited upper extremity fractures using a real-sized plastic bone model prepared by preoperative computer simulation. J Hand Surg Am. 2013, 38: 909-19.
- 24. Byrne AM, Impelmans B, Bertrand V, Van Haver A, Verstreken F. Corrective osteotomy for malunited diaphyseal forearm fractures using preoperative 3-dimensional planning and patient-specific surgical guides and implants. J Hand Surg Am. 2017, 42: 836.e1-836.e12.
- 25. Bowman EN, Mehlman CT, Lindsell CJ, Tamai J. Nonoperative treatment of both-bone forearm shaft fractures in children: predictors of early radiographic failure. J Pediatr Orthop. 2011, 31: 23-32.
- 26. Matthews LS, Kaufer H, Garver DF, Sonstegard DA. The effect on supination-pronation of angular malalignment of fractures of both bones of the forearm. J Bone Joint Surg Am. 1982, 64:14-7.
- 27. Tarr RR, Garfinkel AI, Sarmiento A. The effects of angular and rotational deformities of both bones of the forearm. An in vitro study. J Bone Joint Surg Am. 1984, 66: 65-70.

Outcome of 3D corrective osteotomies

Chapter 8

# Accuracy of 3D corrective osteotomy for pediatric malunited both-bone forearm fractures

Children. 2023; 10(1):21

Kasper Roth, Eline van Es, Gerald Kraan, Denise Eygendaal, Joost Colaris, Filip Stockmans

# **ABSTRACT**

Re-displacement of a pediatric diaphyseal forearm fracture can lead to a malunion with symptomatic impairment in forearm rotation, which may require a corrective osteotomy. Corrective osteotomy with two-dimensional (2D) radiographic planning for malunited pediatric forearm fractures can be a complex procedure due to multiplanar deformities. Three-dimensional (3D) corrective osteotomy can aid the surgeon in planning and obtaining a more accurate correction and better forearm rotation. This prospective study aimed to assess the accuracy of correction after 3D corrective osteotomy for pediatric forearm malunion and if anatomic correction influences the functional outcome. Our primary outcome measures were the residual maximum deformity angle (MDA) and malrotation after 3D corrective osteotomy. Post-operative MDA > 5° or residual malrotation > 15° were defined as non-anatomic corrections. Our secondary outcome measure was the gain in prosupination. Between 2016–2018, fifteen patients underwent 3D corrective osteotomies for pediatric malunited diaphyseal both-bone fractures. Three-dimensional corrective osteotomies provided anatomic correction in 10 out of 15 patients. Anatomic corrections resulted in a greater gain in pro-supination than non-anatomic corrections: 70° versus 46° (p = 0.04, ANOVA). Residual malrotation of the radius was associated with inferior gain in pro-supination (p = 0.03, multi-variate linear regression). Three-dimensional corrective osteotomy for pediatric forearm malunion reliably provided an accurate correction, which led to a close-to-normal forearm rotation. Non-anatomic correction, especially residual malrotation of the radius, leads to inferior functional outcomes.

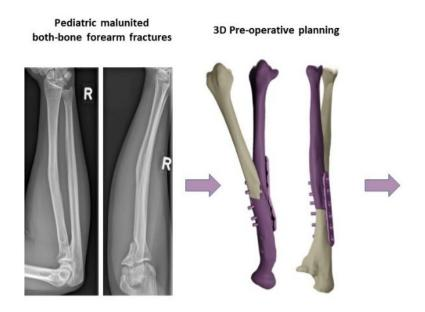

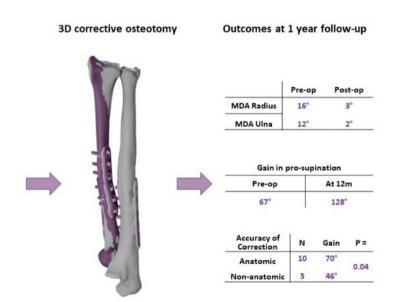

#### INTRODUCTION

In midshaft forearm fractures, growth will not remodel angular deformity as it does in distal fractures 1. Impairment in forearm rotation is a critical problem associated with malunions of the forearm bones <sup>2</sup>. Malunited diaphyseal forearm fractures in children leading to a severe restriction in pro-supination may require corrective osteotomies <sup>3</sup>. A conventional corrective osteotomy can be technically demanding due to the multiplanar deformity of both forearm bones 4. In a series by Miyake et al., one patient even had a rotational malunion of the radius of 136°, which is difficult to assess precisely using two-dimensional (2D) radiographic planning. Recent advancements in three-dimensional (3D) planning and 3D printing of patient-specific instruments (PSIs) can aid the surgeon in achieving a more accurate correction. Non-anatomic correction of the bony anatomy in malunions, especially of the upper extremity, may lead to inferior functional outcomes. Several authors have stated anatomically accurate correction during 3D corrective osteotomy is highly desirable to achieve a good outcome <sup>5,6</sup>. Few studies have tested this assumption nor have examined the effectiveness of 3D corrective osteotomy for pediatric malunited forearm fractures concerning the radiographic accuracy of the correction <sup>3,7</sup>. This prospective study aimed to assess the accuracy of correction after 3D corrective osteotomy for pediatric forearm malunion and if anatomic correction in-fluences the functional outcome.

#### MATERIAL AND METHODS

This study represents an additional analysis of the radiographic outcomes of a prospective cohort of patients whose clinical outcomes have been published previously <sup>8</sup>. Patients were eligible for enrollment if they met the following inclusion criteria: having a symptomatic forearm malunion after a diaphyseal both-bone forearm fracture sustained during childhood (<18 years), resulting in a limitation in pro-supination (pronation or supination of <50°), with unsatisfactory improvement after physiotherapy and a minimum age of 10 years at 3D corrective osteotomy. In addition, patients were excluded if they had an osseous deformity of the contralateral forearm. The pre-operative planning, surgical technique, and post-operative management of our 3D corrective osteotomies are described in our previous publication <sup>8</sup>. Planning of 3D corrective osteotomy and 3D printing of PSIs were performed at Materialise N.V., Leuven, Belgium in collaboration with our surgeons. An example of preand post-operative radiographs is provided in Figure 1.

Figure 1. Example of pre- and post-operative radiographs

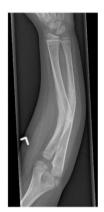

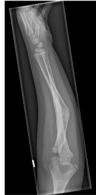

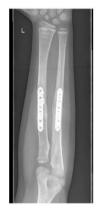

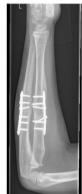

#### Outcome Measures

Our primary outcome measure was the radiographic accuracy of the achieved correction after 3D corrective osteotomy. To assess the accuracy of correction, we compared the 3D pre-operative plan with the one-year post-operative computed tomography (CT). The residual maximum deformity angle (MDA) and malrotation after 3D corrective osteotomy were used to describe the accuracy of correction. The MDA is calculated by combining the angular deformity on both the coronal and sagittal plane derived from CT, as described by Nagy et al., illustrated in Figure 2  $^{3,9}$ . Similar to the study by Byrne et al., we assessed how often angular deformities could be corrected to within 5° of contralateral by 3D corrective osteotomy. Residual MDA  $\geq$  5° was defined as a non-anatomic correction. Unlike for the lower extremity, which most authors recommend to correct a torsional deformity of  $\geq$ 15°  $^{101}$ , there are still no uniform cut-off values as to when a correction is indicated in post-traumatic rotational deformity of the forearm  $^{11}$ . In the current study, malrotation of the radius or ulna  $\geq$  15° was defined as a non-anatomic correction.

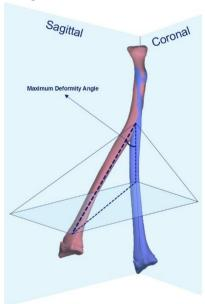

Figure 2. Maximum deformity angle

The maximal deformity angle (MDA) was calculated by combining the measurements of angular deformity in the coronal and sagittal plane according to the following formula:

$$MDA = \sqrt{tan^2(Coronal) + tan^2(Sagittal)}$$

Our secondary outcome measures were: functional gain in pro-supination and patient-reported outcome measures (PROMs): the QuickDASH questionnaire (11 items, range 0–100), numerical rating scale (NRS) scores for pain and appearance (range 0–10), and maximal grip strength using a JAMAR hand dynamometer (J.A. Preston Corporation, New York, NY, USA). Pro-supination was measured with a universal goniometer utilizing the method of the American Society of Hand Therapists <sup>12</sup>. Functional outcome was measured by two authors independently (E.E. and J.C.).

#### 3D Radiographic Assessment

Radiographic evaluation of the accuracy of the performed correction was per-formed by analyzing the 3D models of the pre- and post-operative forearm bones according to the following steps: using Mimics software (Mimics Research 25.0), seg-mentation is performed using a threshold-connected region growing algorithm that collects voxels that belong to the affected bone. Then, the forearm bones are extracted as separate 3D objects.

Next, 3-Matic software (3-Matic Research 17.0) was used to compare 3D models of the preoperative situation, planned correction, and post-operative result. First, analytic cylinders of the proximal and distal shafts of the radius and ulna are created to establish the axis of the proximal and distal parts of both bones in all three situations. Next, using a closest fit algorithm, the proximal ends of the radius and ulna of all three situations are aligned proximally. The axes of the proximal shaft proximal to the planned correction were used for the coordinate system, as this axis was alike in all three situations. Finally, the deviation between the distal segments in all three situations was measured to assess the degree of angular and rotational malalignment in the coronal, sagittal, and axial planes. The coordinate system of the radius was established as described by the International Society of Biomechanics (ISB) 2005 recommendations <sup>13</sup>. The maximum deformity angle (MDA) was calculated by combining the measurements of angular deformity in the coronal and sagittal planes, according to the Pythagorean theorem. MDA was calculated from the coronal and sagittal planes derived from CT instead of plain radiographs to increase the accuracy of the measurement be-cause the reliability of measurements from 2D images is hampered by over-projection <sup>14</sup>. Two authors measured radiographic outcomes independently (K.R. and E.E). Mean values of both assessors are presented.

#### 2.3. Statistical Analysis

p-values < 0.05 were considered statistically significant. The intraclass correlation coefficient (ICC) was measured to assess the inter-observer reliability of the radio-graphic measurements. One-way analysis of variance (ANOVA) was performed to study the relationship between an anatomic correction and functional outcomes (gain in prosupination and PROMs). Subsequently, multi-variate linear regression analysis was performed to investigate the relationship between the accuracy of correction (re-sidual MDA and malrotation of radius and ulna) and gain in pro-supination, both on a continuous scale.

**Table 1.** Radiographic outcomes: pre- and post-operative malalignment (°).

	Radius					Ulna										
	Pre-Operative			Final Follow-Up			Pre-Operative			Final Follow-Up						
Pt	Cor	Sag	MDA	Ax	Cor	Sag	MDA	RM	Cor	Sag	MDA	Ax	Cor	Sag	MDA	RM
1	3	14	14	-6	0	0	0	6	6	-5	7	32	-5	5	7	-12
2	9	22	23	24	0	0	1	-2	16	1	16	-1	1	0	1	15
3	-4	8	8	-11	-3	0	3	-9	8	-6	11	-4	1	0	1	-16
4	0	17	17	-26	11	7	13	-6	8	-20	21	11	1	-1	2	2
5	-2	22	23	-8	-1	0	1	14	9	-7	11	0	0	0	0	4
6	7	27	27	-31	0	-3	3	-3	8	-18	19	6	1	0	1	3
7	-11	0	11	-13	1	-1	1	-4	-7	19	20	3	0	1	1	-5
8	5	18	19	18	-1	-1	1	-8	11	2	11	-1	-1	0	1	3
9	0	16	16	1	-1	-1	2	10	6	-5	8	-7	0	-1	1	0
10	17	24	29	-4	0	-2	2	-5	1	-13	13	13	-1	-1	2	9
11	6	19	20	-12	3	3	5	0	3	-15	15	-4	0	0	0	0
12	1	11	11	49	-1	0	1	-1	5	-3	6	-3	-1	-4	4	5
13	9	4	10	15	-2	4	5	17	7	2	7	-20	0	2	2	0
14	-2	6	6	-5	1	1	1	-10	13	-1	13	-7	0	1	1	-1
15	-7	3	7	-17	2	0	2	-3	4	3	5	5	-2	-1	3	-6
Mean	8,1	14,0	16,1	15,9	1,8	1,7	2,6	6,6	7,4	8,0	12,2	7,7	1,0	1,2	1,7	5,5
SD	9,4	8,4	7,2	12,4	2,7	2,0	3,1	4,8	3,7	6,9	5,2	8,7	1,2	1,4	1,7	5,3

Cor = coronal; Sag = sagittal; Ax = axial. MDA = maximum deformity angle; RM = residual malrotation

Dorsal angulation = positive; volar = negative; radial = positive; ulnar = negative; axial malrotation in pronation

= positive; axial malrotation in supination = negative. Means are calculated based on absolute values

#### **RESULTS**

Between October 2016 and July 2018, 3D corrective osteotomies of both the radius and ulna were performed in fifteen patients due to pediatric malunited both-bone di-aphyseal forearm fractures. Patients had a mean age at trauma of 9.6 years, a mean time until 3D corrective osteotomy of 5.9 years, and a mean age at osteotomy of 15.5 years. There was a mean operating time of 138 min (SD 35) for the 3D corrective oste-otomies of the radius and ulna. In addition, four out of fifteen patients underwent an additional soft-tissue release. There were three minor complications: ulnar plate re-moval, delayed union, and transient neuropraxia of the superficial radial nerve. There were three minor complications: ulnar plate removal, delayed union, and transient neuropraxia of the superficial radial nerve.

#### **Primary Outcomes**

The pre- and post-operative malalignments of the radius and ulna are provided in Table 1. Anatomic correction was achieved in 10 out of 15 patients (25 out of 30 fore-arm bones) after 3D corrective osteotomy. Examples of an anatomic and a non-anatomic correction of the radius are supplied in Figures 3 and 4 (Case 1 and 4). Likewise, an example of residual malrotation of the radius is provided in Figure 5 (Case 13).

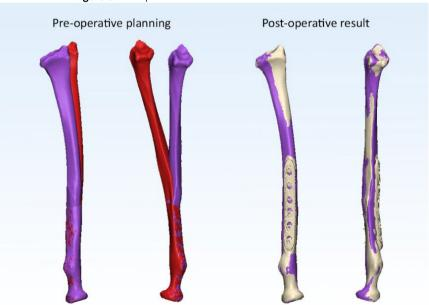

Figure 3. Example of an anatomic correction of the radius.

Red = Pre-operative situation; Purple = Planned correction, White = Achieved correction

Figure 4. Example of a non-anatomic correction of the radius.

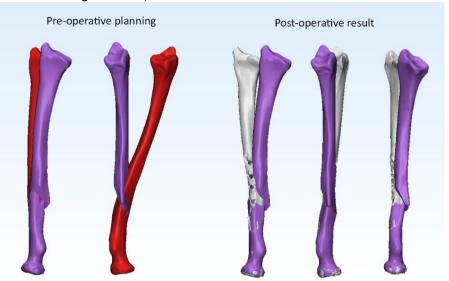

Residual Malalignment of 11° radially and 7° dorsally: a Maximum Deformity Angle (MDA) of 13°

Figure 5. Example of residual malrotation of the radius.

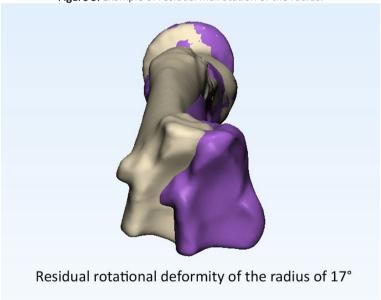

#### Is Anatomic Correction Associated with Greater Functional Outcomes?

Three dimensional corrective osteotomy provided a mean gain in pro-supination from 67° (44% of contralateral) pre-operatively to 128° (85% of contralateral), thus a mean total gain of 62°. The results of ANOVA are presented in Table 2. ANOVA revealed ten patients who achieved anatomic correction after 3D corrective osteotomies had significantly greater gains in pro-supination than those with non-anatomic corrections:  $70^{\circ}$  (95% CI:  $55-85^{\circ}$ ) versus  $46^{\circ}$  (95% CI:  $28-64^{\circ}$ ). Patient-reported outcome measures or grip strength measurements between anatomic and non-anatomic corrections showed no significant differences. Multi-variate linear regression analysis revealed residual malrotation of the radius was associated with inferior pro-supination (p = 0.026); the model is provided in Table 3.

In our radiographic assessment, the interrater reproducibility showed intra-class correlations of 0.996 (95% CI: 0.991–0.998) and 0.992 (0.984–0.996) for measurement of the MDA of the radius and ulna; 0.990 (0.979–0.995) and 0.971 (0.938–0.986) for rotational assessment of the radius and ulna.

Table 2. ANOVA

	Anatomic Correction (n = 10)	Non-anatomic Correction (n = 5)	ρ=
Pre-op pro-supination	67° (53–80°)	66° (36–97°)	0.97
Pro-supination at FU	136° (125–148°)	112° (95–129°)	0.01
Gain in pro-supination	70° (55–85°)	46° (28–85°)	0.04
Pre-op QUICKDASH	22 (13–30)	31 (19–43)	0.16
QUICKDASH at FU	13 (10–16)	17 (14–20)	0.07
Δ QUICKDASH	8 (0–17)	14 (2–26)	0.38
NRS pain score	1.1 (-0.5-2.7)	3.0 (-0.4-6.4)	0.18
NRS cosmetics	2.3 (0.5–4.2)	4.6 (1.3-8.0)	0.13
Grip strength (%)	94 (88–98)	90 (78–102)	0.41

Confidence interval of 95%presented as: (95%CI); FU: follow-up; NRS: numeric rating scale.

**Table 3.** Multi-variate linear regression.

	Unstandardized Coefficients					
Model	В	Std. Error	Significance			
(Constant)	79.0	8.4	<0.001			
Residual malrotation Radius	-2.6	1.1	0.026			

Dependent variable: gain in pro-supination.

#### **DISCUSSION**

This prospective study aimed to assess the accuracy of correction after 3D corrective osteotomy for pediatric forearm malunion and if anatomic correction influences the functional outcome. In this study, 3D-planned corrective osteotomies for pediatric malunited both-bone forearm fractures resulted in anatomic corrections in 10 out of 15 patients (25 out of 30 operated forearm bones). Patients with anatomic corrections had statistically significantly greater gains in pro-supination after 3D corrective osteotomies than non-anatomic corrections (70° versus 46°). Residual malrotation of the radius after 3D corrective osteotomy was associated with an inferior gain in forearm rotation.

Understanding the complex 3D deformities of both forearm bones in a malunited forearm fracture remains challenging. Therefore, a 3D corrective osteotomy is a promising technique. Recurrent patterns in forearm malunion are often seen. The supinator, pronator teres, and pronator quadratus muscles exert a pulling force upon fracture fragments, which can lead to angular deformity, malrotation, or narrowing of the in-terosseous space. In fractures located proximal to the pronator teres insertion, the proximal fragment supinates and flexes due to unopposed forces of the supinator and biceps brachii, whereas the distal fragment pronates due to the pronator quadratus and pronator teres. In contrast, in fractures located distal to the pronator teres insertion, the proximal fragment will not rotate as the supinator opposes the forces of the pronator teres and biceps brachii. The distal fragment will pronate and deviate towards the ulna due to the pronator quad-ratus <sup>4</sup>. Angular deformities of the radius and ulna lead to bony impingement or in-creased interosseous membrane (IOM) tension, which causes impairment in forearm rotation 15. In a cadaveric study, a dorsal angular deformity of 20° caused a limitation in pronation. Correspondingly, a volar angular deformity of 20° led to supination limitation. Lastly, angular deformity narrowing the interosseous space limited both pro- and supination <sup>16]</sup>. In 2018, Abe et al. stated a pronation limitation was found if there was bony impingement due to dorsal angulation of the radius (>8°) because the interosseous space is encroached during pronation <sup>17</sup>. A supination limitation was found if there was a tightness of the transverse central band (CB) due to valgus deformity of the ulna (>6°), which increases the interosseous space during supination.

Unfortunately, there is no published literature with CT-based accuracy assessment of conventional 2D planned corrective osteotomies with which to compare.

In 2008, Murase and colleagues reported the accuracy of 3D corrective osteotomy for malunited forearm fractures in 10 patients. The mean angle of deformity improved from 16° pre-operatively to 1° after surgery. The mean pro-supination improved from 79° to 155° post-operatively.

In 2012, Miyake et al. published the outcomes of 3D corrective osteotomies for malunited forearm fractures in 20 patients. The average radiographic deformity im-proved from 21° pre-operatively to 1° post-operatively. In addition, their forearm motion improved from 76° pre-operatively to 152° post-operatively.

In 2013, Kataoka et al. published the results of 3D corrective osteotomies with PSIs for malunited forearm fractures in four patients. They used standard plates, which were prebent to fit around 3D-printed, real-sized plastic bone models of the radius and ulna. They achieved an accuracy of correction with a mean error in all directions of <2° for both the radius and the ulna. Mean errors were greater in growing children, as longitudinal forearm growth was not considered. They achieved a mean gain in pro-supination from 106° pre-operatively to 158° post-operatively <sup>18</sup>.

In 2015, Bauer et al. performed 19 3D corrective osteotomies due to forearm deformity in children of which 15 were post-traumatic. In their study, maximum deformity angulation of the radius and ulna improved from 23° and 23° to 9° and 8°, respectively. Ten patients were operated on due to limited pro-supination, and a gain in pro-supination was seen from 85° to 138°.

In 2017, Byrne et al. published the outcomes of five patients who underwent 3D corrective osteotomies for malunited diaphyseal forearm fractures. Besides 3D-printed PSIs, they also used patient-specific plates. They found a mean error in the correction of 1.4° for the radius and 1.8° for the ulna. They aimed to correct angular deformities within 5° of the contralateral side and succeeded in 80% of cases. In addition, 3D corrective osteotomy improved mean pro-supination from 115° to 176°.

In 2019, Oka et al. performed 16 3D corrective osteotomies for malunited fractures of the upper extremity. They also used patient-matched plates. They achieved a correction to within  $5^{\circ}$  of contralateral in 15 of 16 patients after 3D corrective osteotomies. In their study, the mean difference between the planned correction and the achieved result was <1° in all three planes. In patients who were operated on due to limited pro-supination, a gain in prosupination was seen from  $115^{\circ}$  to  $162^{\circ}$ .

In our series, the 3D osteotomy to correct a pediatric forearm malunion provided a highly accurate correction comparable to the studies mentioned above. Anatomic corrections were associated with greater gains in pro-supination. Thus, a lesser gain in forearm rotation was seen if a greater residual angular or rotational deformity persisted after 3D corrective osteotomy. Besides the highly accurate correction and excel-lent functional outcomes, another potential advantage of 3D modeling and 3D printing is to improve the patient–doctor relationship by giving them insights into the deformity's complexity and the surgical procedure's goal <sup>19</sup>.

In our study, residual malrotation of the radius was associated with inferior pro-supination. Not restoring the natural radial bow may lead to bony impingement or too tight soft-tissue, which hinders the radius from swiveling around the ulna. In 1984, Tarr et al. claimed any torsional deformity of the radius leads to a loss of forearm rotation equal to the magnitude of the rotational malalignment but in the opposite direction  $^{16}$ . However, in a cadaveric study by Kasten et al., a rotational malalignment of the radius of 30° in pronation resulted in a supination deficit of only 14°. Similarly, a rotational malalignment of 30° in supination resulted in a pronation deficit of only 11°  $^{20}$ . Malrotation of the ulna is well tolerated since the ulna is a relatively straight bone. Thus, this leads to less restriction in forearm rotation than malrotation of the radius  $^{11,21}$ . A study by Tynan et al. created malrotations of the ulna of 30°, which led to a decrease in forearm rotation of less than  $20^{\circ}$   $^{21}$ .

In our study, there were a few cases with considerable residual malalignment or malrotation (Cases 1, 2, 3, 4, and 13). Although all patients were operated on by two experienced orthopedic hand surgeons operating together, four out of five non-anatomic corrections occurred in the first four operated patients. This suggests a considerable learning curve exists for 3D corrective osteotomy for diaphyseal both-bone forearm malunion. Therefore, a larger series is needed to detect if the surgical experience is a source of bias in the accuracy of a 3D corrective osteotomy. Oka et al. stated, "The simple surgical procedure is another advantage of the use of PMIs" <sup>3</sup>. However, we advocate there are still many possible challenges during surgery. For example, the absence of bony landmarks on the forearm bones and additional soft-tissue hindrance may impede the optimal guide position, which may result in un-der- or over-correction, as suggested by Jeuken et al. <sup>22</sup>.

We did not expect residual malalignment or malrotation. The drilling guides dictate screw placement proximal and distal of the planned osteotomy. They are designed with the correct amount of rotational and angular correction built in so once the osteotomies are completed, the placement of screws should provide the desired correction <sup>23</sup>.

Therefore, we investigated our outliers in more detail. There were no manufacturing issues. Three out of five non-anatomic corrections were malunions in the proximal diaphysis, suggesting a relation with a more complex surgical approach and more soft tissue hindering snug fit positioning of the surgical guides. Furthermore, the pre-operative plan for 3D corrective osteotomy does not consider the soft-tissue issues seen in post-traumatic forearm malunion. If there is a long interval between trauma and osteotomy in a growing child, soft-tissue contractures of the IOM, proximal and distal radioulnar joint capsule (DRUJ) can be seen <sup>5</sup>.

Previously, persisting deficits in pro-supination after corrective osteotomy in longstanding forearm malunions have been seen, regardless of full geometric restoration of bony anatomy <sup>2,24</sup>. The IPD meta-analysis results supported soft tissue contracture's role in a longstanding malunion <sup>25</sup>. A long interval between trauma and corrective osteotomy compromised the functional gain in pro-supination, which was confirmed in our previous publication <sup>8</sup>.

#### Limitations

This study has some limitations. First, there was no control group that underwent conventional corrective osteotomy using 2D radiographic planning without patient-specific 3D printed surgical guides. However, we find using only 2D radiographic planning for the correction of a 3D deformity unethical, as inferior results can unequivocally be expected. A previous meta-analysis showed the use of 3D computer-assisted techniques is a predictor of superior functional outcome after corrective osteotomy for a malunited pediatric forearm fracture <sup>25</sup>.

Additionally, we included a relatively small number of patients. However, severe limitation in forearm rotation due to a pediatric malunited both-bone forearm fracture fortunately occurs seldomly. Therefore, a corrective osteotomy is rarely indicated.

Another limitation is if 3D corrective osteotomy did not provide full pro-supination, additional IOM or DRUJ release was performed during surgery. Thus, post-operative outcomes were not solely determined by correcting the bony anatomy. In the previous studies, no additional soft-tissue releases were performed <sup>2,3,5,6,18,23</sup>. Yet, this surgical plan does reflect our clinical approach to treating a post-traumatic forearm rotation: correct the bony deformity first, then solve the soft-tissue problems.

Furthermore, the post-operative CT scan was obtained one year after surgery. Thus, in children with remaining growing potential, additional remodeling could occur. Eight out of fifteen patients were aged <15 years at the time of 3D corrective osteotomy.

Lastly, there were only a few outliers to investigate due to the overall high accuracy of the correction and excellent functional outcome after 3D corrective osteotomy. Therefore, perhaps there are other unknown predictors for an inferior outcome we have yet to identify. Larger series are needed.

#### CONCLUSIONS

Three-dimensional corrective osteotomy using patient-specific instruments results in an accurate correction of pediatric malunited forearm fractures. A close to normal prosupination was obtained in the majority of patients. Patients with an anatomic correction of the radius had better forearm rotation than non-anatomic corrections. Residual malrotation of the radius after a 3D corrective osteotomy is associated with an inferior outcome. Although PSIs simplify the operative procedure, a considerable learning curve still exists for 3D corrective osteotomy.

Desirable future research is a randomized controlled trial (RCT) comparing the outcomes after 3D-planned corrective osteotomy with or without PSIs because cost in-creases are substantially due to the 3D printing of PSIs. Future studies on 3D corrective osteotomy should provide patient-reported outcomes measures, functional outcomes, as well as radiographic outcomes on the accuracy of the achieved correction.

#### Acknowledgments

The authors thank Prof. dr. E.H.G Oei and the radiology department of Erasmus MC University for their involvement in this study (scanning protocols, discussion regarding study design).

#### **REFERENCES**

- Hughston, J.C. (1962). Fractures of the Forearm in Children. Journal of Bone and Joint Surgery, American Volume, 44, 1678-1693.
- Murase T, Oka K, Moritomo H, Goto A, Yoshikawa H, Sugamoto K. Three-dimensional corrective osteotomy
  of malunited fractures of the upper extremity with use of a computer simulation system. J Bone Joint Surg
  Am. 2008;90(11):2375-2389.
- Oka, K.; Tanaka, H.; Okada, K.; Sahara, W.; Myoui, A.; Yamada, T.; Yamamoto, M.; Kurimoto, S.; Hirata, H.; Murase, T. Three-Dimensional Corrective Osteotomy for Malunited Fractures of the Upper Extremity Using Patient-Matched Instruments: A Prospective, Multicenter, Open-Label, Single-Arm Trial. J. Bone Jt. Surg. Am. 2019, 101, 710–721.
- Jayakumar, P.; Jupiter, J.B. Reconstruction of malunited diaphyseal fractures of the forearm. Hand 2014, 9, 265–273.
- Miyake J, Murase T, Oka K, Moritomo H, Sugamoto K, Yoshikawa H. Computer-assisted corrective osteotomy for malunited diaphyseal forearm fractures. J Bone Joint Surg Am. 2012;94(20):e150
- 6. Kataoka, T.; Oka, K.; Murase, T. Rotational Corrective Osteotomy for Malunited Distal Diaphyseal Radius Fractures in Children and Adolescents. J. Hand Surg. 2017, 3, 286.e1–286.e8.
- Byrne, A.M.; Impelmans, B.; Bertrand, V.; Van Haver, A.; Verstreken, F. Corrective Osteotomy for Malunited Diaphyseal Forearm Fractures Using Preoperative 3-Dimensional Planning and Patient-Specific Surgical Guides and Implants. J. Hand Surg. 2017, 42, e836.e1–e836.e12.
- Roth, K.C.; van Es, E.M.; Kraan, G.A.; Verhaar, J.A.N.; Stockmans, F.; Colaris, J.W. Outcomes of 3-D corrective osteotomies for pediatric malunited both-bone forearm fractures. J. Hand Surg. Eur. Vol. 2021, 47, 164–171.
- 9. Nagy, L.; Jankauskas, L.; Dumont, C.E. Correction of forearm malunion guided by the preoperative complaint. Clin. Orthop. Relat Res. 2008, 466, 1419–1428.
- 10. Krettek, C.; Miclau, T.; Grun, O.; Schandelmaier, P.; Tscherne, H. Intraoperative control of axes, rotation and length in femoral and tibial fractures. Technical note. Injury 1998, 29 (Suppl. S3), C29–C39.
- 11. Blossey, R.D.; Krettek, C.; Liodakis, E. [Posttraumatic torsional deformities of the forearm: Methods of measurement and decision guidelines for correction]. Unfallchirurg 2018, 121, 206–215.
- 12. MacDermid, J.; Solomon, G.; Valdes, K.; American Society of Hand, T. Clinical Assessment Recommendations; 2015.
- 13. Wu, G.; van der Helm, F.C.; Veeger, H.E.; Makhsous, M.; Van Roy, P.; Anglin, C.; Nagels, J.; Karduna, A.R.; McQuade, K.; Wang, X.; et al. ISB recommendation on definitions of joint coordinate systems of various joints for the reporting of human joint motion--Part II: Shoulder, elbow, wrist and hand. J. Biomech. 2005, 38, 981–992.
- 14. Vroemen, J.C.; Dobbe, J.G.; Strackee, S.D.; Streekstra, G.J. Positioning evaluation of corrective osteotomy for the malunited radius: 3-D CT versus 2-D radiographs. Orthopedics 2013, 36, e193–e199.
- 15. Graham, T.J.; Fischer, T.J.; Hotchkiss, R.N.; Kleinman, W.B. Disorders of the forearm axis. Hand Clin. 1998, 14, 305–316.
- 16. Tarr, R.R.; Garfinkel, A.I.; Sarmiento, A. The effects of angular and rotational deformities of both bones of the forearm. An in vitro study. J. Bone Jt. Surg. Am. 1984, 66, 65–70.

- 17. Abe S, Murase T, Oka K, Shigi A, Tanaka H, Yoshikawa H. In Vivo Three-Dimensional Analysis of Malunited Forearm Diaphyseal Fractures with Forearm Rotational Restriction. J Bone Joint Surg Am. 2018;100(17):e113
- 18. Kataoka, T.; Oka, K.; Miyake, J.; Omori, S.; Tanaka, H.; Murase, T. 3-Dimensional prebent plate fixation in corrective osteotomy of malunited upper extremity fractures using a real-sized plastic bone model prepared by preoperative computer simulation. J. Hand Surg. Am. 2013, 38, 909–919.
- 19. Tevanov, I.; Liciu, E.; Chirila, M.; Dusca, A.; Ulici, A. The use of 3D printing in improving patient-doctor relationship and malpractice prevention. Rom. J. Leg. Med. 2017, 25, 279–282.
- 20. Kasten, P.; Krefft, M.; Hesselbach, J.; Weinberg, A.M. How does torsional deformity of the radial shaft influence the rotation of the forearm? A biomechanical study. J. Orthop. Trauma. 2003, 17, 57–60.
- 21. Tynan MC, Fornalski S, McMahon PJ, Utkan A, Green SA, Lee TQ. The effects of ulnar axial malalignment on supination and pronation. J Bone Joint Surg Am. 2000;82(12):1726-1731
- Jeuken, R.M.; Hendrickx, R.P.M.; Schotanus, M.G.M.; Jansen, E.J. Near-anatomical correction using a CT-guided technique of a forearm malunion in a 15-year-old girl: A case report including surgical technique.
   Orthop. Traumatol. Surg. Res. 2017, 103, 783–790.
- 23. Bauer, A.S.; Storelli, D.A.R.; Sibbel, S.E.; McCarroll, H.R.; Lattanza, L.L. Preoperative computer simulation and patient-specific guides are safe and effective to correct forearm deformity in children. J. Pediatr. Orthop. 2017, 37, 504–510.
- 24. Trousdale RT, Linscheid RL. Operative treatment of malunited fractures of the forearm. J Bone Joint Surg Am. 1995, 77: 894-902.
- Roth, K.C.; Walenkamp, M.M.J.; van Geenen, R.C.I.; Reijman, M.; Verhaar, J.A.N.; Colaris, J.W. Factors
  determining outcome of corrective osteotomy for malunited pediatric forearm fractures: A systematic
  review and meta-analysis. J. Hand Surg. Eur. Vol. 2017, 42, 810–816.

Accuracy of 3D corrective osteotomy

## PART IV: General discussion and summary

### General Discussion

#### PART I: Distal metaphyseal forearm fractures in children

#### What to do in case of re-displacement?

Treatment of displaced distal metaphyseal forearm fractures in children by closed reduction is not always successful. Re-displacement occurs in 46% of displaced distal radius fractures in children <sup>1</sup>. In the case of re-displacement, the clinician is often confronted with a treatment dilemma: whether to perform a re-manipulation (with or without K-wire fixation) or to accept re-displacement and trust in the correction by growth.

One of the factors affecting the decision whether or not to re-manipulate is the degree of angulation. However, the clinician only assesses the angular deformity of a fracture in two dimensions (based on the posteroanterior (PA) and lateral radiographs), while the deformity is 3D. Therefore, we recommend using the method Nagy et al. suggested, combining the measurements from the PA and lateral radiographs to calculate the true angular deformity <sup>2</sup>.

Not only the severity of angulation and remaining growth years but also surgeons', parents and child's preferences are taken into account in the decision-making process regarding whether to manipulate or not. Also, an early or late start to puberty can lead to considerable differences in skeletal maturity between a 12-year-old girl and a 12-year-old boy, but even so between two 12- year olds of the same gender. This matter should be considered during family decision-making to determine the best child-specific treatment.

Surprisingly, it does matter who treats the fracture because hand surgeons are 2.9 times more likely to recommend an operation on the same child with a distal radius fracture than pediatric orthopedic surgeons <sup>3</sup>.

In our studies a secondary intervention was not performed often despite protocols suggesting re-manipulating all fractures that failed to maintain the reduction parameters. This is because the treating surgeon may expect a correction of the malunion by growth, may be reluctant to burden the child again, or may find it difficult to accept the failure of the initial treatment. We have also seen that there is a higher threshold for the clinician to perform a secondary intervention than after initial injury in the following studies: in a study by Jordan et al., there was a re-displacement rate of 27%, although a second surgical intervention was only performed in 4.7% <sup>4</sup>. In the study by Colaris et al., a re-manipulation was performed in 19 out of 35 re-displacements (54%), with additional K-wiring in 7 (20%) <sup>5</sup>. In a study by Mazzini et al., there was a loss of reduction in 57 out of 161 (35%), but a remanipulation was performed in only 29 patients (51%), of which 22 had additional K-wiring (39%) <sup>6</sup>. In an RCT by McLaughlan et al., 14 out of 33 children with displaced distal radius fractures had re-displacement after closed reduction and casting. Still, only 7 out of 14 (50%) underwent a secondary procedure <sup>7</sup>.

In *Chapter 2*, we observed similar outcomes after re-angulated pediatric distal forearm fractures in patients who did or did not undergo re-manipulation. Therefore, we recommend to "Think twice before re-manipulating pediatric distal forearm fractures."

#### What degree of angulation is tolerable?

In 2006 Ploegmakers et al. published a relevant manuscript titled "Acceptance of angulation in the non-operative treatment of pediatric forearm fractures." They stated that although angulated pediatric forearm fractures are famous for their tendency for spontaneous correction by remodeling, they are still considered unpredictable by many <sup>8</sup>.

For distal metaphyseal forearm fractures, in 2005, Wilkins and O'Brien advised that dorsal angulations up to even 30°–35° will remodel satisfactorily in children who have at least five growing years left <sup>9</sup>. In 2008 Bae et al. recommended that 20° to 25° of dorso-volar angulation will remodel by growth in younger children <sup>10</sup>. In 2008 Hove et al. proposed the treatment guidelines that in children below 9 years, accept up to 20° of dorsal angulation, up to 10°–15° in children aged 9–13 years, and up to 5°–10° in children aged 13–15 <sup>11</sup>. In 2019, the Dutch "Children's Fractures" Guideline was published, which recommends performing a closed reduction in children aged 0-5 years if angulation exceeds 25°, in children aged 5-10 years if angulation exceeds 15°, and in children older than 10 years if angulation exceeds 10-15° <sup>12</sup>. Thus, recently treatment recommendations have become more strict.

In *Chapter 2*, we witnessed the excellent capacity of children to correct angular deformities during their growing years and deemed that current treatment guidelines are too strict. Tremendous remodeling is especially seen in children younger than 10 years old with distal forearm fractures close to the growth plate <sup>9</sup>.

Crawford et al. accepted overriding distal radius fractures (with 100% dorsal translation) in 51 children aged <10 years and saw excellent functional and radiographic outcomes in 100% of cases  $^{13}$ . In addition, the children's parents were very satisfied and indicated they would select the same treatment if given a chance to choose again.

Nonetheless, the parents of a young child can be very skeptical when a surgeon first proposes to accept a visible deformity of the forearm <sup>14</sup>. Family decision-making is critical, as parents feel responsible for the outcome of their child's injury. They worry about the consequences of making the wrong decision. Some parents initially prefer surgery to guarantee their child's arm would heal and be straight. For instance, Phelps et al. surveyed parents caring for a child with a displaced distal radius fracture. The mother of an 8-year-old child stated: "Having to potentially bring him back in at some stage to re-break and reset the bones or for him to have to go potentially for the rest of his life with a big bend in his forearm. I didn't feel I could make that decision for him because I don't know what impact that could have on him for the rest of his life." <sup>15</sup>.

For other parents, it makes sense that a child's bone would be able to heal itself. Therefore, it is essential to take the time to explain the remodeling of children's fractures and what kind of patient journey can be expected following either a conservative or an operative treatment strategy. More and more research is being performed to explore the parent's and child' experience of a fracture and their thoughts about the uncertainty regarding the optimal treatment <sup>15, 16</sup>.

Parents will also ask, "How long will it persist?" if there is a clinical deformity after cast removal  $^{17}$ . Jeroense et al. attempted to answer this question. They studied 33 malunions of distal radius fractures in children aged under 14 years with angulations over 15°. They found a mean remodeling speed of 2.5° per month  $^{18}$ . Likewise, in 2020 Lynch et al. studied the remodeling potential of pediatric distal radius fractures in the coronal plane and found a mean remodeling speed of 2.3° per month  $^{19}$ . They observed an impressive improvement in coronal angulation from 17° to 3° in 6 months in 36 patients. They even stated that: remanipulation is not indicated in children under 12 years of age where the maximum coronal angulation is <24 degrees  $^{19}$ . Thus far greater potential for remodeling can also be seen in coronal angulations than previously thought  $^{19}$ .

Zimmerman et al. studied the long-term outcomes of pediatric distal radius fractures. They found that in children <10 years, large displacement at the time of fracture consolidation did not influence the 10-year functional outcome  $^{20}$ . Zimmerman et al. also showed that the remodeling of volar angulation occurs just as well as in dorsal angulation  $^{21}$ . Per contra, malrotations will not remodel  $^{10}$ .

Finally, a recent publication in the JAMA by Orland et al. stated that distal radius fractures with 100% displacement and less than 20° angulation may still be treated without closed reduction in children younger than 10 years <sup>14</sup>. In a cross-sectional study of 258 children, 55% of all children aged <10 years who presented with a distal radius fracture underwent closed reduction with procedural sedation, of which 27% were considered potentially unnecessary. Children who underwent closed reduction spent significantly more time in the emergency department than those who did not: 4.2 hours versus 2.2 hours. Cost analysis revealed that closed reduction and manipulation using procedural sedation in the emergency department was eight times more expensive than casting alone <sup>14</sup>. Sedation of a child for a closed reduction of a forearm fracture is not without risk. Approximately 14% of these children experience side effects such as over-sedation, hallucinations, or vomiting <sup>22</sup>.

Thus, healing of a distal forearm fracture with some degree of displacement can thus be safely accepted in the expectance that remodeling will occur <sup>20</sup>.

Based on our results and the literature mentioned above, we would like to suggest the following recommendations for the acceptance of angulation in pediatric distal forearm fractures:

#### For distal forearm fractures in boys:

- <9 years, accept up to 30° angulation.
- 9-11 years, accept up to 20° angulation.
- 11-13 years, accept up to 15° angulation.
- 13-15 years, accept up to 10° angulation.
- ≥15 years, accept up to 5-10° angulation.

#### For distal forearm fractures in girls:

- <8 years, accept up to 30° angulation.</p>
- 8-10 years, accept up to 20° angulation.
- 10-12 years, accept up to 15° angulation.
- 12-14 years, accept up to 10° angulation.
- ≥14 years, accept up to 5-10° angulation.

Take into account that maximum angular deformity may occur in a plane other than the PA or lateral and can therefore be underestimated. To illustrate, a dorsal angulation of 20° with a radial angulation of 15° leads to a true angular deformity of 25°.

#### To K-wire or not to K-wire?

In 2013 Colaris et al. published an RCT which randomized children with a displaced distal metaphyseal both-bone forearm fracture to closed reduction with or without K-wire fixation <sup>23</sup>. This study recommended performing K-wire fixation since children treated without K-wire fixation had more re-displacements (45% vs. 8%) and more limitation in forearm rotation (14° vs. 7°) at short-term follow-up.

Afterward, in 2018 a meta-analysis was published on the same subject <sup>1</sup>. This meta-analysis included six studies with 382 participants <sup>7, 23-27</sup>. 76% of included children had a both-bone forearm fracture. K-wire fixation resulted in significantly better maintenance of the alignment of the fracture. There was a re-displacement rate of 46% in patients who did not receive K-wires versus 4% in patients with K-wire fixation. Functionally, a greater limitation of pro-supination was seen if treated without additional K-wires in one study <sup>23</sup>. In contrast, in two studies, there were no differences in functional outcomes between those treated with or without K-wires <sup>26, 27</sup>. Sengab et al. concluded that K-wires are suitable for preventing re-displacement but do not result in a better functional outcome than cast immobilization alone and are associated with more complications (15.7 versus 3.6%). They stated that more research is desired to identify those patients who will benefit most from K-wire fixation.

Earlier, Zamzam et al. tried to answer the question: Who will benefit most from K-wire fixation? They analyzed 183 children with a displaced distal radius fracture, where redisplacement occurred in 25% <sup>28</sup>. Fractures with complete displacement had an odds ratio of 25 of a re-displacement occurring. A perfect reduction did not prevent the redisplacement of fractures with complete displacement. They explained that the lack of a periosteal hinge might affect stability. Therefore, they recommended that pediatric fractures of the distal radius with complete displacement should be reduced under anesthesia and fixed by K-wires even when a satisfactory closed reduction has been achieved. Furthermore, both-bone forearm fractures were 23 times more likely to redisplace than isolated distal radius fractures in their series.

A recent series by van Delft et al. studied 200 consecutive patients with displaced distal metaphyseal forearm fractures. They stated that most metaphyseal forearm fractures could be treated with a very high success rate by closed reduction and casting alone in the emergency room <sup>29</sup>. However, complete initial displacement was again highly predictive of unsuccessful reduction. Thus, they recommended performing closed reduction with additional K-wire fixation in the operating room in children with unsuccessful reduction in the emergency room or complete initial displacement.

Thus, the goal of operative treatment is to prevent re-displacement. But is re-displacement a problem in a young child? Recently, there has been an increase in the operative management of fractures in children, although no long-term outcome studies show superior results after operative treatment <sup>30</sup>.

Therefore, we studied the long-term outcomes of children with a displaced metaphyseal both-bone forearm fracture, who were randomized to closed reduction with or without K-wire fixation in *Chapter 3*. Regarding the need for a reduction, the following treatment algorithm was used: a closed reduction was performed in pediatric both-bone forearm fractures with >15° of angulation in children aged <10 years or >10° of angulation in children aged 10-16 years. The criteria for re-manipulation were the same as those used for decision-making at the initial presentation. Although the RCT protocol stated that remanipulation should be performed for re-displacement, 13 of 30 re-displacements were left untreated. At long-term follow-up, overall excellent long-term outcomes were seen in all patients, irrespective of the use of additional K-wire fixation or the occurrence of a re-displacement. This indicates that the criteria for the reduction of distal metaphyseal fractures were too strict. Therefore, more angulation can be accepted, especially in young children.

Regarding the key question, *To K-wire or not to K-wire?*, we concluded that most children with displaced metaphyseal both-bone forearm fractures can be treated by a closed reduction in the emergency room without additional K-wire fixation under procedural sedation or local anesthesia. However, if closed reduction is performed in the operating room, for instance, due to complete initial displacement, we recommend performing additional K-wire fixation. If closed reduction without K-wires is performed in the emergency room, the clinician should inform parents and the patient about the risk of fracture re-displacement. This can result in a malunion with functional impairment. Weekly radiographic monitoring is recommended to detect re-displacement. If re-displacement occurs and insufficient remaining remodeling potential is expected, a re-manipulation with additional K-wire fixation should be considered.

#### Future research

In future research, we do not recommend using an above-elbow cast to treat distal metaphyseal forearm fractures. Below-elbow cast is sufficient for the treatment of distal forearm fractures in children <sup>31, 32</sup>.

A model which can predict the degree of remodeling based on clinical factors (age, gender), and radiographic factors (location of fracture, degree and direction of angular deformity, translation, rotation) would be ideal for aiding in clinical decision-making when treating a child with a displaced forearm fracture in the emergency department.

The desirable trials we have all been waiting for are already being performed. The Angulated Fractures in Children (AFIC) trial by Adrian et al. <sup>33</sup> randomizes children younger than 11 years of age with displaced distal forearm fractures with up to 30° angulation between cast immobilization without any reduction versus closed reduction with additional K-wire fixation. The Children's Radius Acute Fracture Fixation (CRAFFT) trial includes children aged 4-10 years with severely displaced wrist fractures and randomizes between surgical reduction and non-surgical casting. Likewise, Garcia-Rueda et al. are performing a similar trial <sup>34</sup>.

Lastly, if K-wire fixation is performed, we wonder if fixation by 1 K-wire leads to similar outcomes as fixation by 2 K-wires.

#### PART II: Diaphyseal forearm fractures in children

Because midshaft fractures, especially in the adolescent population, do not have the same potential for remodeling as distal metaphyseal fractures, the criteria for reduction are more strict than for distal fractures. For diaphyseal forearm fractures, the Dutch national guidelines recommend accepting up to  $15^{\circ}$  for children younger than 10 years and up to  $10^{\circ}$  for children 10 years or older. Bowman et al. accepted shaft angles up to  $20^{\circ}$  in the distal third,  $15^{\circ}$  of angulation in the middle third and  $10^{\circ}$  in the proximal third in girls under 9 and boys under 11. For girls older than 8 years and boys older than 10 years, they accepted  $10^{\circ}$  of angulation at all shaft levels  $^{35}$ . Jones et al. performed reduction for any patient with a midshaft forearm fracture aged  $\leq 8$  years with  $> 10^{\circ}$  of angulation. In children aged 9-17, a reduction was performed for any fracture with  $> 8^{\circ}$  of angulation  $^{36}$ .

#### Early conversion to a below-elbow cast for diaphyseal both-bone forearm fractures

Previously, three RCTs showed that a below-the-elbow cast (BEC) performs as well as an above-the-elbow cast (AEC) in maintaining the reduction of fractures in the distal third of the forearm in children and interferes less with daily activities <sup>31, 32, 37</sup>.

In *Chapter 4,* we concluded that for diaphyseal both-bone forearm fractures, early conversion to BEC after three weeks does not lead to inferior functional outcomes compared to six weeks in an AEC. Thus, early conversion is safe for stable midshaft both-bone forearm fractures, also at long-term follow-up. Likewise, for diaphyseal forearm fractures in children, it is time to change practice and avoid the discomfort and morbidity of unnecessary elbow immobilization for six weeks.

## Predictors for a limitation of pro-supination after pediatric both-bone forearm fractures In *Chapter 5*, we aimed to answer the following questions:

- 1) Which factors are associated with a limitation of pro-supination after pediatric both-bone forearm fractures at long-term follow-up?
- 2) Do accepted re-displacements of pediatric both-bone forearm fractures lead to inferior outcomes at long-term follow-up?

In our prospective cohort study, factors associated with a limitation in pro-supination after a pediatric both-bone forearm fracture at minimum 4-year follow-up were: a complete fracture of the ulna, an older age at trauma, and a diaphyseal fracture location.

In 1962 Gandhi et al. stated that angular deformity of the mid-shaft of the forearm bones, thus diaphyseal fracture location, corrects relatively poorly and results in limitation of prosupination <sup>17</sup>. In addition, Kay et al. stated that midshaft both-bone forearm fractures in children >10 years old result in residual functional deficit more often than is commonly appreciated. Therefore, >10° of malalignment in children >10 years old should not be accepted since it will result in significant loss of forearm rotation <sup>38</sup>.

Franklin and Sinikumpu et al. found that conversion to operative treatment for both-bone forearm shaft fractures occurred more often in children aged > 10 years  $^{39, 40}$ . It is well-known that "The younger the child and the nearer the fracture is to the metaphysis, the greater are the potentialities for spontaneous correction"  $^{8, 17, 41}$ .

In line with these studies, Zionts et al. prospectively found that malalignment in a child after a displaced diaphyseal both-bone forearm fracture causes loss of forearm rotation <sup>42</sup>.

#### Do accepted re-displacements lead to inferior outcomes?

Many studies have been performed to identify predictors for re-displacement. For distal radius fractures, Zamzam et al. stated that predictors for re-displacement were: the presence of an associated fracture of the distal ulna and complete initial displacement of the radius <sup>28</sup>. For diaphyseal forearm fractures, Yang et al. stated that complete fractures were 10 times more likely to re-displace than greenstick fractures <sup>43</sup>. They suggested that greater care should be given in the treatment of complete fractures, especially those with malreduction, to avoid malalignment.

In *Chapter 5*, in distal metaphyseal forearm fractures, re-displacement occurred in 45% of the initially displaced fractures, which underwent closed reduction. In diaphyseal fractures, re-displacement occurred in 35% of displaced fractures which underwent closed reduction without additional stabilization. Re-displacement was accepted in 62% of distal metaphyseal re-displacements and 80% of diaphyseal forearm fractures.

Functionally, patients with an accepted re-displacement (diaphyseal and distal metaphyseal re-displacements) had less pro-supination than patients with a good alignment at 7-months follow-up. Yet, an accepted re-displacement did not lead to inferior pro-supination at 7-year follow-up.

Radiographically, patients with accepted re-displacements in the distal metaphyseal forearm had similar radiographic angulations compared to those with good alignment at consolidation at 7-year follow-up. This illustrates the exceptional potential for remodeling the distal metaphyseal forearm. However, less remodeling was seen of diaphyseal re-displacements at 7-year follow-up.

For diaphyseal forearm fracture, the Dutch national guidelines recommend accepting up to 15° for children younger than 10 years and up to 10° for children 10 years or older.

Based on the lesser potential for remodeling of diaphyseal forearm fractures we observed in our study and the literature <sup>8, 35, 36, 44</sup>, we suggest the following recommendations for the acceptance of angulation in pediatric diaphyseal forearm fractures:

#### For diaphyseal forearm fractures in all children:

- <9 years, accept up to 10° angulation.
- ≥ 9 years, accept up to 8° angulation.

#### Future research:

Ideal future research would identify which children with diaphyseal both-bone forearm fractures are unstable and require elastic intramedullary nailing and which are stable after reduction and can be treated in a cast. This is because the per-operative test we used, prosupinating the forearm after reduction <sup>45, 46</sup>, does not seem reliable, as there is still a high re-displacement rate of fractures deemed stable during the first few weeks after reduction.

#### PART III: Malunited forearm fractures in children

#### When is a corrective osteotomy indicated?

Trousdale et al. stated that there is disagreement on how much of deformity will lead to functional loss in a skeletally immature patient  $^{47}$ . Prommersberger et al. advised that in the case of functional disability, there is an indication for corrective osteotomy over the age of 12 in a malunion located in the distal third and over the age of 5 in gross deformity of the midshaft of the forearm  $^{48}$ . Price et al. suggested performing corrective osteotomy in forearm shaft malunions as soon as possible for angulations greater than 30° and waiting at least six months for malunions with 20–30°  $^{49}$ . Van Geenen et al. recommended that a corrective osteotomy was indicated in forearm malunions when pro-supination was less than 50–60% of the contralateral side  $^{50}$ .

#### Predictors for greater gain in forearm rotation after corrective osteotomy?

In *Chapter 6,* we provided the results from our IPD meta-analysis, in which we concluded that predictors of a superior functional outcome after corrective osteotomy due to pediatric malunited forearm fracture were: a shorter interval between trauma and corrective osteotomy, more severe angular deformity and the use of 3D computer-assisted techniques.

In 1995 Trousdale et al. published an impressive series of 27 corrective osteotomies for malunited pediatric forearm fractures performed at the Mayo Clinic between 1976 and 1991 <sup>47</sup>. They stated that a shorter time between trauma and corrective osteotomy provided a superior functional gain. In their study, the patients who had been managed early (corrective osteotomy <1 year after trauma) regained more than twice the amount of rotation compared to those who had been managed late: a gain of 79° if managed early versus a gain of 30° if managed late. In the patients who were managed late, soft-tissue scarring might have developed in the interosseous membrane, distal, or proximal radioulnar joint. Although the malunion was corrected anatomically, soft-tissue constraints partly compromised the result.

In 2006 van Geenen et al. published a series of 20 corrective osteotomies for malunited forearm fractures sustained during childhood and confirmed this previous finding: if corrective osteotomy was performed <1 year after trauma, a significantly greater gain in forearm rotation was seen than those operated ≥1 year: a gain of 98° vs. 76° 50. Also, they stated that a younger age at osteotomy might be associated with a greater functional outcome. However, the latter was not a significant factor in our IPD meta-analysis.

Another predictor for a superior gain in function after corrective osteotomy was an angular deformity greater than 20°, which was in line with previous research. Two cadaveric studies demonstrated that angular deformities of 10° resulted in minimum limitation of prosupination, whereas 20° of angulation caused an important loss of pro-supination, especially in middle-third deformities <sup>51, 52</sup>.

Lastly, using 3D computer-assisted techniques during corrective osteotomy was a predictor for a superior outcome. A series of publications on 3D corrective osteotomies for malunited upper extremity fractures has emerged from the Osaka group <sup>53-56</sup>. Restricted forearm rotation is the key problem associated with malunions of the forearm bones. Correct coronal, sagittal, and axial alignment of both bones and restoration of normal length are necessary to obtain a good range of forearm rotation. In corrective surgery, the challenge is to reduce two linked rotating long bones while maintaining the congruity of the adjacent joints. The proposed advantages of a 3D osteotomy are that by calculating the degree and direction of 3D deformity, the osteotomy template can navigate the surgical procedure to realize the pre-operative simulation <sup>54</sup>. Another benefit is that although simple angular deformity can be assessed using radiography, rotational malalignment is difficult to detect on 2D radiographs <sup>53</sup>.

#### What gain in forearm rotation can 3D osteotomy provide?

In *Chapter 7*, we aimed to determine what gain in forearm rotation can be achieved after a 3D osteotomy for a malunited pediatric diaphyseal both-bone forearm fracture and to assess which factors are associated with superior outcomes after a 3D osteotomy.

In the literature, nine studies provided individual participant data on thirty-two patients who underwent 3D corrective osteotomy due to a pediatric malunited diaphyseal forearm fracture with rotational impairment. A gain in pro-supination from an average of 72° preoperatively to 149° post-operatively was seen, leading to a gain of 78° in pro-supination <sup>53-61</sup>. In our prospective study, 3D-planned corrective osteotomy resulted in a mean improvement in pro-supination from 67° (44% of contralateral) pre-operatively to 128° (85% of contralateral) at one-year follow-up, deeming our functional outcomes comparable.

As a discussion point, the mean time between trauma and 3D corrective osteotomy in our series of 15 patients was 5.9 years. In our series, 4 out of 15 patients achieved unsatisfactory intra-operative pro-supination after the osseous correction by 3D corrective osteotomy, and an additional soft-tissue release was performed. This confirms Trousdale et al.'s statement that contractures of the soft tissues may have developed in patients with a long interval between trauma and osteotomy. Therefore, we recommend the following clinical approach to treat a post-traumatic forearm rotation: correct the bony deformity first, then solve the soft-tissue problems. In previous studies in the literature, no additional soft-tissue releases were performed <sup>53-56, 58, 61</sup>.

A greater functional gain could have been achieved after 3D corrective osteotomy if there is a lesser delay between trauma and corrective osteotomy or if an additional soft-tissue release is performed in case of a longstanding malunion.

Based on our experience, few patients undergo corrective osteotomy within one year after trauma because the preferred treatment starts with conservative management and awaits the effect of remodeling and physiotherapy. Many patients are referred late. Therefore, an interval until osteotomy of up to 2 years may be considered an early corrective osteotomy.

#### What accuracy of correction can 3D osteotomy provide?

A new, relatively expensive technology such as 3D corrective osteotomy should yield a shorter operation time, a more accurate correction, and superior functional outcomes compared to conventional 2D planned corrective osteotomy.

In a study by Bauer et al., 3D computer-assisted corrective osteotomy for malunions of the radius has a significantly shorter operating time than conventional corrective osteotomy:  $108 \text{ minutes } \text{vs. } 140 \text{ minutes } \text{}^{62}$ .

Byrne et al. performed 3D corrective osteotomies for diaphyseal forearm malunions, aiming to correct angular deformities within 5° of the contralateral side, and succeeded in four out of five cases <sup>59</sup>. Oka et al. achieved a correction to within 5° of contralateral in 15 out of 16 patients after 3D corrective osteotomies for upper extremity malunions, though not all cases were diaphyseal forearm malunions <sup>56</sup>.

In *Chapter 8*, 3D-planned corrective osteotomy for symptomatic malunited pediatric both-bone forearm fractures resulted in a correction of angular deformities within 5° of the contralateral side in 10 out of 15 patients (25 out of 30 forearm bones). Functionally, patients with anatomic corrections had a statistically significant greater gain in prosupination than those with non-anatomic corrections (70° versus 46°).

Unfortunately, there is no published literature with CT-based accuracy assessment for conventional 2D planned corrective osteotomies to compare with <sup>60</sup>. However, we would not advocate the initiation of a trial comparing 3D versus 2D planned corrective osteotomy as we find using only 2D radiographic planning for the correction of a 3D deformity unethical, as inferior results can be expected.

#### The relationship between 3D osseous deformity and rotational impairment

Based on the available literature and our results, we have attempted to summarize our concepts of the relationship between 3D osseous deformity and rotational impairment of the forearm.

A malunion in the proximal forearm often results in greater loss of function than a comparable malunion in the distal region because proximally, the radius and ulna are more vulnerable to impingement due to the narrower interosseous space proximally <sup>63</sup>. Restricted pronation is most often found if there is bony impingement due to extension deformity of the radius (>8°), which narrows the distance between the radius and ulna during pronation <sup>1</sup>. Limited supination is often found if there is tightness of the transverse central band (CB) due to valgus deformity of the ulna (>6°), which leads to an increased distance between the radius and ulna during supination <sup>63</sup>.

Axial malalignment should be suspected in a patient with a distal diaphyseal radius malunion, who presents with severe restriction of forearm supination, despite a mild-to-moderate angulation deformity on plain X-rays, which alone does not sufficiently explain the supination limitation <sup>61</sup>. A radiologic sign described by Naimark et al. may uncover rotational fracture deformity: in the absence of comminution, whenever the diameter of a long bone changes abruptly across a fracture line, a significant rotational deformity must be considered <sup>64</sup>. Kataoka et al. suggested that axial malalignment in pronation may have occurred due to contraction of the pronator quadratus muscle, as all deformities were located in the distal part of the malunited radius.

In our study, non-anatomic correction of the forearm bones after 3D corrective osteotomy for pediatric forearm malunion led to inferior functional outcomes. We expect that angular and rotational malalignment of the radius maily influences pro-supination, as the radius has a natural bowing, while the ulna is relatively straight. This can induce soft tissue problems in the interosseus membrane and an incorrect reconstruction of the radial bow can cause bone impingement issues when the radius swivels around the ulna. On the other hand, a rotational deformity of the ulna is well tolerated since the ulna is a relatively straight bone.

Regarding malrotation, previously, it was thought that any torsional deformity of the radius results in a loss of motion equal to the magnitude of the torsion deformity but in the opposite direction <sup>51</sup>. However, in a cadaveric study by Karsten et al., a torsional deformity of the radial shaft of 30° in pronation resulted in a supination deficit of only 14° and a torsional deformity of the radial shaft of 30° in supination, resulted in a pronation deficit of only 11°, which disclaims that magnitude of deformity equals the magnitude of the loss of motion <sup>65</sup>. Furthermore, another cadaveric study showed that malrotation of the ulna resulted in less forearm rotation restriction than malrotation of the radius <sup>66</sup>.

#### Future research:

Desirable future research is a randomized controlled trial comparing outcomes after 3D-planned corrective osteotomy with or without PSIs. Conventional 2D planning is unethical due to the complexity of multiplanar deformity in both bone forearm malunions, and cost increases are mainly due to the use of PSIs.

We are also very interested in kinematic models which can predict functional deficit in forearm rotation based on osseous malunion and which functional outcome can be expected if 3D corrective osteotomy is performed. Additionally, it would be interesting to predict the added value of a soft-tissue release (interosseous membrane or capsule of the DRUJ).

#### **REFERENCES**

- Sengab A, Krijnen P, Schipper IB. Displaced distal radius fractures in children, cast alone vs additional K-wire fixation: a meta-analysis. Eur J Trauma Emerg Surg. 2019;45(6):1003-1011.
- Nagy L, Jankauskas L, Dumont CE. Correction of forearm malunion guided by the preoperative complaint. Clin Orthop Relat Res. 2008, 466: 1419-28.
- 3. Bernthal NM, Mitchell S, Bales JG, Benhaim P, Silva M. Variation in practice habits in the treatment of pediatric distal radius fractures. J Pediatr Orthop Part B. 2015;24:400-7.
- 4. Jordan RW, Westacott DJ. Displaced paediatric distal radius fractures When should we use percutaneous wires? Injury. 2012;43:908-11.
- Colaris JW, Allema JH, Biter LU, de Vries MR, van dV, Bloem RM, et al. Re-displacement of stable distal bothbone forearm fractures in children: a randomised controlled multicentre trial. Injury. 2013;44:498-503.
- Mazzini JP, Beck N, Brewer J, Baldwin K, Sankar W, Flynn J. Distal metaphyseal radius fractures in children following closed reduction and casting: Can loss of reduction be predicted? Int Orthop. 2012;36:1435-40.
- McLauchlan GJ, Cowan B, Annan IH, Robb JE (2002) Management of completely displaced metaphyseal fractures of the distal radius in children. A prospective, randomised controlled trial. J Bone Joint Surg Br, 84(3):413-417
- 8. Ploegmakers JJW, Verheyen CCPM. Acceptance of angulation in the non-operative treatment of paediatric forearm fractures. J Pediatr Orthop Part B. 2006;15:428-32.
- 9. Wilkins KE. Principles of fracture remodeling in children. Injury. 2005;36:S-A3-S-A11.
- 10. Bae DS. Pediatric distal radius and forearm fractures. J Hand Surg Am. 2008;33(10):1911-1923
- 11. Hove LM, Brudvik C. Displaced paediatric fractures of the distal radius. Arch Orthop Trauma Surg. 2008;128:55-60.
- 12. FMS Richtlijn "Fracturen bij kinderen". 2019.
- 13. Crawford SN, Lee LS, Izuka BH (2012) Closed treatment of overriding distal radial fractures without reduction in children. J Bone Joint Surg Am, 94(3):246-252
- 14. Orland KJ, Boissonneault A, Schwartz AM, Goel R, Bruce RW Jr, Fletcher ND. Resource Utilization for Patients With Distal Radius Fractures in a Pediatric Emergency Department. JAMA Netw Open. 2020;3(2):e1921202
- 15. Phelps EE, Tutton E, Costa ML, Achten J, Moscrop A, Perry DC. Protecting my injured child: a qualitative study of parents' experience of caring for a child with a displaced distal radius fracture. BMC Pediatr. 2022;22(1):270
- 16. Papiez K, Tutton E, Phelps EE, et al. A qualitative study of parents' and their child's experience of a medial epicondyle fracture. Bone Jt Open. 2021;2(6):359-364
- 17. Gandhi RK, Wilson P, Brown JJM. Spontaneous correction of deformity following fractures of the forearm in children. Br J Surg. 1962;50:5-10.
- 18. Jeroense, K.T.V.; America, T.; Witbreuk, M.M.E.H.; Van, D.S. Malunion of distal radius fractures in children: Remodeling speed in 33 children with angular malunions of ≥ 15 degrees. Acta Orthop 2015, 86, 233-237
- Lynch KA, Wesolowski M, Cappello T. Coronal Remodeling Potential of Pediatric Distal Radius Fractures. J Pediatr Orthop. 2020;40(10):556-561

- 20. Zimmermann R, Gschwentner M, Kralinger F, Arora R, Gabl M, Pechlaner S. Long-term results following pediatric distal forearm fractures. Arch Orthop Trauma Surg. 2004;124:179-86.
- Zimmermann R, Gschwentner M, Pechlaner S, Gabl M. Remodeling capacity and functional outcome of palmarly versus dorsally displaced pediatric radius fractures in the distal one-third. Arch Orthop Trauma Surg. 2004;124:42-8.
- Varela CD, Lorfing KC, Schmidt TL. Intravenous sedation for the closed reduction of fractures in children. J Bone Joint Surg Am. 1995;77(3):340-345
- 23. Colaris JW, Allema JH, Biter LU, de Vries MR, van dV, Bloem RM, et al. Re-displacement of stable distal both-bone forearm fractures in children: a randomised controlled multicentre trial. Injury. 2013;44:498-503.
- 24. Miller BS, Taylor B, Widmann RF, Bae DS, Snyder BD, Waters PM. Cast immobilization versus percutaneous pin fixation of displaced distal radius fractures in children: A prospective, randomized study. J Pediatr Orthop. 2005;25:490-4.
- 25. Gibbons CLMH, Woods DA, Pailthorpe C, Carr AJ, Worlock P. The management of isolated distal radius fractures in children. J Pediatr Orthop. 1994;14:207-210.
- Van Egmond PW, Schipper IB, Van Luijt PA. Displaced distal forearm fractures in children with an indication for reduction under general anesthesia should be percutaneously fixated. Eur J Orthop Surg Traumatol. 2012;22:201-7.
- 27. Ozcan M, Memisoglu S, Copuroglu C, Saridogan K. Percutaneous Kirschner wire fixation in distal radius metaphyseal fractures in children: Does it change the overall outcome? Hippokratia. 2010;14:265-70.
- 28. Zamzam MM, Khoshhal KI. Displaced fracture of the distal radius in children: factors responsible for redisplacement after closed reduction. J Bone Joint Surg Br. 2005;87(6):841-843.
- 29. van Delft EAK, Vermeulen J, Schep NWL, van Stralen KJ, van der Bij GJ. Prevention of secondary displacement and reoperation of distal metaphyseal forearm fractures in children. J Clin Orthop Trauma. 2020;11(Suppl 5):S817-S822.
- 30. Eismann EA, Little KJ, Kunkel ST, Cornwall R. Clinical research fails to support more aggressive management of pediatric upper extremity fractures. J Bone Joint Surg Am. 2013;95(15):1345-1350.
- 31. Bohm ER, Bubbar V, Yong Hing K, Dzus A (2006) Above and below-the-elbow plaster casts for distal forearm fractures in children. A randomized controlled trial. J Bone Joint Surg Am, 88(1):1-8
- 32. Webb GR, Galpin RD, Armstrong DG (2006) Comparison of short and long arm plaster casts for displaced fractures in the distal third of the forearm in children. J Bone Joint Surg Am, 88(1):9-17
- 33. Adrian M, Wachtlin D, Kronfeld K, Sommerfeldt D, Wessel LM. A comparison of intervention and conservative treatment for angulated fractures of the distal forearm in children (AFIC): study protocol for a randomized controlled trial. Trials. 2015;16:437.
- 34. Garcia-Rueda MF, Bohorquez-Penaranda AP, Gil-Laverde JFA, Aguilar-Sierra FJ, Mendoza-Pulido C. Casting Without Reduction Versus Closed Reduction With or Without Fixation in the Treatment of Distal Radius Fractures in Children: Protocol for a Randomized Noninferiority Trial. JMIR Res Protoc. 2022;11(4):e34576
- 35. Bowman EN, Mehlman CT LC. Non-operative treatment of both-bone forearm shaft fractures in children: Predictors of early radiographic failure. J Pediatr Orthop. 2011;31(1):23-32
- Jones K, Weiner DS (1999) The management of forearm fractures in children: a plea for conservatism. J Pediatr Orthop, 19(6):811-815

- 37. Colaris JW, Biter LU, Allema JH, et al. (2012) Below-elbow cast for metaphyseal both-bone fractures of the distal forearm in children: a randomised multicentre study. Injury, 43(7):1107-1111
- 38. Kay S, Smith C, Oppenheim WL. Both-Bone Midshaft Forearm Fractures in Children. J Pediatr Orthop. 1986;6(3):306-310.
- 39. Franklin CC, Robinson J, Noonan K, Flynn JM. Evidence-based medicine: Management of pediatric forearm fractures. J Pediatr Orthop. 2012;32:S131-S4.
- 40. Sinikumpu JJ, Lautamo A, Pokka T, Serlo W. The increasing incidence of paediatric diaphyseal both-bone forearm fractures and their internal fixation during the last decade. Injury. 2012;43(3):362-366.
- 41. Larsen E, Vittas D, Torp-Pedersen S. Remodeling of angulated distal forearm fractures in children. Clin Orthop Relat Res. 1988;(237):190-195
- 42. Zionts LE, Zalavras CG, Gerhardt MB. Closed treatment of displaced diaphyseal both-bone forearm fractures in older children and adolescents. J Pediatr Orthop. 2005;25:507-12.
- 43. Yang JJ, Chang JH, Lin KY, Lin LC, Kuo CL. Redisplacement of diaphyseal fractures of the forearm after closed reduction in children: a retrospective analysis of risk factors. J Orthop Trauma. 2012;26(2):110-116
- 44. Kay S, Smith C, Oppenheim WL. Both-bone midshaft forearm fractures in children. J Pediatr Orthop. 1986:6:306-10.
- 45. Myers, G.J.; Gibbons, P.J.; Glithero, P.R. Nancy nailing of diaphyseal forearm fractures. Single bone fixation for fractures of both bones. J Bone Joint Surg Br 2004, 86, 581-584.
- 46. Colaris JW, Allema JH, Biter LU, et al. Conversion to below-elbow cast after 3 weeks is safe for diaphyseal both-bone forearm fractures in children. Acta Orthop. 2013;84(5):489-494
- 47. Trousdale RT, Linscheid RL. Operative treatment of malunited fractures of the forearm. J Bone Joint Surg Am. 1995, 77: 894-902.
- 48. Prommersberger KJ, Van Schoonhoven J, Laubach S, Lanz U. Corrective osteotomy for malunited, palmarly displaced fractures of the distal radius. Eur J Trauma. 2001;27:16-24.
- 49. Price CT, Knapp DR. Osteotomy for malunited forearm shaft fractures in children. J Pediatr Orthop. 2006;26:193-6.
- 50. van Geenen RC, Besselaar PP. Outcome after corrective osteotomy for malunited fractures of the forearm sustained in childhood. J Bone Joint Surg Br. 2007, 89: 236-9.
- 51. Tarr RR, Garfinkel AI, Sarmiento A. The effects of angular and rotational deformities of both bones of the forearm. An in vitro study. J Bone Joint Surg Am. 1984;66(1):65-70.
- 52. Matthews LS, Kaufer H, Garver DF, Sonstegard DA. The effect on supination-pronation of angular malalignment of fractures of both bones of the forearm. J Bone Joint Surg Am. 1982, 64: 14-7.
- 53. Murase T, Oka K, Moritomo H, Goto A, Yoshikawa H, Sugamoto K. Three-dimensional corrective osteotomy of malunited fractures of the upper extremity with use of a computer simulation system. J Bone Joint Surg Am.. 2008, 90: 2375-89
- 54. Miyake J, Murase T, Oka K, Moritomo H, Sugamoto K, Yoshikawa H. Computer-assisted corrective osteotomy for malunited diaphyseal forearm fractures. J Bone Joint Surg Am. 2012;94(20):e150
- 55. Kataoka T, Oka K, Miyake J, Omori S, Tanaka H, Murase T. 3-Dimensional prebent plate fixation in corrective osteotomy of malunited upper extremity fractures using a real-sized plastic bone model prepared by preoperative computer simulation. J Hand Surg Am]. 2013;38:909-19.

- 56. Oka K, Tanaka H, Okada K, Sahara W, Myoui A, Yamada T, Yamamoto M, Kurimoto S, Hirata H, Murase T. Three-dimensional corrective osteotomy for malunited fractures of the upper extremity using patient-matched instruments: a prospective, multicenter, open-label, single-arm trial. J Bone Joint Surg Am. 2019, 101: 710-21.
- 57. Walenkamp MM, de Muinck Keizer RJ, Dobbe JG, et al. Computer-assisted 3D planned corrective osteotomies in eight malunited radius fractures. Strategies Trauma Limb Reconstr. 2015;10(2):109-116.
- Bauer AS, Storelli DAR, Sibbel SE, McCarroll HR, Lattanza LL. Preoperative computer simulation and patientspecific guides are safe and effective to correct forearm deformity in children. J Pediatr Orthop. 2017;37:504-10.
- Byrne AM, Impelmans B, Bertrand V, Van Haver A, Verstreken F. Corrective Osteotomy for Malunited Diaphyseal Forearm Fractures Using Preoperative 3-Dimensional Planning and Patient-Specific Surgical Guides and Implants. J Hand Surg (USA). 2017;42:836.e1-.e12.
- Jeuken, R.M.; Hendrickx, R.P.M.; Schotanus, M.G.M.; Jansen, E.J. Near-anatomical correction using a CT-guided technique of a forearm malunion in a 15-year-old girl: A case report including surgical technique.
   Orthop. Traumatol. Surg. Res. 2017, 103, 783–790.
- 61. Kataoka T, Oka K, Murase T. Rotational Corrective Osteotomy for Malunited Distal Diaphyseal Radius Fractures in Children and Adolescents. J Hand Surg (USA). 2017.
- 62. Bauer DE, Zimmermann S, Aichmair A, et al. Conventional Versus Computer-Assisted Corrective Osteotomy of the Forearm: a Retrospective Analysis of 56 Consecutive Cases. J Hand Surg Am. 2017;42(6):447-455.
- 63. Abe S, Murase T, Oka K, Shigi A, Tanaka H, Yoshikawa H. In Vivo Three-Dimensional Analysis of Malunited Forearm Diaphyseal Fractures with Forearm Rotational Restriction. J Bone Joint Surg Am. 2018;100(17):e113
- 64. Naimark A, Kossoff J, Leach RE. The disparate diameter. A sign of rotational deformity in fractures. J Can Assoc Radiol. 1983;34(1):8-11
- 65. Kasten, P.; Krefft, M.; Hesselbach, J.; Weinberg, A.M. How does torsional deformity of the radial shaft influence the rotation of the forearm? A biomechanical study. J. Orthop. Trauma. 2003, 17, 57–60.
- 66. Tynan MC, Fornalski S, McMahon PJ, Utkan A, Green SA, Lee TQ. The effects of ulnar axial malalignment on supination and pronation. J Bone Joint Surg Am. 2000;82(12):1726-1731

Chapter 10

Summary

#### PART I: Distal metaphyseal forearm fractures in children

In 2006 Ploegmakers and Verheyen published a very relevant manuscript titled "Acceptance of angulation in the non-operative treatment of pediatric forearm fractures." They stated that although angulated pediatric forearm fractures are renowned for their tendency to correct over time, many still consider them unpredictable. Internationally, there is still no consensus on the degree to which a deformity is acceptable.

You are an orthopedic surgeon. A 9-year-old child presents at the emergency department with a distal radius fracture with a severe angulation of 30°. Under procedural sedation, a closed reduction is performed, and a cast is applied. The X-ray reveals an anatomical reduction. One week later, the patient presents at your fracture clinic for cast replacement and radiographic follow-up. Unfortunately, the fracture has re-displaced with an angular deformity of 20°, a so-called re-angulation. What is the optimal treatment strategy?

In *Chapter 2*, we report the findings from our study performed in Adelaide, Australia, which aimed to determine whether re-manipulation of re-angulated fractures in children leads to an improved long-term outcome or if re-angulations can be accepted, deeming that current treatment guidelines may be too strict.

Retrospectively, 66 children with a re-angulated distal forearm fracture were included, of which 24 underwent re-manipulation. In children aged <12 years, long-term outcomes of patients who underwent re-manipulation, did not differ from patients in which a reangulation was accepted, deeming these re-manipulations unnecessary. Children aged ≥12 years with fractures that were not re-manipulated achieved satisfactory outcomes despite re-angulations exceeding the reduction criteria. Therefore, we titled our manuscript: "Think twice before re-manipulating distal forearm fractures in children."

Based on our results in combination with the literature, we suggest the following treatment guidelines on the acceptance of angulation in pediatric distal radius fractures:

#### For distal forearm fractures in boys:

- <9 years, accept up to 30° angulation.
- 9-11 years, accept up to 20° angulation.
- 11-13 years, accept up to 15° angulation.
- 13-15 years, accept up to 10° angulation.
- ≥15 years, accept up to 5-10° angulation.

#### For distal forearm fractures in girls:

- <8 years, accept up to 30° angulation.
- 8-10 years, accept up to 20° angulation.
- 10-12 years, accept up to 15° angulation.
- 12-14 years, accept up to 10° angulation.
- ≥14 years, accept up to 5-10° angulation.

Recently, there has been a trend toward increasingly more operative management, which takes away the opportunity for spontaneous correction of angulation by remodeling.

In *Chapter 3,* our study aimed to evaluate if K-wire fixation is essential for displaced distal metaphyseal forearm fractures to prevent long-term sequelae or if nature is forgiving. We asked: *Do We Need to Stabilize All Reduced Metaphyseal Forearm Fractures in Children with K-wires?* 

We reported the extended follow-up of an RCT in which children with a displaced metaphyseal both-bone forearm fracture were randomized to closed reduction with or without K-wire fixation. This RCT recommended performing K-wire fixation, as children treated without K-wires had more re-displacements and more limitation in forearm rotation at short-term follow-up. Recently, there has been a trend toward increasingly more operative management. Therefore, we evaluated the long-term follow-up to check if this should be justified or if the well-known spontaneous correction of angulation, seen in pediatric fractures, might change treatment. 105 patients were included, of which 51 underwent K-wire fixation. At least five years after injury, there were no differences in radiographic or functional outcomes between children who did or did not receive K-wire fixation. However, malunion after re-displacement in a child who did not receive K-wires was a risk factor for developing a clinically relevant limitation in forearm rotation.

We concluded that children with displaced metaphyseal both-bone forearm fractures can be treated by closed reduction with or without K-wire fixation, as long-term outcomes did not differ.

#### We recommend that:

- In children with a displaced metaphyseal both-bone forearm exceeding the
  tolerable degree of angulation, a closed reduction can be performed without Kwire fixation in the emergency department. In this case, the clinician should
  inform parents and patients about the risk of fracture re-displacement and
  limited forearm rotation if left untreated. Weekly radiographic monitoring is
  recommended to detect re-displacement.
- If closed reduction is performed in the operating room, for instance, due to complete initial displacement, additional K-wire fixation should be performed. In this case, the risks of complications due to K-wire fixation should be discussed.

#### PART II: Diaphyseal forearm fractures in children

For distal forearm fractures in children, it has been shown that treatment in a below-elbow cast (BEC) instead of an above-elbow cast (AEC) is safe and more comfortable.

In *Chapter 4,* we investigated if early conversion to BEC after three weeks is safe for displaced diaphyseal both-bone forearm fractures which underwent closed reduction, even at long-term follow-up. We performed the extended follow-up of an RCT, in which 127 children were randomized to six weeks of AEC or early conversion to BEC at three weeks. At minimum 5-year follow-up, there were no significant differences in outcomes between both treatment groups. Therefore, it is time to change practice for diaphyseal forearm fractures and avoid the discomfort of unnecessarily immobilizing the elbow in an AEC for an extra three weeks.

#### Our recommendations:

• Early conversion to a below-elbow cast is the favored treatment for pediatric midshaft forearm fractures.

In *Chapter 5,* we analyzed the long-term follow-up outcomes of a cohort of 316 children with diaphyseal or distal metaphyseal both-bone forearm fractures. We asked:

- 1) Which factors are associated with a limitation of pro-supination after pediatric both-bone forearm fractures at long-term follow-up?
- 2) Do accepted re-displacements of pediatric both-bone forearm fractures lead to inferior outcomes at long-term follow-up?

316 participants with 149 diaphyseal and 167 distal metaphyseal fractures were included, with a mean follow-up of 7.2 years. Re-displacements occurred in 48% of conservatively treated displaced distal fractures and 35% of displaced diaphyseal fractures.

Predictors for a persisting impairment in forearm rotation after a both-bone forearm fracture in a child were a complete fracture of the ulna, an older age at trauma, and a diaphyseal fracture location. Excellent spontaneous remodeling of angular deformity by growth was seen in distal metaphyseal forearm fractures in children with remaining growth potential. Our study reaffirmed the old adage by Hughston from 1962: "In midshaft forearm fractures, growth will not correct angular deformity as it does in distal fractures" (26).

Based on our results in combination with the literature, we recommend the following criteria on the acceptance of angulation in pediatric diaphyseal forearm fractures:

#### For diaphyseal forearm fractures in all children:

- <9 years, accept up to 10° angulation.</li>
- ≥ 9 years, accept up to 8° angulation.

#### Our treatment recommendations:

- For diaphyseal complete fractures of both forearm bones, especially in older children, we recommend performing closed reduction and additional stabilization in the operating room, even if they appear stable after reduction.
- All both-bone forearm fractures, which are treated without additional stabilization, should be monitored after 1 and 2 weeks to detect re-displacement which occur frequently.

#### PART III: Malunited forearm fractures in children

For patients with a malunited forearm fracture with symptomatic restriction in forearm rotation, a corrective osteotomy can be considered to restore normal bone alignment and thereby restore function. However, few articles have been published on the outcomes after corrective osteotomy. Therefore, we asked: Who are the winners after a corrective osteotomy for a pediatric malunited forearm fracture?

In *Chapter 6,* we presented our meta-analysis of individual participant data (IPD) on predictors of a superior functional outcome after corrective osteotomy for malunited radius or both-bone forearm fractures in children. Individual participant data from 11 cohort studies were included, concerning 71 participants, of which 55 underwent conventional corrective osteotomy, and 16 underwent 3D corrective osteotomy.

#### Predictors of a superior functional outcome after corrective osteotomy:

- An interval between trauma and corrective osteotomy of less than one year;
- An angular deformity greater than 20°
- The use of 3D computer-assisted techniques.

A corrective osteotomy is often challenging due to angular deformities of both the radius and the ulna involving three dimensions. Three-dimensional (3D) planning of the osteotomy and 3D printing of patient-specific instruments (PSIs) can simplify the surgical procedure. However, few studies examined the outcomes after 3D corrective osteotomy for pediatric forearm malunion. We asked: What gain in forearm rotation can be achieved after 3D corrective osteotomy, and which factors are associated with a superior outcome?

In *Chapter 7*, we described the results of our prospective study on the functional outcomes after 3D corrective osteotomies for pediatric malunited both-bone forearm fractures causing impaired pro-supination. Fifteen patients with a mean age at trauma of 10 years and time until osteotomy of 6 years were included. Our primary outcome measure was the gain in forearm rotation (pro-supination). Patients improved from 67° pro-supination pre-operatively to 118° at six months and 128° at 12 months follow-up. Supporting most findings of our IPD meta-analysis, this study revealed that predictors of greater functional gain after 3D corrective osteotomy are severe pre-operative impairment in prosupination, shorter intervals until osteotomy and greater angulation of the radius.

#### In resume, 3D corrective osteotomy provided:

- A gain in pro-supination from 44% of the contralateral side pre-operatively to 77% at six months and 85% at 12 months follow-up.
- A greater pro-supination if there is a shorter interval between trauma and osteotomy and severe pre-operative impairment in pro-supination.

An anatomically accurate correction of a pediatric malunited forearm fracture is highly desirable to achieve the best functional outcome. A 3D corrective osteotomy can aid the surgeon in achieving a more accurate correction. Few studies have reported the effectiveness of 3D corrective osteotomy for pediatric malunited forearm fractures, with regard to the accuracy of the correction and gain in forearm rotation.

Therefore, in *Chapter 8*, we aimed to assess what accuracy of correction can be achieved after 3D corrective osteotomy and whether or not anatomic correction is associated with a greater functional gain. Our primary outcome measure was the residual maximum deformity angle (MDA) and malrotation after 3D corrective osteotomy. Post-operative MDA >5° or residual malrotation >15° was defined as non-anatomic corrections.

#### Our results:

- 3D corrective osteotomy provided an anatomic correction in 25 out of 30 operated forearm bones (10 out of 15 patients).
- Anatomic corrections resulted in greater final pro-supination than non-anatomic corrections: 136° versus 112° and a greater gain in pro-supination: 70° vs. 46°.
- Residual malrotation of the radius was associated with less gain in forearm rotation after 3D corrective osteotomy.

#### Our recommendations:

- We recommend to consider performing a 3D corrective osteotomy for patients with a diaphyseal forearm malunion with an obvious 3D bony deformity, a limitation of pro-supination ≥50°, preferably within two years after trauma.
- Pre-operative counseling is essential: The rehabilitation must not be underestimated

#### PRACTICE-CHANGING ADVICE:

#### Angular deformity of pediatric forearm fractures

The true angular deformity may be underestimated: a dorsal angulation of 20° with a radial angulation of 15° leads to a true angulation of 25°.

Most distal metaphyseal forearm fractures exceeding the tolerable degree of angulation can be treated by a closed reduction in the emergency department without K-wires.

If closed reduction is performed in the operating room, for instance, due to complete initial displacement, additional K-wire fixation should be performed.

Excellent remodeling can be expected in distal metaphyseal forearm fractures in children with remaining growth. In contrast, in midshaft forearm fractures, growth will not correct angular deformity as it does in distal fractures.

Early conversion to a below-elbow cast after three weeks is recommended for pediatric minimally-displaced diaphyseal forearm fractures.

We recommend performing closed reduction and intramedullary pinning in the operating room for diaphyseal forearm fractures with complete fractures of both forearm bones in children older than 10.

Tips & Tricks for 3D corrective osteotomy:

Indication for 3D corrective osteotomy:	For diaphyseal forearm malunion with obvious 3D bony deformity, a limitation of pro-supination ≥50°, consider performing 3D corrective osteotomy. Preferably within two years after trauma.
Counseling:	Post-operative rehabilitation must not be underestimated.
Recommended order of osteotomy & fixation:	<ol> <li>Volar Henry approach to the radius.</li> <li>Standard ulnar approach (between ECU and FCU).</li> <li>Osteotomy of the ulna.</li> <li>Osteotomy of the radius.</li> <li>Fixation of the radius.</li> <li>Fixation of the ulna.</li> </ol>
If there is unsatisfactory pro-supination after 3D corrective osteotomy:	<ol> <li>Look for impingement of bone spikes created by the osteotomy &amp; look for potential impingement of the plates.</li> <li>Further release the interosseous membrane.</li> <li>Release the dorsal DRUJ capsule for impairment in pronation.</li> <li>Release the volar DRUJ capsule for impairment in supination.</li> <li>Post-op casting in maximum pro- or supination for two weeks.</li> <li>Dynamic bracing from 2-6 weeks and refer to a physiotherapist.</li> <li>Night bracing in maximum pro- or supination for three months.</li> </ol>
What can be expected after 3D corrective osteotomy?	<ul> <li>Gain in pro-supination from 44% to 85% of contralateral.</li> <li>Greater functional can be achieved if there is: a shorter time until osteotomy, severe angulation, and severe pre-op limitation.</li> <li>Minor complications occur in 20% (neuropraxia, plate removal).</li> <li>Anatomic corrections are achieved in 83% of forearm bones.</li> <li>Anatomic corrections result in a greater functional gain than non-anatomic corrections: 70° versus 46°.</li> </ul>

Chapter 11

Nederlandse Samenvatting

#### Deel I: Polsbreuken bij kinderen

In 2006 publiceerden Ploegmakers en Verheyen een zeer relevant manuscript getiteld "Het accepteren van angulaties in de niet-operatieve behandeling van polsbreuken bij kinderen". Zij stelden dat hoewel verplaatste polsbreuken bij kinderen vaak erg vergevingsgezind zijn vanwege de spontane neiging tot correctie door remodelering, zij door velen nog steeds als onvoorspelbaar worden beschouwd. Er is internationaal nog geen consensus over welke mate van angulatie (knikstand) geaccepteerd mag worden bij polsbreuken van kinderen in verschillende leeftijdsgroepen, zonder dat dit leidt tot consequenties op de lange termijn.

Stelt u zich voor: U bent orthopedisch chirurg. Op de spoedeisende hulp komt een 9-jarig kind bij u, die zijn/haar pols heeft gebroken met een behoorlijke angulatie van circa 30°. U geeft het kind verdoving, de breuk wordt gezet en vervolgens ingegipst. Er wordt ter controle een röntgenfoto gemaakt, waarop de breuk weer mooi recht staat. Eén week later komt hij/zij terug bij u op de gipskamer voor een gipswissel en wordt er weer een röntgenfoto gemaakt. Helaas, de breuk toont opnieuw een scheefstand met zo'n 20° angulatie. Dit noemen we een re-dislocatie. Wat kunt u nu het beste doen?

In *Hoofdstuk 2* bespreken wij een studie, die wij in Adelaide (Australië) hebben uitgevoerd naar de klinische lange-termijn uitkomsten bij kinderen na een polsbreuk. Specifiek hebben wij gekeken naar kinderen die theoretisch de slechtste uitgangssituatie hadden, namelijk de kinderen waarbij er een zogenaamde "re-dislocatie" is opgetreden. Dit zal ik toelichten met een voorbeeld:

Het doel van deze studie was om te achterhalen of het opnieuw zetten van de breuk leidt tot betere langetermijnuitkomsten dan het accepteren van deze scheefstand in afwachting van remodelering door de groei. Retrospectief hebben wij 66 kinderen met een redislocatie van een polsbreuk geïncludeerd, waarvan bij 24 kinderen de breuk opnieuw gezet was (re-manipulatie) en 42 kinderen waarbij dit niet gebeurd was. Vier jaar later verschilden de radiologische en functionele uitkomsten van patiënten die een re-manipulatie hadden gehad niet significant van patiënten bij wie een re-dislocatie was geaccepteerd. Hierdoor concludeerden wij dat deze re-manipulaties onnodig waren.

Op basis van deze studie en de beschikbare literatuur doen wij de volgende aanbevelingen voor het accepteren van scheefstand bij polsbreuken van kinderen:

#### Voor polsbreuken bij jongens:

- < 9 jaar, accepteer tot 30° angulatie.
- 9-11 jaar, accepteer tot 20° angulatie.
- 11-13 jaar, accepteer tot 15° angulatie.
- 13-15 jaar, accepteer tot 10° angulatie.
- ≥15 jaar, accepteer tot 5-10° angulatie.

#### Voor polsbreuken bij meisjes:

- < 8 jaar, accepteer tot 30° angulatie.</li>
- 8-10 jaar, accepteer tot 20° angulatie.
- 10-12 jaar, accepteer tot 15° angulatie.
- 12-14 jaar, accepteer tot 10° angulatie.
- ≥14 jaar, accepteer tot 5-10° angulatie.

In *Hoofdstuk 3* beschrijven wij de langetermijn follow-up van een onderzoek naar de uitkomsten van kinderen met distale metafysaire antebrachium fracturen met dislocatie. De antebrachium fractuur is een botbreuk van zowel de radius (spaakbeen) als de ulna (ellepijp) in de onderarm en wordt in het Latijn de *fractura antebrachii* genoemd. Een distale metafysaire breuk is een breuk dichtbij de groeischrijf van de pols. In dit onderzoek werden kinderen gerandomiseerd naar repositie met of zonder stabilisatie met twee K-draden (ijzeren pennetjes). Kinderen die zonder K-draden werden behandeld hadden meer re-dislocaties en meer beperking in pro-supinatie (rotatie van de onderarm) bij follow-up op de korte termijn, waardoor er werd aanbevolen K-draadfixatie toe te passen. De laatste jaren is er een trend naar steeds meer operatieve behandeling zonder dat er sterk bewijs voor is ten aanzien van de lange termijn uitkomsten. Wij evalueerden de langetermijn follow-up om na te gaan of dit te rechtvaardigen is. Wij hebben 105 patiënten geïncludeerd, waarvan 51 een K-draadfixatie ondergingen. Bij de lange-termijn follow-up waren er geen verschillen in radiologische of functionele resultaten tussen kinderen die wel of geen K-draadfixatie kregen.

Op basis van deze studie zouden we volgende aanbevelingen willen doen:

- Bij kinderen met een distale antebrachium fractuur kan er gekozen worden om de breuk recht te zetten zonder aanvullende fixatie met K-draden. In dat geval dient de behandelend arts met het kind en de ouders te bespreken wat de risico's zijn van een re-dislocatie en adviseren wij om de eerste 2 weken wekelijks röntgenfoto's te maken om geen re-dislocaties te missen.
- Indien op de operatiekamer een repositie wordt uitgevoerd, bijvoorbeeld als gevolg van een volledige initiële verplaatsing, adviseren wij om direct Kdraadfixatie toe te passen. In dit geval moeten de risico's van complicaties als gevolg van K-draadfixatie worden besproken.

#### Deel II: Breuken in het midden van de onderarm

In *Hoofdstuk 4* hebben wij een studie gedaan naar de uitkomsten van breuken in het midden van de onderarm, de zogenaamde diafysaire antebrachium fracturen. Wij hebben onderzocht of deze breuken na repositie gedurende zes weken in een bovenarmgips behandeld moeten worden, of dat er na drie weken gewisseld kan worden naar een onderarmgips. Eerder lieten de korte termijn uitkomsten van een onderzoek geen nadelige gevolgen zien van deze gipswissel na drie weken. De wissel naar het onderarmgips werd als een stuk comfortabeler ervaren door de kinderen. Met onze huidige studie hebben we gekeken naar de langetermijnuitkomsten van dit onderzoek en waren er opnieuw geen nadelige gevolgen van het wisselen van een bovenarmgips naar een onderarmgips na drie weken.

#### We adviseren dat:

• Conversie naar een onderarmgips na drie weken is de aanbevolen nabehandeling voor diafysaire antebrachium fracturen.

In *Hoofdstuk 5* hebben wij de langetermijnuitkomsten van een cohort van 316 kinderen met een distale metafysaire of diafysaire antebrachium fractuur bestudeerd. Hierbij hadden wij als vraagstellingen:

- 1. Welke factoren zijn geassocieerd met een beperking in pro-supinatie na een antebrachium fractuur bij lange-termijn follow-up?
- 2. Zorgen geaccepteerde re-dislocaties van een antebrachium fractuur voor slechtere uitkomsten op de lange termijn?

316 kinderen met 149 diafysaire en 167 distale antebrachium fracturen werden geïncludeerd met een gemiddelde follow-up van 7.2 jaar. Re-dislocaties kwamen voor bij 48% van de conservatief behandelde gedisloceerde distale fracturen en bij 35% van de gedisloceerde diafysaire fracturen.

Voorspellers voor een blijvende functiebeperking na een antebrachium fractuur waren: een complete breuk van de ellepijp, een oudere leeftijd en een diafysaire fractuur locatie.

Scheefstand van distale metafysaire antebrachium fracturen bij kinderen bleek erg vergevingsgezind; door de groei van het kind herstelden deze breuken in een goede stand. Dit was niet helemaal het geval voor diafysaire antebrachium fracturen, hierbij werd minder remodelering gezien. Hiermee werd een oud adagium bevestigd: "Bij breuken midden in de onderarm bij kinderen zal groei de scheefstand niet herstellen zoals in polsbreuken" – Huahston et al, 1962.

Wij doen de volgende aanbevelingen omtrent het accepteren van een scheefstand van een onderarmbreuk bij kinderen:

#### Voor diafysaire onderarm breuken bij kinderen:

- < 9 jaar, accepteer tot 10° angulatie.</li>
- ≥ 9 jaar, accepteer tot 8° angulatie.

#### Onze aanbevelingen aan de hand van deze studie zijn:

- Bij kinderen kunnen de meeste antebrachium fracturen gelokaliseerd dichtbij de
  pols (al of niet na het zetten) behandeld worden in gips, aangezien we op lange
  termijn zeer goede functionele uitkomsten zien.
- Als er sprake is van een antebrachium fractuur gelokaliseerd midden in de onderarm, waarbij de botten volledig doorgebroken zijn, adviseren wij om bij kinderen ouder dan 10 jaar op de operatiekamer de breuk recht te zetten en te stabiliseren met flexibele pennetjes.
- Alle onderarmbreuken, die behandeld worden zonder aanvullende stabilisatie, dienen na 1 en 2 weken een r\u00f6ntgenfoto te krijgen om geen re-dislocaties te missen.

#### Deel III: Verkeerd vastgegroeide botbreuken van de onderarm

Helaas ontstaat er soms een "malunion", dat wil zeggen: de botten op de plaats van de breuk zijn in een verkeerde stand aan elkaar vastgegroeid. Dit kan gepaard gaan met pijn en functiebeperking. Een dergelijke malunion kan worden gecorrigeerd door middel van een correctie osteotomie. Tijdens deze operatie worden de verkeerd vastgegroeide botten van de onderarm doorgezaagd en vervolgens in de juiste stand vastgezet met platen en schroeven.

In *Hoofdstuk 6* presenteren wij onze meta-analyse van individuele patiënten data naar voorspellers voor een goed functioneel resultaat na een correctie osteotomie wegens een post-traumatische onderarm malunion ontstaan tijdens kinderleeftijd. Hiervoor hebben wij de data van 71 patiënten uit 11 verschillende studies samengevoegd. Van deze patiënten ondergingen er 55 een conventionele correctie osteotomie en bij 16 patiënten werd er gebruik gemaakt van 3D computer-geassisteerde technieken, de zogenaamde 3D correctie osteotomie.

Doorslaggevende factoren voor goede resultaten na een correctie osteotomie voor een malunion van een onderarm breuk op kinderleeftijd waren:

- Een korter tijdsinterval tussen de breuk en de correctie osteotomie.
- Een angulatie van de radius van 20° of meer.
- Het gebruik van de 3D computer geassisteerde techniek, de zogenaamde 3D correctie osteotomie.

In *Hoofdstuk 7* presenteren wij onze prospectieve studie naar de uitkomsten na 3D correctie osteotomieën wegens een malunion na een antebrachium fractuur. Vóór de ontwikkeling van deze 3D techniek, werd de correctie altijd verricht op het "timmermansoog". De resultaten hiervan waren regelmatig teleurstellend, waardoor veel orthopedisch chirurgen terughoudend waren met het uitvoeren van deze operatie. Om de ingreep minder complex en beter voorspelbaar te maken zijn wij gestart met de 3D correctie osteotomie studie. In deze studie planden we met behulp van computermodellen de correctie osteotomie al vóór de operatie. Hiervoor maken wij een CT-scan van beide onderarmen. Door de gezonde arm nu te vergelijken met de aangedane arm kunnen we al voor de operatie berekenen wat de beste plek is om de botten door te zagen. Met een 3D printer werden er mallen gemaakt, waarmee de orthopedisch chirurg nauwkeurig kon opereren. Vijftien patiënten ondergingen 3D correctie osteotomie met een gemiddelde traumaleeftijd van 10 jaar en een gemiddelde tijd tot osteotomie van 6 jaar.

#### 3D correctie osteotomie zorgde voor:

- Een verbetering van de pro-supinatie van 44% van de contralaterale zijde preoperatief tot 85% van contralateraal bij de 1-jaars follow-up.
- Meer winst in functie indien er sprake was van een korter interval tussen trauma en 3D correctie ostetomie en/of ernstige pre-operatieve functiebeperking.

Conventionele correctie osteotomie met 2D planning voor malunions van zowel de radius als de ulna kan een zeer ingewikkelde procedure zijn, wegens deformiteiten in drie verschillende dimensies. Een 3D correctie osteotomie kan de orthopedisch chirurg mogelijk helpen bij het bereiken van een anatomische correctie. Tot op heden hebben weinig studies de effectiviteit van 3D correctie osteotomieën voor malunions na antebrachium fracturen bij kinderen, met betrekking tot de accuratesse van de correctie en daarmee gepaard gaande winst in pro-supinatie onderzocht.

In *Hoofdstuk 8* hebben wij gekeken naar de mate van nauwkeurigheid van de 3D correctie osteotomie en of een anatomische correctie geassocieerd is met een betere winst in prosupinatie. Onze primaire uitkomstmaat was de maximale deformiteit angulatie (MDA). Hierbij worden de angulaties in verschillende richtingen volgens de stelling van Pythagoras bij elkaar opgeteld. Tevens hebben we gekeken naar de mate van malrotatie. Een postoperatieve MDA >5° of malrotatie >15° werden als een niet-anatomische correctie geduid.

#### Onze resultaten:

- 3D correctie osteotomie zorgde voor een anatomische correctie in 25 van de 30 geopereerde onderarm botten, in 10 van de 15 geopereerde patiënten.
- Anatomische correctie na een 3D correctie osteotomie zorgde voor een betere winst in draaifunctie van de onderarm dan een niet-anatomische correctie (70° vs. 46°).
- Persisterende malrotatie van de radius na 3D correctie osteotomie was geassocieerd met een beperking in pro-supinatie.

#### Onze aanbevelingen:

- Wij adviseren het uitvoeren van een 3D correctie osteotomie te overwegen bij patiënten met een diafysaire malunion na een antebrachium fractuur met: een duidelijke 3D deformiteit, een beperking van de pro-supinatie ≥50°, bij voorkeur binnen 2 jaar na het trauma.
- Pre-operatieve voorlichting is zeer belangrijk: de revalidatie mag niet worden onderschat.

#### AANBEVELINGEN:

#### Fractura antebrachii bij kinderen

De werkelijke angulatie kan worden onderschat: een dorsale angulatie van 20° met een radiale angulatie van 15° leidt tot een werkelijke angulatie van 25°.

De meeste distale metafysaire onderarmfracturen die de acceptabele mate van angulatie overschrijden, kunnen worden behandeld door een gesloten reductie op de spoedeisende hulp zonder K-draadfixatie.

Indien er op de operatiekamer een gesloten repositie wordt verricht, bijvoorbeeld wegens een volledig verplaatste breuk, adviseren wij om K-draadfixatie uit te voeren.

Bij distale metafysaire onderarmfracturen bij kinderen met resterende groei kan een uitstekende mate van remodellering worden verwacht. Bij mid-schacht onderarmfracturen daarentegen zal de groei de malunion niet corrigeren zoals bij distale fracturen.

Voor minimaal verplaatste diaphysaire onderarmfracturen bij kinderen wordt drie weken bovenarmgips, gevolgd door drie weken onderarmgips aanbevolen.

Wij adviseren intramedullaire penfixatie voor diafysaire onderarmfracturen met volledige fracturen van beide onderarmbotten bij kinderen ouder dan 10 jaar.

Tips & Tricks voor een 3D correctie osteotomie:

Indicaties voor een 3D correctie osteotomie:	Overweeg om bij diaphysaire malunions van de onderarm met duidelijke 3D ossale afwijking en een beperking van de pro- supinatie ≥50° een 3D correctie osteotomie uit te voeren. Bij voorkeur binnen twee jaar na het trauma.
Voorlichting:	De post-operatieve revalidatie mag niet worden onderschat.
Aanbevolen volgorde van osteotomie en fixatie:	<ol> <li>Benadering van de radius.</li> <li>Benadering van de ulna.</li> <li>Osteotomie van de ulna.</li> <li>Osteotomie van de radius.</li> <li>Fixatie van de radius.</li> <li>Fixatie van de ulna.</li> </ol>
Indien er onvoldoende winst in pro-supinatie is na 3D correctie osteotomie:	<ol> <li>Beoordeel of de door de osteotomie ontstane botpieken en de platen leiden tot impingement.</li> <li>Maak het ligamentum interosseum los.</li> <li>Maak het dorsale distale radio-ulnaire gewricht (DRUJ) kapsel los indien er pronatie beperking is.</li> <li>Maak volaire DRUJ-kapsel los indien er supinatie beperking is.</li> <li>Leg post-operatief een bovenarmgips aan gedurende 2 weken bovenarmgips in maximale pro- of supinatie.</li> <li>Start dynamische bracing in maximale pro- of supinatie gedurende 2-6 weken.</li> <li>Start nacht bracing in maximale pro- of supinatie.</li> </ol>
Wat kan er verwacht worden na een 3D correctie osteotomie?	<ul> <li>Winst in pro-supinatie van 44% tot 85% van contralateraal.</li> <li>Meer winst indien: een korter interval tot de osteotomie, meer angulatie en ernstige preoperatieve beperking.</li> <li>Milde complicaties treden op in 20% (neuropraxie, klachten van het osteosynthesemateriaal).</li> <li>Anatomische correcties worden bereikt in 83%.</li> <li>Anatomische correcties resulteren in een betere winst in functie dan niet-anatomische correcties: 70° versus 46°.</li> </ul>

Chapter 12

PhD portfolio / Curriculum Vitae

# Chapter 12



## KASPER CORNELIS ROTH

21-12-1990

Biesboschstraat 47-3, 1078 MN Amsterdam

+31 6 24126239

kasperroth@live.nl

## **EDUCATION**

2014	Elective internship Orthopedics, UFMG, Belo Horizonte, Brazil
2014	Elective internship Pedicatrics, Dona Estefania, Lisbon, Portugal
2013	Master research Orthopedics Flinders MC, Adelaide, Australia
2009 - 16	Study of Medicine, Erasmus MC, Rotterdam, the Netherlands

## MEDICAL EXPERIENCE

2021 - now	Orthopedic resident at Reinier Haga Orthopedic Centre, Zoetermeer
2020 - 2021	Orthopedic resident at Erasmus MC, Rotterdam
2019 - 2020	Surgical Resident at Albert Schweitzer Hospital, Dordrecht
2017 - 2018	House officer at Department of Orthopedics, Amphia Hospital, Breda
2016 - 2017	House officer at General Surgery, Albert Schweitzer, Dordrecht

#### **PUBLICATIONS**

# 2022 Accuracy of 3D Corrective Osteotomy for Pediatric Malunited Both-Bone Forearm Fractures

Roth K, van Es E, Kraan G, Eygendaal D, Colaris J, Stockmans F. Children (Basel). 2022 Dec 23;10(1):21.

# 2021 Do We Need to Stabilize All Reduced Metaphyseal Both-Bone Forearm Fractures in Children with K-wires?

Roth KC¹, Diederix LW¹, Edomskis P, Musters L, Allema JH, Kraan GA, Reijman M, Colaris JW.

Clin Orthop Relat Res. 2021 Oct 8;480(2):405-6.

### 2021 Outcomes of 3D corrective osteotomies for pediatric malunited diaphyseal bothbone forearm fractures

Roth KC, van Es EM, Kraan GA, Verhaar JAN, Stockmans F, Colaris JW. J Hand Surg Eur Vol. 2021 Jul 14:17531934211029511.

# Below-elbow cast sufficient for treatment of minimally displaced metaphyseal both-bone fractures of the distal forearm in children: long-term results of a randomized controlled multicenter trial.

Musters L, Diederix LW, Roth KC, Edomskis PP, Kraan GA, Allema JH, Reijman M, Colaris JW.

Acta Orthop. 2021 Aug;92(4):468-471

# Factors determining outcome of corrective osteotomy for malunited pediatric forearm fractures: a systematic review and meta-analysis.

Roth KC, Walenkamp MMJ, Geenen RCIv, Reijman M, Verhaar JAN, Colaris JW Journal of Hand Surgery (European Volume), 2017 Jun; 0(0):1753193417711684

# 2014 Think twice before re-manipulating distal metaphyseal forearm fractures in children.

Roth KC, Denk K, Colaris JW, Jaarsma RL:

Arch Orthop Trauma Surg. 2014 Dec; 134(12):1699-707

#### **ORAL PRESENTATIONS**

- 12-2022 **Traumadays (NVT), Amsterdam:** Is an atomic result after 3D corrective osteotomy for pediatric forearm malunion associated with greater pro-supination?
- 06-2022 **FESSH/IFSSH, London:** Radiographic and functional outcomes of 3D corrective osteotomies for pediatric malunited both-bone forearm fractures
- 09-2020 **FESSH, Basel:** 3D corrective osteotomies for pediatric malunited forearm fractures: Is anatomic correction associated with a greater functional gain?
- 01-2020 **NOV 's Hertogenbosch:** 3-D corrective osteotomies for pediatric forearm malunions: what gain in forearm rotation can be achieved?
- 11-2019 **Traumadays (NVT),** Amsterdam: Accurate correction and good function after 3D corrective osteotomies for pediatric diaphyseal both-bone forearm malunions
- 06-2019 **IFSSH/FESSH, Berlin:** 3D corrective osteotomies for pediatric malunited diaphyseal forearm fractures: do we achieve the desired functional gain and the planned correction?
- 07-2018 **EFORT, Barcelona:** Which factors affect limitation of pro-supination after both-bone forearm fractures in children?
- 07-2018 **EFORT, Barcelona:** Corrective osteotomies for pediatric malunited forearm fractures: preliminary results
- 07-2018 **FESSH, Copenhagen:** Which factors affect limitation of pro-supination after both-bone forearm fractures in children?
- 07-2018 **FESSH, Copenhagen:** Three-dimensional virtual planning of corrective osteotomies for pediatric malunited forearm fractures
- 07-2018 **FESSH, Copenhagen:** Factors determining outcome of corrective osteotomy for malunited pediatric forearm fractures: a systematic review
- 03-2018 **3<sup>rd</sup> Trauma Platform, Davos, Zwitersland:** Which factors affect limitation of prosupination after both-bone forearm fractures in children?
- 01-2018 **NOV's Hertogenbosch:** "Long-term outcomes after both-bone forearm fractures in children."
- 11-2017 **Amphia Science day, Breda:** "Corrective osteotomies for pediatric forearm malunions: who are the winners?"
- 11-2016 International Conference NVvH: "Corrective osteotomies for forearm malunions in children: who are winners?"
- 11-2016 **Traumadays (NVT),** Amsterdam: "Corrective osteotomies for forearm malunions in children: who are winners?"
- 06-2016 **FESSH, Santander:** "Corrective osteotomies for forearm malunions in children: who are winners?"

- 06-2016 **FESSH, Santander:** "Think twice before re-manipulating distal metaphyseal forearm fractures in children"
- 01-2016 **NOV, 's Hertogenbosch:** "Corrective osteotomies for forearm malunions in children: who are winners?"
- 11-2015 **Traumadays (NVT), Amsterdam:** "Think twice before re-manipulating distal metaphyseal forearm fractures in children"
- 01-2015 **Residents symposium NVT, Soest:** "Think twice before re-manipulating distal metaphyseal forearm fractures in children"
- 01-2014 **NOV, Rotterdam: "**Think twice before re-manipulating distal metaphyseal forearm fractures in children"

#### POSTER PRESENTATIONS

- 05-2023 **FESSH, Rimini:** Predictors for a limitation of pro-supination after pediatric both-bone forearm fractures: the 7-year follow-up of 316 patients
- 01-2018 **Brussels Hand Symposium:** Distraction osteogenesis of the distal radius and ulna in young patients to obtain a normal DRUJ anatomy
- 01-2018 **Brussels Hand Symposium:** Corrective osteotomies for pediatric malunited forearm fractures: IPD meta-analysis & preliminary results of a prospective study
- 11-2017 **Amphia Science day, Breda:** "Think twice before re-manipulating distal metaphyseal forearm fractures in children"

#### **PRIZES**

- 11-2017 **Pieter Stijnen Prize**: Best poster presentation at Amphia Science Day
- 01-2015 **Dr. G. J. Heijmans Prize** Best presentation at Residents symposium

#### **COURSES / ORGANIZATIONAL**

- 2022 Good Clinical Practice Refresher
- 2022 FESSH Academy Budapest
- 2022 Travelling fellowship Hand Surgery Zürich
- 2021 Scientific Integrity Course, Erasmus MC
- 2018-'23 Board member of the NOV workgroup Hand & Wrist
- 2018 Good Clinical Practice

Chapter 13

Dankwoord / Acknowledgements

## Dankwoord

De leden van de beoordelingscommissie: prof. dr. M. H. J. Verhofstad, prof. dr. E. H. G. Oei, prof. dr. I. B. Schipper en prof. dr. J. N. Doornberg. Hartelijk dank voor de tijd en moeite die u heeft genomen om mijn proefschrift te lezen en de bereidheid zitting te nemen in de beoordelingscommissie.

Mijn promotor **prof. dr. Eygendaal**, beste Denise, wat ontzettend leuk dat je mijn promotor bent geworden. Ik kan mij nog goed de dag herinneren dat wij elkaar ontmoetten in 2017 tijdens een lunch-sollicitatiegesprek voor een ANIOS plek in het Amphia. Je begon vrijwel direct met de vraag: "Hoe gaan wij jou in opleiding krijgen?" Eenmaal gestart als ANIOS gaf ik aan dat ik interesse had in de handchirurgie, waarna ik direct mijn eigen hand-polselleboog poli kreeg. Voor mij heel inspirerend hoe je mensen enthousiasmeert en concreet met ze aan de slag gaat. Ik ga mijn best doen om deze eigenschap van jou over te nemen.

Mijn promotor **prof. dr. Stockmans**, beste Filip, bedankt voor alle uren die wij samen hebben doorgebracht met het verrichten van de 3D metingen op uw laptop in het operatiecomplex van het AZ Groeninge, te Kortrijk. Alle tijd en moeite die u in dit 3D correctie osteotomie project hebt gestopt is indrukwekkend. Ik heb erg veel gehad aan uw technische blik en kritische discussies.

Mijn copromotor **dr. Colaris**, beste Joost, je bent oprecht de beste copromotor die ik mij had kunnen wensen! Al direct vanaf het begin (2013) bezig met het einddoel (dit proefschrift) in gedachten. Continu bezig met alles eruit halen: via Whatsapp berichtjes als *"Kasper, stuur jij nog abstracts in voor de FESSH? Deadline is bijna!"* Je hebt mij letterlijk meegenomen in de wereld van de handchirurgie. Dit is ook mijn *spark* geweest om mij te willen specialiseren in de trauma- en handchirurgie.

**Eline van Es,** jij bent de afgelopen jaren mijn *go-to person* geweest als ik er zelf niet helemaal uit kwam. Erg mooi om te zien hoe je van junior research coördinator uitgegroeid bent tot 3D planning specialist van de afdeling.

**Maria Osorio**, thank you so much for all the Skype sessions in which you helped me out with all the problems I ran into while performing our 3D analyses.

**Leon Diederix**, wat een hoop tijd en energie heb jij in dit project gestopt. Ik hoop dat ik samen met **Linde Musters** een mooi einde kunnen maken aan het onderzoek waar jij mee gestart bent.

Mijn opleiders dr. Bos, dr. Kraan en dr. van der Linde, beste Koen, Gerald en Just, bedankt voor jullie geduld, als ik telkens opnieuw kom met een verzoek voor extra congres- of cursusdagen, PhD tijd of een fellowship in het buitenland. Ik heb van jullie beiden zeer regelmatig te horen gekregen: "het doel van de opleiding orthopedie is om jou orthopedisch chirurg te maken en niet promovendus, handchirurg of dokter in het buitenland." Ik ben erg dankbaar dat ik jullie als opleiders heb.

Mijn paranimfen, Alex Roth en Bianca Rijken.

Beste **Alex,** in 2017 mocht ik jouw paranimf zijn en ik zou graag exact dezelfde woorden willen terugkaatsen, die je toen over mij zei: "Bro, fantastisch al die reizen die we samen hebben gemaakt de afgelopen jaren! Ik ben er trots op dat je mijn paranimf wilt zijn en heb niemand liever naast m'n zijde staan!"

Beste **Bianca**, ik hoor het je nog zeggen: "Kasper, ben je nou nog niet klaar met je PhD?!" Mega leuk dat ik jou in 2015 op een congres heb leren kennen. We grapten toen dat je mijn paranimf zou worden en je staat er straks op 7 september 2023 daadwerkelijk. Oh, en nogmaals excuses dat ik je loepbril heb gesloopt op mijn huisfeestje.

**Prof. dr. Jaarsma**, beste Ruurd, ontzettend bedankt dat ik mijn master research kon doen bij jou in Adelaide, Australië in 2013. Hieraan heb ik mijn eerste publicatie te danken, samen met jou en **Katharina Denk**. Daarnaast heb ik zeer mooie herinneringen overgehouden aan mijn tijd in Adelaide met als highlight: het behalen van de Australian Football Finals met het Flinders University FC team. Ik kijk er erg naar uit om in 2026 terug te komen voor een trauma fellowship.

Uit mijn Amphia tijd wil ik verder nog bedanken: **Elsa Spaans**, wat waren wij een gezellig ANIOS orthopedie duo. Thanks voor de Mimosa foto tijdens de EFORT in Barcelona toen ik dacht aangenomen te zijn voor de opleiding orthopedie! Dat bleek enkele weken later pas echt waar te zijn. **Annechien Beumer**, jij hebt mij laten zien dat je het toch ver kan schoppen zonder ooit je mailbox te openen. **Bertram The**, jij hebt mij altijd geprikkeld om meer te willen leren, bijvoorbeeld door mij door allerlei ingewikkelde ASSH examen vragen te laten ploeteren voor een wekelijkse AIOS hand quiz ter voorbereiding op hun CCOC examen. **Christaan van Bergen**, jij bent voor mij een voorbeeld van dé orthopeed, die ik later wil worden: oprecht geïnteresseerd, operatief zeer kundig en daarnaast een relaxed persoon, waar je na het kitesurfen in Tarifa gezellig een biertje mee kan drinken. **Geert Buijze**, jou zie ik ook als een rolmodel: als je iets wilt, ga je er maximaal voor. Zo heb jij een mooie plek bemachtigd in Frankrijk als bovenste extremiteit- en trauma specialist.

De FESSH party crew met o.a. **Jaime Ruas**, **Jantine Posthuma**, **Jorien Werkman**, **Veronique van de Lucht**, **Louise de Haas**, **Bas Derksen** en **Phillip D'Ailly** Ik vind het echt heel leuk dat wij in London en Rimini zo'n gezellig FESSH borrel clubje hebben gecreëerd. Dat elk jaar steeds wat groter wordt. De FESSH volgend jaar in Rotterdam wordt mooi!

Mijn goede vrienden, **Thomas Coebergh**, **Niels van Peer** en **Victor van Oorschot**. Inmiddels hebben wij alle vier Rotterdam verlaten. Ik kijk terug op ontzettend veel mooie herinneringen met als hoogtepunt onze reis door Zuid-Amerika en kijk uit naar de volgende.

Mijn huisgenoot **Ralph Pijls**. Mede dankzij jou heb ik mij na mijn overstap naar Amsterdam direct op mijn plek gevoeld. Ook heb jij mij geïntroduceerd aan de term "Lil Friday" samen met **Maxim Bours**, **Bas Wolff, Murk de Roos** en **Salto Sam**.

Mijn wielrenmaatjes van de "Fietsen A'dam" whatsapp groep met o.a. **Koen van Maasakkers, Jorn Heeringa**, **Luuk Schellens**, **Job Baken** en **Robin Botman**. Het zinnetje "Vandaag gaan we echt rustig aan doen" ben ik erg vaak ingetrapt. Met jullie heb ik mooie tripjes gemaakt naar de Col de la Croix-de-Fer, de Doppio Stelvio en El Teide. Op 15 jarige leeftijd met **Koen** de Mont Ventoux beklimmen stond aan het begin.

Mijn kitesurfmaatjes, met o.a. **Axel**, **Barry**, **Wiebe**, **Joost** en **Erik**. Onze kitesurf reizen naar Jericoacoara of Tarifa waren telkens een hele goede afleiding om erna volledig uitgerust terug te komen om weer aan mijn PhD te gaan werken.

Mijn vriendjes-van-vroeger met o.a. Rens Kruisbrink, Joost Löring, Thomas Eggen, Bob Klaassen en mijn *brother from another mother*, Jelmer Vriesema. Ik zie jullie niet zo vaak als ik zou willen, maar toch blijft het elke keer als vanouds.

Mijn oom **Silvio Fernandes Furtado**, *obrigado* voor alle heerlijke etentjes in de beste Portuguese of Braziliaanse restaurantjes.

Mijn oma **Annie**, dank u voor al uw bijna-wekelijkse Whatsappjes (ondanks uw 94 jaar) waarin u mij succes wenste bij het afronden van mijn proefschrift. Telkens zei u: "Ik hoop dat ik je verdediging nog mee kan maken".

Mijn broer, **Ivan Roth**, jij bent een rolmodel voor mij geweest en zette mij steeds aan om overal het maximale uit te halen. Heel leuk dat ik je mij aan het kitesurfen hebt gekregen. Nu doe ik hetzelfde en smeer ik al mijn vrienden een hoop kitesurf lesjes aan.

Mijn broer, **Alex Roth**, respect voor hoe jij jouw orthopedische start-up "Avalanche Medical" aan het uitrollen bent met een nieuw implantaat tegen kraakbeendefecten. Thanks dat ik, ondanks jouw druk leven, altijd met jou kan sparren.

Mijn zusje, **Kristel Roth**, ik kan jou altijd bellen. Daarom doe ik dat ook. Je betekent heel veel voor mij, *my lil sister*.

Mijn vader, **Ruud Roth**, ik kan mij voorstellen dat het niet altijd even makkelijk is geweest, maar ik ben je dankbaar voor jouw support. Ook voor de hulp bij de opmaak van dit proefschrift.

Lieve mam, **Ciska Roth-Baljeu**, je bent er echt echt altijd voor mij en daar ben ik je ontzettend dankbaar voor!

Acknowledgements





Kasper Cornelis Roth was born in Eindhoven, the Netherlands on December 21st, 1990. He lived in Cupertino, California, from 1996 to 2002 and returned to the Netherlands. In 2009 he started to study medicine at Erasmus University Medical Center (MC) in Rotterdam. During medical school, his passion for trauma orthopedics and hand surgery was sparked, but also his enthusiasm for traveling, cycling and kitesurfing. In 2013, he did his master's research project at Flinders MC, Adelaide, Australia. Next, he visited Belo Horizonte, Brazil, for an orthopedics internship. After graduation, he worked at Albert Schweitzer's surgery department and Amphia's orthopedic department.

In 2019, Kasper started the orthopedic residency at Erasmus University MC, Rotterdam, and Reinier Haga Orthopedic Centre, Zoetermeer. Simultaneously, he has been working on this thesis, resulting in seven papers and 26 conference presentations, of which nine were at the Federation of European Societies for Surgery of the Hand (FESSH). After finishing his residency, he plans to specialize in hand surgery and trauma orthopedics. Currently, he is organizing a hand & wrist fellowship in Cape Town for 2025 and aims to return to Adelaide for a trauma fellowship. Furthermore, he would like to continue his research on 3D corrective osteotomies with the EURECA research team (Erasmus Upper extremity Research Education & Care for children and Adults).

#### **ABOUT THIS THESIS**

A malunion occurs when a fracture heals in a non-anatomical position. Fractures in growing children possess a capacity for remodeling and will correct angular deformity in time. Thus, a distal forearm fracture with some degree of displacement or angulation can be safely accepted in the expectance that remodeling will occur. Although orthopedic surgeons worldwide encounter pediatric forearm fractures very frequently, we still do not know the best treatment strategy. This thesis aims to provide a backbone when opting for the best treatment strategy when you find yourself in another classic, ever-returning treatment dilemma regarding a child with a forearm fracture.

Furthermore, malunions in older children have less potential for remodeling, which can lead to disappointing clinical outcomes, especially a restriction in forearm rotation. A corrective osteotomy, a surgical intervention to restore normal bone alignment, may be considered for these patients. However, a corrective osteotomy is often a challenging surgical procedure. Three-dimensional (3D) planning of the osteotomy and 3D printing of patient-specific instruments (PSIs) can potentially simplify the operation. To investigate if this innovative technology will improve clinical results, we determined what functional gain and what accuracy of correction can be achieved after a 3D corrective osteotomy.